REVIEW

Open Access



Use of muscular flaps for the treatment of hip prosthetic joint infection: a systematic review

Giuseppe Rovere, Domenico De Mauro, Marco D'Orio, Camillo Fulchignoni, Maria Rosaria Matrangolo, Carlo Perisano, Antonio Ziranu and Elisabetta Pataia^{*}

Abstract

Background: Deep periprosthetic infection after total hip arthroplasty (THA) is a serious and challenging complication for the orthopedic surgeon. Muscular flaps may represent a valid management option for the treatment of this condition. We present a systematic literature review about the use of muscular flaps for the treatment of hip prosthetic joint infection.

Methods: The review is reported according to the Preferred Reporting Items for Systematic Reviews and Meta-Analyses (PRISMA) guidelines. Seventy-seven articles, out of 279 titles, were considered eligible for the full-text analysis. Finally 15 studies that met inclusion criteria were included in this review.

Results: Overall, 210 patients (49% males, 48.6% females and 2.4% not reported) suffering from THA infection treated with muscular flaps were collected. The mean age was 69.6 years. Mean follow-up, reported in all studies, was 3.3 years.

The results presented by the different authors, highlight the effectiveness of muscular flaps for the treatment of periprosthetic infection, in terms of function, limb salvage, prevention of the recurrences, cost-effectiveness, and quality of life postoperatively.

Conclusions: Muscle flaps provide an excellent management option for patients with persistent infection after total hip arthroplasty.

Keywords: Arthroplasty, Hip replacement, Joint infection, Hip prosthesis, Muscular flaps

Background

Total hip arthroplasty (THA), is one of the most reliable and successful surgical procedures in orthopedic surgery with high clinical outcomes in patients with symptomatic ostheoarthritis [1]. Deep periprosthetic joint infection, although uncommon, is the most serious and challenging complication for the orthopedic surgeon. It occurs in

*Correspondence: elisabetta.pataia@gmail.com

Department of Orthopedics and Traumatology, Fondazione Policlinico Universitario A. Gemelli IRCSS, Università Cattolica Del Sacro Cuore, Largo Agostino Gemelli 8, 06168 Roma, Italy approximately 0.57 to 2.23% of hip replacements [2] causing significant physical and psychological morbidity in affected patients.

The correct surgical approach for the treatment of infected hip arthroplasty remains a matter of controversy in the literature. Conventional treatment with debridement and antibiotics is usually the first step. One or two-stage revision hip arthroplasty is considered the treatment of choice with a high rate of success in controlling infection in non-responding patients (80-100%) [3]. The Girldestone resection arthroplasty technique is the most used option in those patients with deep recurrent



© The Author(s) 2021. **Open Access** This article is licensed under a Creative Commons Attribution 4.0 International License, which permits use, sharing, adaptation, distribution and reproduction in any medium or format, as long as you give appropriate credit to the original author(s) and the source, provide a link to the Creative Commons licence, and indicate if changes were made. The images or other third party material in this article are included in the article's Creative Commons licence, unless indicated otherwise in a credit line to the material. If material is not included in the article's Creative Commons licence and your intended use is not permitted by statutory regulation or exceeds the permitted use, you will need to obtain permission directly from the copyright holder. To view a copy of this licence, visit http://creativecommons.org/licenses/by/4.0/. The Creative Commons Public Domain Dedication waiver (http://creativecommons.org/publicdomain/zero/1.0/) applies to the data made available in this article, unless otherwise stated in a credit line to the data.

well as in the area of the old femoral neck and greater trochanter [8]. These dead spaces are an excellent breeding ground for the perpetuation of the infection [8]. Integumentary defects after hip replacement are diffi-

cult to manage, especially if the infection is deeper than expected and the prosthesis is already involved or if the bone or prosthesis are exposed [9, 10].

The orthopedic and plastic surgeons should work as a joint team for the correct management of prosthetic infection, especially in severe cases whose evolution would otherwise be, in many cases, amputation [11, 12].

Flaps have been widely used in orthopedic surgery for the management of congenital, tumoral and infectious diseases and on the basis of anatomical content they can be divided into: skin flaps, muscle and myo-cutaneous flap and fascia or fascio-cutaneous flap [13].

Vascularized muscle flaps may fill the unhealed dead spaces with healthy and well vascularized tissue. This allows covering of the wound and provides adequate local blood supply with faster and complete absorption of antibiotics. Discordant data on the use of muscle flaps for hip replacement infection are reported in the literature. For this reason, we report a systematic review of the literature on the role of muscular flaps for the treatment of hip prosthetic joint infection, on the real impact of this procedure in THR infections and most of all, on the comparison of the experiences currently available in the literature.

Methods

Study setting and design

The present investigation represents a systematic literature review reported according to the Preferred Reporting Items for Systematic Reviews and Meta-Analyses (PRISMA) guidelines (Fig. 1).

Review questions

The review questions were formulated following the PICO scheme (population (P), intervention (I), comparison (C), and outcome (O) as follows:

• Do patients suffering from periprosthetic hip infection (P) report better clinical outcomes (C), in term of complete healing rate (O), when treated through muscular flaps (I)?

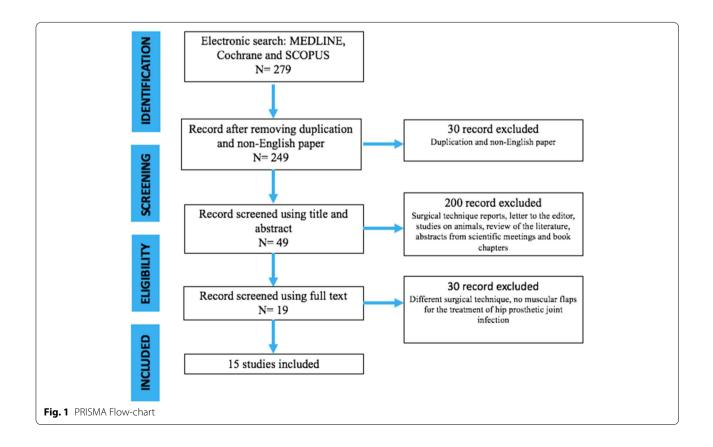

• Are muscular flaps useful (I) for the management of prosthetic infection (O)?

Inclusion and exclusion criteria

In this review we considered the studies published as full-text articles in indexed journals, which investigated the value of muscular flaps for the management of hip prosthetic infection. Only articles written in English with available abstract were included. No publication date limits were set. Surgical technique reports, expert opinions, letter to the editor, studies on animals, unpublished reports, cadaver or in vitro investigations, review of the literature, abstracts from scientific meetings and book chapters were excluded from the present review.

Search strategy and study selection

Scopus, Cochrane Library, MEDLINE via PubMed and Embase were searched using the keywords: "muscular flaps", "Vastus lateralis muscle flap", "rectus femoris muscle flaps", "muscular", "flaps", "hip prosthetic joint infection", "Infected Total Hip Arthroplasty", "infected hips", "two-stage revisions". and their MeSH terms in any possible combination. The reference lists of relevant studies were screened to identify other studies of interest. The search was reiterated until March 15, 2021.

Data extraction and analysis

Two independent reviewers (M.D and D.D.M) collected the data from the included studies. Any discordances were solved by consensus with a third author (G.R.). For each study included in the present analysis, the following data were extracted: Year, Types of Research Studies, demographic features, sex, age, diagnosis, previous hip surgery, pathogens, treatment performed, possible complications and outcomes, and follow-up. Numbers software (Apple Inc., Cupertino, CA) was used to tabulate the obtained data. Categorical variables are presented as frequency and percentages. Continuous variables are presented as means and standard deviation. Only one decimal digit was reported and was rounded up.

Results

After screening 279 articles by title and abstract, 77 were considered eligible for the full-text analysis. Sixty studies were excluded because they did not fulfill inclusion criteria. Finally 15 studies (Table 1) that met inclusion criteria were included in this review (Fig. 1). All these studies had a retrospective descriptive design, 4 were case reports [14–17] and 11 were case series [3–8, 18–25].

Overall, 210 patients (49% males, 48.6% females and 2.4% not reported) suffering from periprosthetic hip infection treated with muscular flaps were collected. Patients had a mean age at diagnosis ranging from 31.0 to 72 years, and the mean follow-up range was 86 days - 9.0 years (Table 2).

Pathogens responsible for the infections were reported in 10 studies (66.6%). The most common organism was *Staphylococcus aureus*, which was detected in 9 studies [3–8, 16, 17, 22–25] followed by Enterococcus (in 6

Table 1 Selected articles

Article	Type of study	Number of patients	Type of flap	Mean follow-up (years)
Arnold, 1983 [19]	Retrospective	7	6 rectus femoris, 3 vastus lateralis	2.5
Jones, 1991 [18]	Case Series	5	3 rectus abdominis, 1 latissimus dorsi free flap, 1 vastus lateralis	2.1
Meland, 1991 [7]	Retrospective	27	23 rectus femoris, 8 vastus lateralis, 1 tensor fasciae latissimus, 2 com- bined latissimus dorsi-serratus anterior free-tissue transfer	6.4
Lewis, 1994 [14]	Case Report	1	1 tensor fasciae latissimus	4
Windle, 1996 [21]	Case Series	3	3 rectus abdominis	5.3
Lee, 1996 [20]	Retrospective	7	7 vastus lateralis	2.5
Ross, 1998 [15]	Case Report	1	1 rectus abdominis	1
lkeda, 2001 [22]	Case Series	1	1 vastus lateralis	2.8
Gusenoff, 2002 [16]	Case Report	4	4 vastus lateralis	n.a.
Huang, 2005 [<mark>23</mark>]	Case Series	4	4 vastus lateralis	1.6
Shieh, 2007 [8]	Case Series	1	1 vastus lateralis	2
D'Ettorre, 2010 [17]	Case Report	2	2 vastus laterali	4
Suda, 2010 [<mark>3</mark>]	Retrospective	119	119 vastus lateralis	2.6
Choa, 2011 [24]	Retrospective	24	20 rectus femoris, 5 vastus lateralis	
Ricciardi, 2017 [26]	Retrospective	4	4 gluteus maximus	n.a.

Table 2 Epidemiological data

Number of patients	210
- Male	103 (49.0%)
- Female	102 (48.6%)
- Not reported	5 (2.4%)
Mean Age (years)	69.6 (SD 10.8)
Mean Follow-up (years)	3.3 (SD 1.5)
Mean number of surgeries before flap	4.7 (SD 2.4)
Number of flaps	220
- Vastus lateralis	155 (70.4%)
- Rectus femoris	49 (22.3%)
- Rectus abdominis	7 (3.2%)
- Gluteus maximus	4 (1.8%)
- Latissimus dorsi	3 (1.4%)
- Tensor fascia latissimus	2 (0.9%)

studies) [3, 7, 16, 22, 23] and *Pseudomonas Aeruginosa* (in 5 studies) [3, 7, 16, 20, 22]. Only two papers specified antibiotic therapy administered [17, 24]. Choa et al. [24] described that Vancomycin 1g bis in die (bid), and Meropenem 500 mg to 1g, three times a day (tid) were intra-operative administered, after deep microbiological sampling. D'Ettorre et al. [17] otherwise reported, in one of their two cases, the use of vancomycin 1g and rifampicin 600 mg every 12h after surgery, followed by teicoplanin therapy, three times per week at dosages of 800+800+1200 mg/dl, combined with rifampicin and minocycline, on discharge. In the second case they administered the same therapy on discharge preceded by intravenous teicoplanin on the day of surgery at a dose of 6 mg/Kg/day plus rifampicin and minocycline.

As shown in Table 1 different types of muscular flap were reported for treatment of hip prosthetic joint infection: vastus lateralis muscle flap was used in 155 patients; rectus abdomen in 7 patients; rectus femoris in 49 patients; tensor fascia lata in 2 patients; latissimus dorsi in 3 patients and gluteus maximus in 4 patients. In all of the reported series, muscular flaps successfully healed the deep infection in the treated patients (Table 3).

Page 4 of 7	'
-------------	---

Most authors report complete wound healing and infection resolution at last follow-up, without specifying the functional outcome in their patients affected by recalcitrant THA infections [7, 14, 16–23]. On the other hand Arnold et al. [19] describe how all their 7 patients were healed and able to bear weight at final follow-up. Also Ross et al. [15] stresses that their single patient, fully healed, at 3 months post operative was ambulating with the aid of a cane and at 1 year was walking unaided.

Lee et al. [20] in 3 out of 7 cases had a recurrent infection after the flap procedure, healed with antibiotics. Windle et al. [21] reported in 1 out of 3 cases an incisional hernia on the donor site; Arnold et al. [14] described 1 case of partial debridement of the transposed muscle and a sterile seroma, developed 2 weeks after hospital discharge, and treated by needle aspiration.

Discussion

This review analyzed the current data regarding the use of muscular flaps for the treatment of hip prosthetic joint infection. Delayed wound healing, wound dehiscence and infection, associated with the loss of soft tissue are potentially catastrophic complications of hip replacements [4]. Fibrosis of the soft tissues and persistence of large, deep cavities make secondary closure usually doomed to failure [24]. Breakdown of soft tissue over a prosthetic joint replacement leaves the prosthesis and surrounding bone susceptible to exposure, infection, and potential loss of both joint and limb. For large wounds, healing may be difficult or impossible, requiring pedicled or free muscle flaps to achieve adequate coverage [7–29].

There is growing evidence supporting possible benefit of muscle flaps coverage for the treatment of persistent infection, compared with (or after failing of) conventional techniques such as one or two stage revision, or debridement and antibiotic therapy [26, 30]. Muscle flaps have the main advantage of having independent intrinsic blood supply and of being malleable conforming to wounds with irregular contours. Mathes and Nahai [31] classified muscular flaps, according to the

Table 3	Results	and	com	olications
---------	---------	-----	-----	------------

Type of flap	Rate of complete healing at last follow-up	Complications
Vastus lateralis	99.3%	20 hematoma (12.9%), 3 erysipela (1.9%), 3 recurrences (1.9%), 2 flap failure need- ing revision (1.3%), 1 flap needed partial debridment (0.6%)
Rectus femoris	97.9%	1 flap failure needing revision (2.0%), 1 sterile seroma drained non surgically (2.0%)
Rectus abdominis	100%	1 incisional hernia (14.3%)
Gluteus maximus	100%	2 recurrent drainages (50%)
Latissimus dorsi	100%	None
Tensor fascia latissimus	100%	None

pattern of vascular supply in five types: type I muscles, have a single dominant vascular pedicle (eg. tensor fascia lata); type II muscles, like the gracilis, have a dominant pedicle and minor/segmental pedicles; type III muscles, have two dominant pedicles, only one of which is necessary to supply the muscle (for example, rectus abdominis and gluteus maximus); type IV muscles, like sartorius or tibialis anterior, have a segmental blood supply with no dominant pedicle and type V muscles, like pectoralis major or latissimus dorsi muscle, have a dominant pedicle and secondary segmental pedicles. The latter can be supplied by secondary pedicles if the dominant pedicle gets sacrificed. The different anatomical characteristics of muscular flaps, make their use versatile [32–35]. They may be used locally (such as gluteus medius, tensor fascia lata, rectus femoris and rectus abdominis) remaining attached to their blood supply, or for distant reconstructions as free tissue transfer (like latissimus dorsi), requiring microvascular anastomosis.

Ricciardi et al. showed that gluteus maximus has the main advantage of non-causing functional impairment because its origin, insertion and innervation are preserved [29]. On the other hand, vastus lateralis flap is easy to harvest, as the size of this muscle and its constant blood supply make it ideal for filling the infected cavity after resection arthroplasty. The muscle has two main anterior proximal nutrient vessels: normally these vessels are not damaged by previous surgery to the hip. Used as an island flap, this muscle has adequate range and sufficient volume to fill the infected cavity completely [3]. The rectus abdominis flap has the main advantage of preserving the lower extremity strength unlike most of the local flaps although the muscle could be hypotrophic or fibrotic expecially in elderly patients [15, 21]. Free latissimus dorsi miocutaneous flap is the best choice in case of a very large dead space, even though it is sometimes only just sufficient to fill these large cavities. Despite the increasing of surgery time and difficulties due to microsurgical procedure, this remains the best option in such extended loss of substance and after previous local flaps failure [18].

For each muscle some limitations have been described. The main limitation of rectus femoris and gluteus medius – tensor fascia lata flaps, is the loss of important stabilizers of the hip and knee joint. The main disadvantages of rectus abdominis flaps are at first the need of a second skin incision at the donor site and also that it requires the disruption of the acetabulum for transpelvic transposition. Moreover the rectus abdominis may be too thin and not trophic enough, in elderly patients, to obliterate the dead spaces following debridement. Vastus lateralis flap may be contraindicated when the muscle is hypovascular or denervated or in case of a purulent wound [20]. For Suda et al. [3] the main limitation of muscular flaps is the lack of a scoring system to measure the functional deficit after this procedure. Gusenoff et al. proposed an algorithm for the management of complex hip wounds after total hip arthroplasty which demonstrated that muscle flap may be used when the infection involves bone and joint or for the management of delayed wound clousure [16]. This algorithm showed 100% salvage of prosthetic components when early orthoplastic surgery consultation was obtained.

Arnold et al. and Ross et al. [15, 19] describe how all their patients treated with muscular flaps were healed and able to bear weight at final follow-up. Moreover Shieh et al. [8] report a case of infected hip prosthesis treated with pedicled vastus lateralis muscle flap and secondary total hip arthroplasty, with complete infection heling after 2 years follow-up; the patient was also able to walke without any assistant device. Patients treated with vastus lateralis muscle flap by Suda et al. [3] had no evidence of infection at follow-up, they could walke with crutches and had a significant reduction of the pain score (VAS). Within the 24 patients reported by Choa et al. [24], there were 2 flap failures and one flap partial necrosis. At final follow-up 6 patients were still on antibiotics, 21 patients (87.5%) were able to walk but only 5 (20.8%), who had retained prostheses, without aid. All the 4 patients who underwent a gluteus maximus advancement flap for chronic periprosthetic infection, described by Ricciardi [26], ambulated with assistive devices and 3 of them received long-term maintenance antibiotic therapy. Overall, in our review we noted highly positive consensus regarding the effectiveness and safety of muscle flap reconstruction in complex hip prosthetic infection, with 97.9 to 100% healing rate at final follow-up.

Finally, our results must be interpretated considering some limitations. First of all, the number of currently available studies to include and the study samples investigated are relatively small (15 and 220 respectively) in order to draw definitive conclusions and indications. Furthermore, it is necessary to underline the retrospective design of the involved studies and the absence of randomized controlled trials. Anyway, these weak points were potentially offset by our methodology of research and analysis. In fact, this systematic review was conducted in accordance with the PRISMA guidelines as to ensure a comprehensive literature research involving the main electronic databases and based on clear and reliable inclusion and exclusion criteria.

Conclusions

Given the increasing number of hip joint replacements globally performed every year, a careful evaluation of the optimal management for the treatment of possible complications, remains of great importance. In accordance with the results reported by the different authors in the present review, muscular flaps provide a stable, well vascularized soft-tissue coverage and an antibiotic delivery system for patients with persistent infection after total hip arthroplasty. Further, larger studies, with a randomized controlled design, may consolidate these findings.

Abbreviations

THA: Total hip arthroplasty; THR: Total hip replacement; VAS: Visual analog scale.

Acknowledgements

Not applicable.

About this supplement

This article has been published as part of BMC Musculoskeletal Disorders Volume 22 Supplement 2 2021: All about the hip. The full contents of the supplement are available at https://bmcmusculoskeletdisord.biomedcentral.com/ articles/supplements/volume-22-supplement-2.

Authors' contributions

GR, DDM and MD designed the study. CF, MRM, CP, AZ, EP collected the data. GR, DDM and MD provided data analysis. The authors contributed equally to the writing of the manuscript and approved the submitted version.

Funding

Publication costs are funded by Orthopedic and Traumatology School of Università Cattolica del Sacro Cuore – Roma. The funders did not play any role in the design of the study, the collection, analysis, and interpretation of data, or in writing of the manuscript.

Availability of data and materials

The datasets used and/or analyzed during the current study are available from the corresponding author on reasonable request.

Declarations

Ethics approval and consent to participate Not applicable.

Consent for publication

Not applicable.

Competing interests

All authors have disclosed potential conflict of interests related to the publication of this manuscript. The authors declare also no competing interests.

Received: 6 December 2021 Accepted: 7 December 2021 Published: 23 December 2021

References

- Ferguson RJ, Palmer AJ, Taylor A, Porter ML, Malchau H, Glyn-Jones S. Hip replacement. Lancet. 2018;392(10158):1662–71. https://doi.org/10.1016/ S0140-6736(18)31777-X.
- Phillips JE, Crane TP, Noy M, Elliott TS, Grimer RJ. The incidence of deep prosthetic infections in a specialist orthopaedic hospital: a 15-year prospective survey. J Bone Joint Surg Br. 2006;88(7):943–8. https://doi.org/10. 1302/0301-620X.88B7.17150.
- Suda AJ, Heppert V. Vastus lateralis muscle flap for infected hips after resection arthroplasty. J Bone Joint Surg Br. 2010;92(12):1654–8. https:// doi.org/10.1302/0301-620X.92B12.25212.

- Petty W, Goldsmith S. Resection arthroplasty following infected total hip arthroplasty. J Bone Joint Surg Am. 1980;62(6):889–96 PMID: 7430176.
- Sharma H, De Leeuw J, Rowley DI. Girdlestone resection arthroplasty following failed surgical procedures. Int Orthop. 2005;29(2):92–5. https://doi. org/10.1007/s00264-004-0633-3.
- Collins DN, Garvin KL, Nelson GL. The use of the vastus lateralis flap in patients with intractable infection after resection arthro- plasty following the use of a hip implant. J Bone Joint Surg Am. 1987;69(4):510–6.
- Meland NB, Arnold PG, Weiss HC. Management of the recalci- trant totalhip arthroplasty wound. Plast Reconstr Surg. 1991;88(4):681–5. https:// doi.org/10.1097/00006534-199110000-00019.
- Shieh SJ, Jou IM. Management of intractable hip infection after resectional arthroplasty using a vastus lateralis muscle flap and secondary total hip arthroplasty. Plast Reconstr Surg. 2007;120(1):202–7. https://doi.org/ 10.1097/01.prs.0000264067.68714.a6 PMID: 17572564.
- Tande AJ, Patel R. Prosthetic joint infection. Clin Microbiol Rev. 2014;27(2):302–45. https://doi.org/10.1128/CMR.00111-13.
- Kaufman MG, et al. Orthopedic prosthetic infections: diagnosis and orthopedic salvage. Semin Plast Surg. 2016;30(2):66–72. https://doi.org/ 10.1055/s-0036-1580730.
- 11. Osmon DR, Berbari EF, Berendt AR, Lew D, Zimmerli W, Steckelberg JM, et al. Diagnosis and management of prosthetic joint infection: clinical practice guidelines by the Infectious Diseases Society of America. Clin Infect Dis. 2013;56(1):e1–e25. https://doi.org/10.1093/cid/cis803 Epub 2012 Dec 6. PMID: 23223583.
- Moran E, Byren I, Atkins BL. The diagnosis and management of prosthetic joint infections. J Antimicrob Chemother. 2010;65(Suppl 3):iii45–54. https://doi.org/10.1093/jac/dkq305 PMID: 20876628.
- Mendenhall SD, Ben-Amotz O, Gandhi RA, Levin LS. A review on the Orthoplastic approach to lower limb reconstruction. Indian J Plast Surg. 2019;52(1):17–25. https://doi.org/10.1055/s-0039-1688095.
- Lewis VL Jr, Stulberg DS, Bailey MH, Mossie RD. A muscle-sparing technique for reconstruction of the defect left after excisional hip arthroplasty. J Arthroplast. 1994;9(2):193–8. https://doi.org/10.1016/0883-5403(94)90068-x.
- Ross DA, Gürlek A, Gheradini G, Miller MJ. Transosseous transposition of a pedicled rectus abdominis flap to cover hip wounds. Eur J Surg Oncol. 1998;24(6):610–1. https://doi.org/10.1016/s0748-7983(98)94076-8.
- Gusenoff JA, Hungerford DS, Orlando JC, Nahabedian MY. Outcome and management of infected wounds after total hip arthroplasty. Ann Plast Surg. 2002;49(6):587–92. https://doi.org/10.1097/00000637-20021 2000-00006.
- D'Ettorre G, Marchetti F, Ceccarelli G, Gizzi F, Tierno F, Falcone M, et al. Surgical debridement with muscle flap transposition and systemic teicoplanin therapy for infected hip arthroplasty. Hip Int. 2010;20(2):255–7. https://doi.org/10.1177/112070001002000218.
- Jones NF, Eadie P, Johnson PC, Mears DC. Treatment of chronic infected hip arthroplasty wounds by radical debridement and obliteration with pedicled and free muscle flaps. Plast Reconstr Surg. 1991;88(1):95–101. https://doi.org/10.1097/00006534-199107000-00016.
- Arnold PG, Witzke DJ. Management of failed total hip arthroplasty with muscle flaps. Ann Plast Surg. 1983;11(6):474–8. https://doi.org/10.1097/ 00000637-198312000-00006.
- Lee SS, Ueng SW, Shih CH. Vastus lateralis flaps for chronic recalcitrant hip infection. Int Orthop. 1996;20(6):373–7. https://doi.org/10.1007/s0026 40050101.
- 21. Windle BH, Stroup RT Jr, Beckenstein MS. The inferiorly based rectus abdominis island flap for the treatment of complex hip wounds. Plast Reconstr Surg. 1996;98(1):99–102. https://doi.org/10.1097/00006534-199607000-00016.
- Ikeda K, Matsuda M, Yamauchi D, Tomita K. Infection of the inguinal region treated by musculocutaneous flaps. J Orthop Surg (Hong Kong). 2001;9(1):51–6. https://doi.org/10.1177/230949900100900110.
- Huang KC, Peng KT, Li YY, Tsai YH, Huang TJ, Hsu RW. Modified vastus lateralis flap in treating a difficult hip infection. J Trauma. 2005;59(3):665–71.
- Choa R, Gundle R, Critchley P, Giele H. Successful management of recalcitrant infection related to total hip replacement using pedicled rectus femoris or vastus lateralis muscle flaps. J Bone Joint Surg Br. 2011;93(6):751–4. https://doi.org/10.1302/0301-620X.93B6.25726.
- 25. Oliva MS, Vitiello R, Cauteruccio M, Pesare E, Rovere G, Meschini C, et al. Cemented versus cementless megaprosthesis in proximal

femur metastatic disease: a systematic review. Orthop Rev (Pavia). 2020;12(Suppl 1):8689. https://doi.org/10.4081/or.2020.8689.

- Ricciardi BF, Henderson PW, McLawhorn AS, Westrich GH, Bostrom MP, Gayle LB. Gluteus maximus advancement flap procedure for reconstruction of posterior soft tissue deficiency in revision total hip arthroplasty. Orthopedics. 2017;40(3):e495–500. https://doi.org/10.3928/01477447-20170308-06.
- Meschini C, Cauteruccio M, Oliva MS, Sircana G, Vitiello R, Rovere G, et al. Hip and knee replacement in patients with ochronosis: clinical experience and literature review. Orthop Rev (Pavia). 2020;12(Suppl 1):8687. https://doi.org/10.4081/or.2020.8687.
- Del Bravo V, Liuzza F, Perisano C, Chalidis B, Marzetti E, Colelli P, et al. Gluteal tumoral calcinosis. Hip Int. 2012;22(6):585–91. https://doi.org/10. 5301/HIP2012.10347.
- Oliva MS, Masci G, Vitiello R, De Santis V, Liuzza F, Grasso A, et al. Hip megaprosthesis in oncological surgery: open questions. J Biol Regul Homeost Agents. 2019;33(2 Suppl. 1):45–9 PMID: 31169002.
- D'Adamio S, Cazzato G, Ziranu A, Sgambato A, Rosa MA, Maccauro G. Soft tissue adhesion patterns over Trevira tube on modular endoprosthesis for malignant bone tumours: an in vitro study. J Biol Regul Homeost Agents. 2017;31(4 suppl 1):37–42 PMID: 29181955.
- Mathes SJ, Nahai F. Classification of the vascular anatomy of muscles: experimental and clinical correlation. Plast Reconstr Surg. 1981;67(2):177–87.
- Rovere G, Stramazzo L, Cioffi A, Galvano N, Pavan D, Restuccia G, et al. What's the resolutive surgery for pseudo-ainhum in Vohwinkel syndrome? A case report and review of the literature. Orthop Rev (Pavia). 2021;12(4):8868. https://doi.org/10.4081/or.2020.8868.
- Rovere G, Stramazzo L, Pavan D, Cioffi A, Orlando E, D'Arienzo A, et al. Isolated osteoblastoma of the cuboid bone: a case report and review of the literature. Foot (Edinb). 2020;45:101691. https://doi.org/10.1016/j.foot. 2020.101691.
- De Mauro D, Rovere G, Smimmo A, Meschini C, Mocini F, Maccauro G, et al. COVID-19 pandemic: management of patients affected by SARS-CoV-2 in Rome COVID Hospital 2 Trauma Centre and safety of our surgical team. Int Orthop. 2020;44:2487–91. https://doi.org/10.1007/ s00264-020-04715-6.
- Stramazzo L, Ratano S, Monachino F, Pavan D, Rovere G, Camarda L. Cement augmentation for trochanteric fracture in elderly: a systematic review. J Clin Orthop Trauma. 2020;20(15):65–70. https://doi.org/10. 1016/j.jcot.2020.10.034.

Publisher's Note

Springer Nature remains neutral with regard to jurisdictional claims in published maps and institutional affiliations.

Ready to submit your research? Choose BMC and benefit from:

- fast, convenient online submission
- thorough peer review by experienced researchers in your field
- rapid publication on acceptance
- support for research data, including large and complex data types
- gold Open Access which fosters wider collaboration and increased citations
- maximum visibility for your research: over 100M website views per year

At BMC, research is always in progress.

Learn more biomedcentral.com/submissions

