# RESEARCH



# Bone reconstruction with modified Masquelet technique in open distal femoral fractures: a case series

Seyed Hadi Kalantar<sup>1</sup>, Hana Saffar<sup>2</sup> and Amir Human Hoveidaei<sup>3\*</sup>

# Abstract

**Background** Large bone defects require complex treatment, multidisciplinary resources, and expert input, with surgical procedures ranging from reconstruction and salvage to amputation. The aim of this study was to provide the results of a case series of open comminuted intra-articular distal femoral fractures with significant bone loss that were managed by early fixation using anatomical plates and a modified Masquelet technique with the addition of surgical propylene mesh.

**Methods** This retrospective study included all patients referred to our institution with OTA/AO C3 distal femur open fractures and meta-diaphyseal large bone loss between April 2019 and February 2021. We treated the fractures with irrigation and debridement, acute primary screw and plate fixation in the second look operation, and Masquelet method using shell-shaped antibiotic beads supplemented by propylene surgical mesh to keep the cements in place. The second step of the procedure was conducted six to eight weeks later with bone grafting and mesh augmentation to contain bone grafts. Surprisingly, hard callus formation was observed in all patients at the time of the second stage of Masquelet procedure.

**Results** All five patients' articular and meta-diaphyseal fractures with bone loss healed without major complications. The average union time was 159 days. The mean knee range of motion was 5–95 degrees. The average Lower Extremity Functional Score (LEFS) was 49 out of 80.

**Conclusions** Combination of early plate fixation and the modified Masquelet technique with polypropylene mesh is an effective method for managing large bone defects in open intra-articular distal femoral fractures with bone loss, resulting in shorter union time possibly associated with the callus formation process. This technique may also be applicable to the management of other similar fractures specially in low-income and developing areas.

Keywords Bone defect, Bone loss, Induced membrane, Open femoral fracture

\*Correspondence:

Amir Human Hoveidaei

hoveidaei.a.h@gmail.com

<sup>1</sup>Joint Reconstruction Research Center, IKHC, Tehran University of Medical Science, Tehran, Iran

<sup>2</sup>Cancer Institute, IKHC, Tehran University of Medical Science, Tehran, Iran <sup>3</sup>Sports Medicine Research Center, Tehran University of Medical Sciences, Tehran. Iran



© The Author(s) 2024. **Open Access** This article is licensed under a Creative Commons Attribution 4.0 International License, which permits use, sharing, adaptation, distribution and reproduction in any medium or format, as long as you give appropriate credit to the original author(s) and the source, provide a link to the Creative Commons licence, and indicate if changes were made. The images or other third party material in this article are included in the article's Creative Commons licence, unless indicated otherwise in a credit line to the material. If material is not included in the article's Creative Commons licence, unless indicated otherwise in a credit line to the material. If material is not included in the article's Creative Commons licence and your intended use is not permitted by statutory regulation or exceeds the permitted use, you will need to obtain permission directly from the copyright holder. To view a copy of this licence, visit http://creativecommons.org/licenses/by/4.0/. The Creative Commons Dedication waiver (http://creativecommons.org/publicdomain/zero/1.0/) applies to the data made available in this article, unless otherwise stated in a credit line to the data.

# Background

Distal femur fractures are the second most frequent fracture type of femur fractures with an annual incidence rate of 8.7 per 100,000 [8, 16]. Among these fractures, the management of intra-articular AO/OTA type 33-C3 femoral fractures of the distal femur are considered to be notably challenging [4]. This management becomes more challenging in cases with open fractures along with a large bone defect [12]. Bone defects of the limbs are defined as a bone loss without any new bone formations or areas where regenerated new bone accounts for less than 10% of the bone defect at the extremities. They are typically caused by trauma, chronic osteomyelitis, or malignant tumor resection [36]. Large bone defects persist as a difficult problem, especially in defects larger than 5 cm where much is still unknown regarding their outcomes, necessitating complex treatment, extensive multidisciplinary resources and expert input [11, 26].

Surgical procedures ranging from reconstruction and salvage to amputation have all been mentioned in the literature to manage large bone defects. These methods, as well as allografts, direct cancellous autologous bone grafting, and vascularized fibular bone graft, have all been used in previous studies [17, 23]. The "induced membrane" method for bone reconstruction is a recent development that has piqued the interest of clinicians and basic scientists after 2000 when it was introduced by Masquelet et al. [22].

There are two stages to the Masquelet method; installation of a cement spacer, massive bone graft, initial debridement, soft-tissue restoration by flaps if necessary, and insertion of polymethylmethacrylate (PMMA) cement spacer are all included in the first stage. At least six to eight weeks after the first stage, the second stage is performed. When the spacer is removed, the membrane is filled with autografts of cancellous tissue [22]. Fragment stabilization during this induced membrane procedure is needed and Masquelet et al. recommended nailing in large bone defects [21]; however, nailing is not considered a proper method for C3 distal femoral fractures with articular comminution. Previous studies has reported instability and poor outcomes of these cases following the intramedullary nailing fixation and have recommended plate and screw fixation instead [10, 14]. On the other hand, biofilm formation is a notable disadvantage of fixations with plate [15]; This can result in delayed healing, leading to permanent functional loss, or in severe cases, necessitate amputation of the affected limb [28]. We modified the Masquelet technique by using polypropylene mesh augmentation instead of intramedullary nailing to stabilize the cement beads during the first stage of Masquelet procedure.

In this paper, we present the clinical and radiological outcomes, as well as some interesting findings, of open distal femoral fractures treated early with anatomical plates and the modified Masquelet technique with polypropylene mesh augmentation.

# Methods

#### Patients characteristics and study design

We retrospectively evaluated five patients who were referred to our department between December 2019 and March 2021 with open distal femoral fractures AO/OTA 33-C3 and significant bone loss.

Four of these patients sustained a type 3 A Gastillo-Anderson open fracture of the distal femur, while one patient exhibited a type 3 C fracture. Two of the patients were smokers. Patients' ages ranged between 28 and 58, with a mean of 43.6 years. Other than being smokers in two patients, none of them had other comorbid conditions. After initial debridement and limb length restoration, all of these patients had a segmental bone loss on the meta-diaphyseal portion of the distal femur ranging from 7 to 12 cm with a mean of 9.4 cm. All patients suffered from severe articular surface comminution of the distal femur. Two patients had ipsilateral tibial fractures, while one patient had an ipsilateral acetabular fracture and a contralateral tibial shaft fracture. The remaining three patients had no associated limb fractures. Details are shown in Table 1.

#### Surgical technique

#### First stage

After placing the patient in a supine position and applying a tourniquet to minimize blood loss (except for the patient with a type 3 C open fracture), we draped the affected limb. Following thorough irrigation, debridement, and removal of devitalized cortical bone and fixing the articular surface fragments with mini headless or larger cancellous screws, then we assessed the segmental defects. In one case involving an open fracture of type 3 C, external fixation was used with femoral-popliteal bypass. In the second surgical session, patients were brought back to the operating room after 48 h for a second look except for the type 3 C case which the second surgery was performed 14 days later with the blessing of the vascular surgery team. In this session, both lower limbs were draped without the use of a tourniquet. The wound was then opened, and as there was no sign of infection and gross contamination, large amounts of dead tissue, or concerns about soft tissue coverage, the limb length, rotation, and alignment were restored using a lateral anatomical Locking compression plate (LCP) with or without an additional medial 4.5 LCP.

To insert the PMMA cement as a spacer, we filled the segmental defect with shell-shaped, antibiotic-impregnated cement beads to not only prevent infection but also induce membrane formation (Fig. 1). We impregnated

Table 1	Patient	Table 1 Patient Characteristics, management and follow-up summary	s, managemei	nt and follo	mmus du-wc	ary								
Patient Number	Age and Sex	Age Gastillo- and Anderson Sex Classification	Fixation Device	Double plating	Defect Size Time to in Antero- Definite Posterior Fracture View (cm) tion (Da	Time to Definite Fracture Fixa- tion (Days)	Timing of Bone Graft from ini- tial cementing (Davs)	Auto- graft Harvest Site	Bone Graft Volume (cc)	Polypro- 1 pylene 8 Mesh Size 9 (cm <sup>2</sup> ) (	Union Time History of Fol- Lower after Second Smoking low Up Extremity Surgery (Months) Function- (Months) al Score	History of Smoking	Fol- low Up (Months)	Lower Extremity Function- al Score
-	36 ð IIIA	Alli	Lateral Anatomical, Medial 4.5 mm LCP	Yes	12	0	20	Iliac Crest 70	70	. 30	m	N N	12	42
7	54 ð IIIA	ША	Lateral Anatomical, Anterior 3.5 mm LCP	Yes	ω	Q	42	lliac Crest	50	20	2.5	Yes	14	45
m	58 ð IIIC	JIIC	Lateral Anatomical, Medial 4.5 mm LCP	Yes	7	14	56	lliac Crest & Fibula	50	15	4	Yes	14	58
4	42 ð IIIA	AIII	Lateral Anatomical plate	N	=	ω	60	Illiac Crest	70	30	4	No	13	57
Ŋ	28 đ IIIA	ЧШ	Lateral Anatomical plate	N	10	4	48	lliac Crest	60	20	ſ	No	16	43
LCP: Lockir	ig compre	LCP: Locking compression plate												

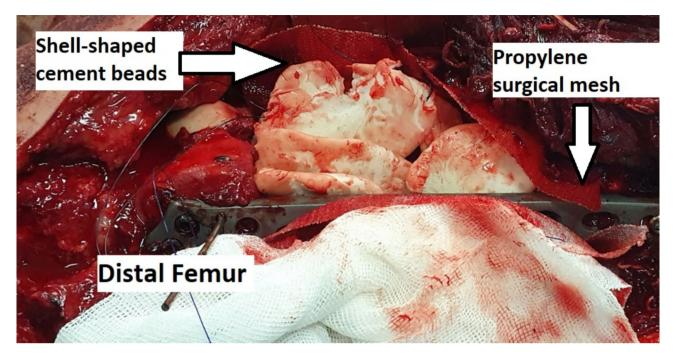

Fig. 1 Filling the segmental defect with shell-shaped, antibiotic-impregnated cement beads

2 g of vancomycin into BonOs<sup>®</sup> R Genta which includes 2.4 g of gentamycin in 40 g of cement powder. We shaped the prepared cements to shell-shaped beads. Then, a standard polypropylene surgical mesh (Fig. 2) [41] was wrapped around the cement beads to contain them and prevent moving and irritating the surrounding muscles during muscle contractions and movements. We used 2/0 round Polydioxanone (PDS) to suture the mesh to the plate and to itself, and we used non-absorbable layered sutures to close the wound (Fig. 3). Patients were encouraged to perform early knee range of motion and were mobilized using non-weight-bearing protocols.

# Second stage

After confirming that the patients' serial C-reactive protein (CRP) levels were declining at least in the sixth week after the initial surgery, we admitted them. Before the bone grafting procedure, X-rays of the affected area were taken of all of our patients. Intriguingly, we observed hard callus formation in all patients (Fig. 4).

During the surgical procedure, after carefully opening the previous incision at the site of bone loss, we encountered a membrane that was considerably tougher than the typically induced membrane described by Masquelet. The polypropylene mesh appeared to be surrounded by callus formation (Fig. 5). We sent a specimen to our pathology laboratory, where the formation of granulation tissue area was reported (Fig. 6), indicating tissue repair as well as foci of fibroblasts, histiocyte aggregation, and foreign body type giant cell reaction.

After carefully removing the antibiotic beads (Fig. 7), we drilled and refreshed both sides of the fracture edges before filling in the gaps with a 3 to 1 ratio of autologous iliac cortico-cancellous bone grafts and synthetic bone grafts. However, in one patient (3 C open fracture), we augmented the central part of the defect and graft site with a non-vascularized fibular autograft to increase both stability and union chance. Cortico-cancellous autografts were harvested using osteotomes and curettes in three cases, and acetabular reamers of sizes 36 to 38 from the lateral iliac bone in two other cases where larger volumes of bone graft were required. After filling the bone defects, the induced membranes were approximated with 0 PDS sutures. As the membranes could not cover all surfaces of the defects, we augmented the coverage the membrane defects with an appropriately sized polypropylene surgical mesh and sutured the mesh to the existing membrane and plate in various areas. The wounds were then closed in layers after placing a drain.

On the first postoperative day, we began knee range of motion exercises and mobilized the patients. Due to articular comminution, patients were instructed to avoid weight-bearing until three months after their initial articular fixation surgery, after which they were encouraged to engage in partial to full weight-bearing.

# Follow-up

During the COVID-19 pandemic, we utilized virtual platforms, primarily the WhatsApp Messenger, to conduct follow-up sessions and instruct physical therapy movements. From the second month after the bone grafting,



Fig. 2 Standard polypropylene surgical mesh

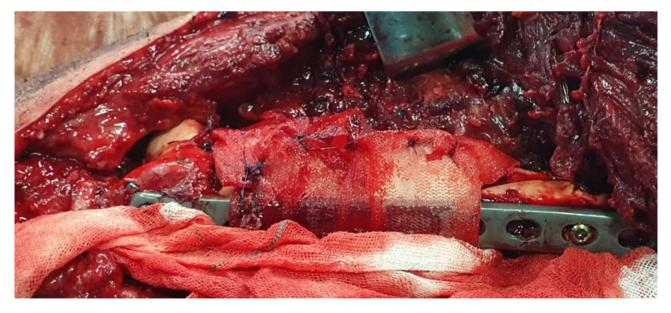

Fig. 3 Suturing the mesh to the plate and to itself and layered closure of the wound

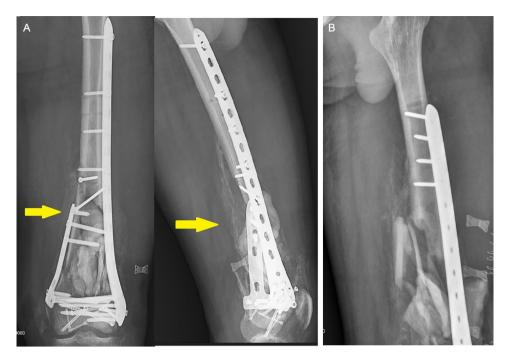

Fig. 4 Hard callus formation in X-ray. (A) Patient One, (B) Patient Two

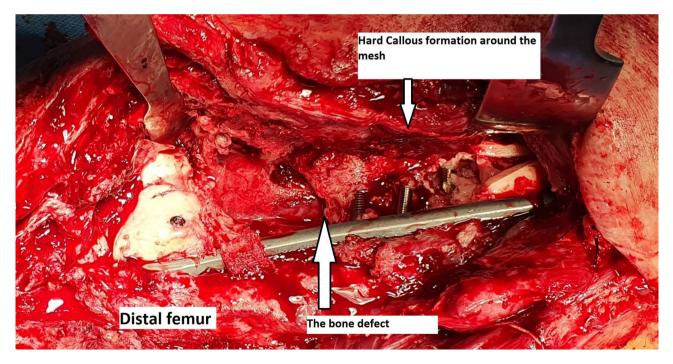

Fig. 5 Propylene mesh surrounded by callus formation

we started the imaging evaluation for union status and we repeated the x-rays until both clinical and radiological union were seen compared to pre-op x-rays (Figs. 8 and 9). Patients were followed for at least one year and at the final follow-up, we used a validated Lower Extremity Functional Score (LEFS) [2, 34] to assess the function of our patients.

### Results

All five patients' articular and meta-diaphyseal fractures with bone loss healed without major complications, such as fracture-related infection or nonunion; however, one patient needed heterotopic ossification excision. During their follow-up, none of our patients required any additional surgical procedures for bone healing. From initial

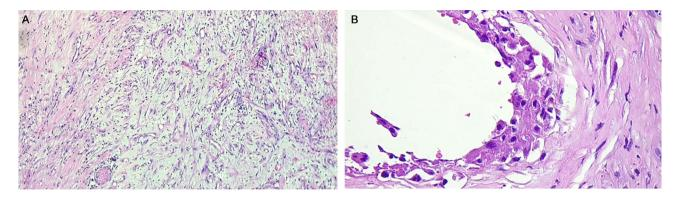

Fig. 6 Granulation tissue formation from previous mesh site sections, Hematoxylin & Eosin, x100 (A) and x400 (B)

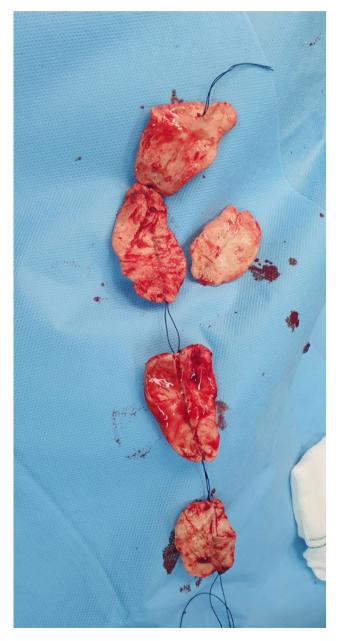

Fig. 7 Removing the antibiotic beads

trauma to complete radiological and clinical union, the average time was 159 days. Fracture-related infection did not occur in any of our patients in one year of follow-up. After one year of follow-up, the patients' mean knee range of motion was 5 to 95 degrees. One patient (type 3 C Gustilo case) had knee ligamentous instability with 10-degree genu recurvatum due to Lateral Cruciate Ligament (LCL) and Posterior Cruciate Ligament (PCL) injuries and needed to walk with a hinged knee brace; the patient's mean Leg length discrepancy (LLD) was 1 cm, as measured clinically. One patient had donor site morbidity on the iliac crest, as well as 3 months of local pain on his iliac wing. No patient experienced any foreign body adverse reactions from the propylene surgical mesh. None of our patients had early post-traumatic osteoarthritis. One patient had developed heterotopic ossification or ectopic bone formation around the knee joint capsule and quadriceps muscle, which limited the joint range of motion by some degrees and it was surgically removed during an outpatient procedure. The average LEFS was 49 out of 80. Findings are summarized in Table 1.

#### Discussion

There is currently no consensus on the best management strategy for open distal femoral fractures because of their complexity [27]. The management becomes more difficult in patients with significant bone loss [12]. Although induced membrane procedures are seen to be a proper method for managing large bone defects, they require a stabilizer which has classically been recommended as an intramedullary nail in large bone defects [21]; however, using intramedullary retrograde nailing is not recommended for intra-articular AO/OTA type 33-C3 femoral fractures of the distal femur in several studies [8, 14]. Some reports show that nailing for type C3 is associated with the worse range of motion outcomes among all distal femoral fracture patterns [1]. Management of type C3 with a new locking intramedullary nail is reported as a reliable fixation method [42]; however, it is not a standard

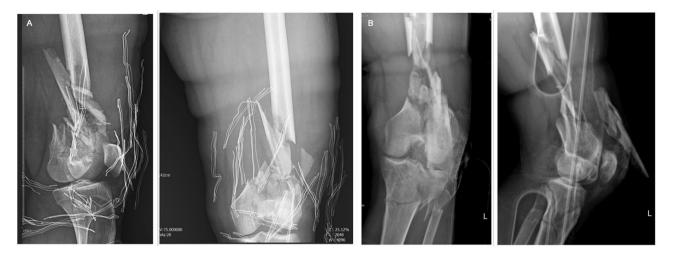

Fig. 8 Pre-op X-rays. (A) Patient One (B) Patient Two

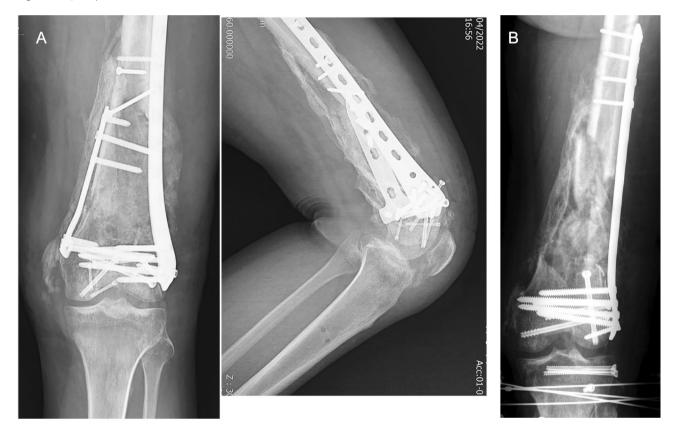

Fig. 9 Follow-up X-ray after 3 months of bone grafting in a case with open C3 distal femur fracture. (A) Patient One (B) Patient Two

of care and the nail is not accessible easily worldwide. An external fixator may also be used for stabilization, but it leads to delayed weight bearing and may lead to knee stiffness and further complications in distal femoral fracture management [5, 20]. However, plating is reported to have favorable outcomes in this regard [13, 14, 37]. Based on the daily living demands, a different range of motion in the knee joint is required [39]; this outcome becomes more important while the patient is involved

with high activity levels like sports [3]. For these reasons, we avoided using intra-medullary nailing fixation for any of our cases.

This study found that early fixation of open distal femoral fractures using an anatomical LCP in combination with a modified Masquelet technique along with using propylene surgical mesh resulted in successful clinical and radiographic outcomes. A recent systematic evaluation of 17 studies revealed a significant probability of complication (49.6%) in Masquelet procedures, with a more than 10% non-union rate in cases with bone defect lengths ranging from 0.6 to 26 cm [30]. However, no complications such as nonunion or infection occurred in any of our cases. When compared to previous studies using the plate for fixation, our findings revealed a considerably earlier union time (159 days) [7, 9, 32]. This notable discovery may be related to the hard callus formation found by accident in this study using the modified Masquelet approach. It could also be a call to modify the Masquelet technique in the repair of additional fracture sites to obtain a quicker union and better clinical and radiological outcomes.

The PMMA spacer is inserted to act as a foreign body to induce membrane formation. However, it is not without flaws. The exothermic reaction that occurs during this method's polymerization damages the bone ends and increases the risk of adjuvant toxicity. In some cases, surgical removal is required, which is difficult to handle because it may cause membrane damage [6, 19]. The arteries and nerves surrounding the bone defect area will not be subjected to heat stress if a substitute material is used that does not cause an exothermic response [35]. Recent studies have attempted to improve the osteogenic properties of the induced membrane by introducing alternative materials [19, 40]. In our case series, we filled the bone defect with shell-shaped antibiotic-impregnated PMMA beads after letting the cement get cold outside the patient's body [30]. Morelli et al. in their systematic review found that the most common main complications of the Masquelet technique are superficial (4.9%) and deep surgical site infections (4.4%). It is well known that antibiotic beads are used in open fracture reconstructions of the lower extremities [29, 31]. Also, previous studies showed that antibiotics in spacers can help make membranes thicker by increasing osteogenic gene expression and decreasing bacterial inoculation [38], and this is the strength of our technique that we could use the antibiotic beads in our cases, and we believe the use of antibiotic beads in our cases along with meticulous debridement of the open fractures may have contributed to the absence of post-operative infections. We also attempted to widen the cross-section of our beads in order to get a better antibiotic release by molding them into shell-shaped beads. This could potentially be one of the reasons for the absence of infection.

The results of PMMA substitute spacer materials such as titanium have been evaluated in some earlier studies, mostly animal studies; however, low union rates with these rough surfaced spacers have been reported [18]. PMMA substitutes that are less expensive and more easily available can be a good choice for this procedure even in low-income and developing countries; Mathieu et al. published an animal study on rats that used a polypropylene spacer from disposable syringes as a material that met these criteria [25]. In that animal study, it was shown that polypropylene leads to similar tissue reactions as PMMA, with comparable bone healing characteristics probably in terms of growth factors, histology, and stem cell content [25]. To the best of our knowledge, there is only one published clinical study that used polypropylene in Masquelet, which reports two cases of metacarpal bone reconstruction following a gunshot wound using polypropylene syringe body instead of PMMA cement [33]. Polypropylene syringes used in a few previous studies had notable drawbacks. They may not provide the desired stability, and cannot be loaded with antibiotics to prevent infections [24, 25].

In this investigation, we used surgical mesh wrapped around the cement beads to act as a stabilizer as well as a barrier against surrounding tissue irritation. Additionally, we allowed the cement to cool outside the patient's body, which prevented tissue irritation. Not only did polypropylene mesh function satisfactorily in membrane induction, but it also has substantial other benefits that make it a potential substitute for PMMA, which is traditionally used in the Masquelet technique.

To the best of our knowledge, this is the first clinical study to evaluate the results of the Masquelet technique using polypropylene mesh and PMMA together. This case series, however, is not without limitations. There is no control group observed, and the sample size is small the results presented here may not be generalizable to a larger population. Further research with larger sample size and a control group may shed a light on various aspects of this bone reconstruction method, particularly on the callus formation noted in our study.

# Conclusions

We concluded that comminuted intra-articular open distal femoral fractures with significant bone loss can be managed by primary debridement of devitalized bones, fixation of fracture by anatomical plates and mini fragment screws along with modified Masquelet technique using antibiotic-impregnated PMMA beads augmented by polypropylene mesh in both stages of Masquelet technique. This method can lead to promising outcomes and low complication rates.

#### List of abbreviations

- CRP C-reactive protein
- LCL Lateral Cruciate Ligament
- LCP Locking compression plate LEFS Lower Extremity Functional Score
- LLD Leg length discrepancy
- PCL Posterior Cruciate Ligament
- PMMA Polymethylmethacrylate

#### Acknowledgements

The authors would like to thank Drs. Jeffrey Earhart, MD at Rush University Medical Center and Janet Conway, MD at the Rubin Institute for Advanced Orthopedics, Baltimore, MD for their intellectual support.

#### Author contributions

All authors contributed in study design, interpretation of data, drafting and revision of the manuscript and approved the submitted version.

## Funding

None.

#### Data Availability

The data used and/or analyzed during the current study are available from the corresponding author on reasonable request.

#### Declarations

#### Ethics approval and consent to participate

The study was reviewed and approved by the ethics committee of Imam Khomeini Hospital Complex, Tehran University of Medical Sciences. Informed consent to participate was obtained from patients. All methods were performed in accordance with the Declaration of Helsinki.

#### **Consent for publication**

NA.

#### **Competing interests**

The authors declare no competing interests.

Received: 18 July 2023 / Accepted: 3 December 2023 Published online: 02 January 2024

#### References

- Agarwal S, Udapudi S, Gupta S. To assess functional outcome for intraarticular and extra-articular distal femur fracture in patients using retrograde nailing or locked compression plating. J Clin Diagn Res 2018;12.
- Binkley JM, Stratford PW, Lott SA, Riddle DL, Network NAORR. The lower extremity functional scale (LEFS): scale development, measurement properties, and clinical application. Phys Ther. 1999;79:371–83.
- Bradley PS, Portas MD. The relationship between preseason range of motion and muscle strain injury in elite soccer players. J Strength Conditioning Res. 2007;21:1155.
- Choi YY, Rhee SJ, Jeong JY. Transient retrograde interfragmentary compression technique in AO/OTA type 33-C distal femur fractures: a surgical technique and short-term radiographic follow up results. Injury. 2018;49:1617–22.
- Consigliere P, Iliopoulos E, Ads T, Trompeter A. Early versus delayed weight bearing after surgical fixation of distal femur fractures: a non-randomized comparative study. Eur J Orthop Surg Traumatol. 2019;29:1789–94.
- de Monès E, Schlaubitz S, Oliveira H, d'Elbée J-M, Bareille R, Bourget C, Couraud L, Fricain J-C. Comparative study of membranes induced by PMMA or silicone in rats, and influence of external radiotherapy. Acta Biomater. 2015;19:119–27.
- Demirtas A, Azboy I, Ozkul E, Mehmet G, Alemdar C. Comparison of retrograde intramedullary nailing and bridge plating in the treatment of extra-articular fractures of the distal femur. Acta Orthop Traumatol Turc. 2014;48:521–6.
- Elsoe R, Ceccotti AA, Larsen P. Population-based epidemiology and incidence of distal femur fractures. Int Orthop. 2018;42:191–6.
- Gill S, Mittal A, Raj M, Singh P, Singh J, Kumar S. Extra articular supracondylar femur fractures managed with locked distal femoral plate or supracondylar nailing: a comparative outcome study. J Clin Diagn Research: JCDR. 2017;11:RC19.
- 10. Gwathmey WF, Jones-Quaidoo SM, Kahler D, Hurwitz S, Cui Q. Distal femoral fractures: current concepts. J Am Acad Orthop Sur. 2010;18:597–607.
- Harris AM, Althausen PL, Kellam J, Bosse MJ, Castillo R, Group LEAPS. Complications following limb-threatening lower extremity trauma. J Orthop Trauma. 2009;23:1–6.

- 12. Hatashita S, Kawakami R, Ejiri S, Sasaki N, Toshiki N, Ito M, Konno S-i, Hakozaki M. Acute Masquelet technique'for reconstructing bone defects of an open
- Neure Masquelet technique in reconstructing bottom for the formation of the fo
- of retrograde nailing and less invasive stabilization system in distal femoral fractures: a retrospective analysis. Indian J Orthop. 2011;45:243–50.
- Imam MA, Torieh A, Matthana A. Double plating of intra-articular multifragmentary C3-type distal femoral fractures through the anterior approach. Eur J Orthop Surg Traumatol. 2018;28:121–30.
- Klein C, Monet M, Barbier V, Vanlaeys A, Masquelet AC, Gouron R, Mentaverri R. The Masquelet technique: current concepts, animal models, and perspectives. J Tissue Eng Regen Med. 2020;14:1349–59.
- Larsen P, Ceccotti AA, Elsoe R. High mortality following distal femur fractures: a cohort study including three hundred and two distal femur fractures. Int Orthop. 2020;44:173–7.
- 17. Levin SL. Vascularized fibula graft for the traumatically induced long-bone defect. J Am Acad Orthop Sur. 2006;14:175–S176.
- Liodakis E, Giannoudis VP, Sehmisch S, Jha A, Giannoudis PV. Bone defect treatment: does the type and properties of the spacer affect the induction of Masquelet membrane? Evidence today. Eur J Trauma Emerg Surg 2022:1–22.
- Ma Y-f, Jiang N, Zhang X, Qin C-h, Wang L, Hu Y-j, Lin Q-r, Yu B. Wang B-w. Calcium sulfate induced versus PMMA-induced membrane in a critical-sized femoral defect in a rat model. Sci Rep. 2018;8:1–12.
- Masquelet AC, Begue T. The concept of induced membrane for reconstruction of long bone defects. Orthop Clin North Am. 2010;41:27–37. table of contents.
- 21. Masquelet AC, Begue T. The concept of induced membrane for reconstruction of long bone defects. Orthop Clin. 2010;41:27–37.
- 22. Masquelet A, Fitoussi F, Begue T, Muller G. Reconstruction of the long bones by the induced membrane and spongy autograft. In: Ann Chir Plast Esthet 2000:346–53.
- Masquelet A, Kanakaris NK, Obert L, Stafford P, Giannoudis PV. Bone repair using the Masquelet technique. JBJS. 2019;101:1024–36.
- 24. Mathieu L, Tossou-Odjo L, de l'Escalopier N, Demoures T, Baus A, Brachet M, Masquelet AC. Induced membrane technique with sequential internal fixation: use of a reinforced spacer for reconstruction of infected bone defects. Int Orthop. 2020;44:1647–53.
- Mathieu L, Murison JC, de Rousiers A, de l'Escalopier N, Lutomski D, Collombet J-M, Durand M. The Masquelet technique: can disposable polypropylene syringes be an alternative to standard PMMA spacers? A rat bone defect model. Clin Orthop Relat Research<sup>®</sup>. 2021;479:2737–51.
- Mauffrey C, Barlow BT, Smith W. Management of segmental bone defects. J Am Acad Orthop Sur. 2015;23:143–53.
- Meluzio M, Oliva M, Minutillo F, Ziranu A, Saccomanno M, Maccauro G. The use of knee mega-prosthesis for the management of distal femoral fractures: a systematic review. Injury. 2020;51:17–522.
- Metsemakers W, Kuehl R, Moriarty T, Richards R, Verhofstad M, Borens O, Kates S, Morgenstern M. Infection after fracture fixation: current surgical and microbiological concepts. Injury. 2018;49:511–22.
- MetsemakersWillem-Jan MM. What is the optimal mechanism for delivery of local antibiotics in contaminated or infected wounds? 2018. Available at: https://icmphilly.com/questions/what-is-the-optimal-mechanism-fordelivery-of-local-antibiotics-in-contaminated-or-infected-wounds/
- Morelli I, Drago L, George DA, Gallazzi E, Scarponi S, Romanò CL. Masquelet technique: myth or reality? A systematic review and meta-analysis. Injury. 2016;47:68–576.
- Morgenstern M, Vallejo A, McNally M, Moriarty T, Ferguson J, Nijs S, Metsemakers W. The effect of local antibiotic prophylaxis when treating open limb fractures: a systematic review and meta-analysis. Bone Joint Res. 2018;7:447–56.
- Morwood MP, Streufert BD, Bauer A, Olinger C, Tobey D, Beebe M, Avilucea F, Buitrago AR, Collinge C, Sanders R. Intramedullary nails yield superior results compared with plate fixation when using the Masquelet technique in the femur and tibia. J Orthop Trauma. 2019;33:547–52.
- Murison J-C, Pfister G, Amar S, Rigal S, Mathieu L. Metacarpal bone reconstruction by a cementless induced membrane technique. Hand Surg Rehabilitation. 2019;38:83–6.
- Negahban H, Hessam M, Tabatabaei S, Salehi R, Sohani SM, Mehravar M. Reliability and validity of the Persian lower extremity functional scale (LEFS) in a heterogeneous sample of outpatients with lower limb musculoskeletal disorders. Disabil Rehabil. 2014;36:10–5.

- 35. Pauchot J, Sergent A-P, Leclerc G, Pluvy I, Obert L. Use of a formwork in the induced membrane technique: relevance and technical note. Hand Surg Rehabilitation. 2016;35:165–7.
- Robinson C, McLauchlan G, Christie J, McQueen M, Court-Brown C. Tibial fractures with bone loss treated by primary reamed intramedullary nailing. J Bone Joint Surg Br Vol. 1995;77:906–13.
- Sanders R, Swiontkowski M, Rosen H, Helfet D. Double-plating of comminuted, unstable fractures of the distal part of the femur. JBJS. 1991;73:341–6.
- Shah SR, Smith BT, Tatara AM, Molina ER, Lee EJ, Piepergerdes TC, Uhrig BA, Guldberg RE, Bennett GN, Wenke JC. Effects of local antibiotic delivery from porous space maintainers on Infection clearance and induction of an osteogenic membrane in an infected bone defect. Tissue Eng Part A. 2017;23:91–100.
- Svensson M, Lind V, Löfgren Harringe M. Measurement of knee joint range of motion with a digital goniometer: a reliability study. Physiotherapy Res Int. 2019;24:e1765.

- 40. Toth Z, Roi M, Evans E, Watson JT, Nicolaou D, McBride-Gagyi S. Masquelet technique: effects of spacer material and micro-topography on factor expression and bone regeneration. Ann Biomed Eng. 2019;47:174–89.
- 41. USHER FC. Hernia repair with Marlex mesh: an analysis of 541 cases. Arch Surg. 1962;84:325–8.
- 42. Zhao Z, Li Y, Ullah K, Sapkota B, Bi H, Wang Y. The antegrade angle-stable locking intramedullary nail for type-C distal femoral fractures: a thirty four case experience. Int Orthop. 2018;42:659–65.

# **Publisher's Note**

Springer Nature remains neutral with regard to jurisdictional claims in published maps and institutional affiliations.