

Application of transverse acetabular ligament in total hip arthroplasty: a systematic review

Dongfang Ning^{1*}, Feng Xu¹, Zhongxing Zhang¹, Xiaolong Yang¹ and Jun Wei¹

Abstract

Introduction In total hip arthroplasty (THA), the correct position of the acetabular component directly determines the outcome of the surgery, or the success of the surgery. Therefore, how to accurately locate the position of the acetabular component has become a very critical step in THA. As an important anatomical structure of the hip joint, the transverse acetabular ligament (TAL) is helpful for acetabular component orientation in THA. The aim of this systematic review was to investigate application of TAL in THA.

Materials and methods A systematic literature search of PUBMED, EMBASE, and Cochrane Library was performed (January and February 2023) using keywords "total hip arthroplasty," "total hip replacement," "total hip replacement," "total hip prosthesis," and "transverse acetabular ligament" in all possible combinations. Reference lists of included articles were reviewed. Study design, surgical approach, patient demographics, TAL identification rate, appearance of the TAL, anteversion and inclination angle and rate of dislocations were recorded.

Results In total, 19 studies met the screening criteria. Study designs were prospective cohorts (42%), retrospective cohorts (32%), Case series (21%), and randomized controlled trial (5%). Twelve of the 19 (63.2%) studies investigated the application of TAL as an anatomical landmark for locating acetabular component position in THA. Analysis revealed that TAL is a reliable anatomical landmark for acetabular component orientation within the safe zone in THA.

Conclusions TAL can reliably be used to align the acetabular component in the safe zone for anteversion and inclination in THA. However, TAL has individual variation influenced by some risk factors. More randomized controlled studies with larger numbers of patients are needed to investigate the precision and accuracy of TAL as an intraoperative landmark in THA.

Level of evidence IV.

Keywords Transverse acetabular ligament (TAL), Total hip arthroplasty (THA), Safe zone, Acetabular component orientation

*Correspondence: Dongfang Ning gkningdongfang@163.com ¹Department of Bone and Joint Surgery, Liuzhou Municipal Liutie Central Hospital, Liuzhou, Guangxi 545007, China



© The Author(s) 2023. **Open Access** This article is licensed under a Creative Commons Attribution 4.0 International License, which permits use, sharing, adaptation, distribution and reproduction in any medium or format, as long as you give appropriate credit to the original author(s) and the source, provide a link to the Creative Commons licence, and indicate if changes were made. The images or other third party material in this article are included in the article's Creative Commons licence, unless indicated otherwise in a credit line to the material. If material is not included in the article's Creative Commons licence, unless indicated otherwise in a credit line to the material. If material is not included in the article's Creative Commons licence and your intended use is not permitted by statutory regulation or exceeds the permitted use, you will need to obtain permission directly from the copyright holder. To view a copy of this licence, visit http://creativecommons.org/licenses/by/4.0/. The Creative Commons Dublic Domain Dedication waiver (http://creativecommons.org/publicdomain/zero/1.0/) applies to the data made available in this article, unless otherwise stated in a credit line to the data.

Introduction

In THA, accurate orientation of the acetabular component can reduce dislocation and impingement, achieve stability, maximize range of motion, improve survival [1-5]. So accurate orientation of acetabular component plays a very important role in determining the outcome of THA surgery. Lewinnek et al. defined the "safe zone" for acetabular component placement as 5°-25° anteversion angle and 30°-50° inclination angle. When acetabular components were placed within the safe zone, the dislocation rate decreased significantly [6]. Although this safe zone is a reliable reference, there is no clear definition in the anatomy and biomechanics of the hip joint. The orientation of the pelvis is not absolutely fixed and may change due to intraoperative factors, such as the positioning of the operating table, dislocation of the hip joint, patient's position, and incision traction exposure, etc. [7]. Whether done by freehand or with mechanical guides, ignoring these factors and simply referring to the safe zone can lead to misjudgment of acetabular component orientation. With the development of the Times, 3D printing technology, computer navigation equipment and orthopedic robot have been applied in THA, which further improves the surgical accuracy and tends to be minimally invasive. However, the high technical level and high price are not conducive to the development of primary hospitals and increase the burden of hospitalization costs of patients [8]. Some authors have recommended that the TAL can be used as anatomic reference landmark for acetabular component orientation [9-12]. By this method, they could reduce the dislocation rate and obtain good orientation of the acetabular component [13, 14]. However, some scholars were skeptical about using TAL as a reference landmark for optimal acetabular component orientation [15–17]. They thought that TAL's reliability as a landmark for acetabular component orientation needed more research to confirm. This systematic review aims to investigate the existing literature on applications of TAL in THA.

Materials and methods

Search criteria

The electronic database PubMed/MEDLINE, EMBASE, and Cochrane were comprehensively searched for publications from January 1980 to February 2023 utilizing keywords pertinent to total hip arthroplasty (THA) and transverse acetabular ligament (TAL). Only abstracts that evaluated the value of TAL as a guide for acetabular component orientation in THA were included in this analysis.

Inclusion and exclusion criteria

The inclusion criteria were: (1) Full text available, (2) studies written in English, (3) studies describing human subjects of any age and gender, (4) studies investigating

the value of TAL as a guide for acetabular component orientation in THA.

The exclusion criteria were:(1) case report studies, expert opinions or letter to the editor, (2) non-English language articles, (3) animal studies, (4) non-patient study (e.g. biometric computational simulation(s)), (5) nonindexed and unpublished data, (6) studies of TAL not as a guide for acetabular component orientation in THA, (7) cadaveric studies, (8) review articles or meta-analysis, (9) non-full-text articles. The process of literature search and selection of articles for this review are provided in Fig. 1.

Data collection

Initial review of the data was performed by two independent reviewers, the following information was collected for each study: author, year published, journal, study design, number of patients, number of hips, gender, mean age, operative approach, patient position, appearance of the TAL, anteversion and inclination angle of the acetabular component, mean final follow-up time, rate of dislocations. All authors performed relevant paper selection that met inclusion and exclusion criteria. Discrepancies between the authors were resolved by discussion.

Quality assessment

The level of evidence for included studies was assessed by us the Oxford Center for Evidence-based Medicine Levels of Evidence [18]. The methodological quality of included studies and the different types of detected bias were determined by independent reviewers using modified Coleman methodology score [19].

The paper has been reported which is consistent with PRISMA (Preferred Reporting Items for Systematic Reviews and Meta-Analysis) and AMSTAR (Assessing the methodological quality of systematic reviews) Guidelines.

Results

Search process and results

Using the search criteria listed, 101 studies were identified (Fig. 1). Among these, 38 duplicate studies were identified and removed from them. Following the removal of duplicate studies, there are still 63 studies applying the predetermined inclusion and exclusion criteria. Following application of these criteria, 33 articles were performed a full text screening process, with 14 articles excluded from final analysis. Finally, 19 Studies were included in qualitative synthesis for further analysis [9, 12, 13, 17, 20–34]. The details regarding these studies, are provided in Table 1.

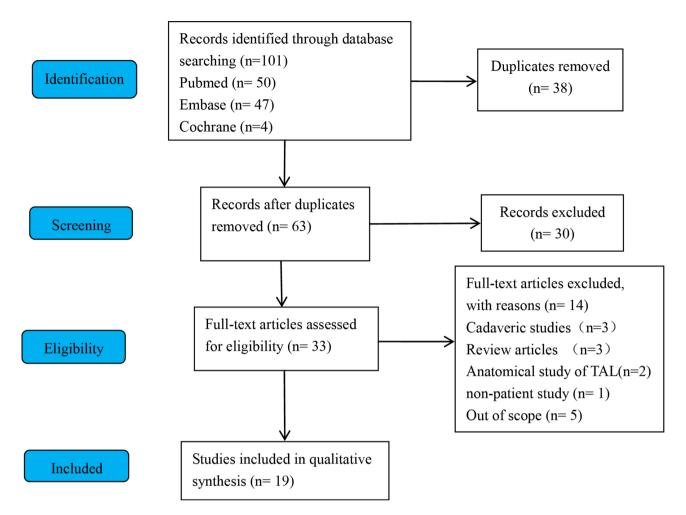

Fig. 1 Systematic review flow diagram

Study design

There were 3 level II studies [17, 24, 33], 6 level III studies (retrospective cohorts) [22, 23, 26, 27, 29]–30], 1 level I RCT [20], and 9 level IV studies [9, 12–[13, 21, 25, 28, 31]–32, 34]. Of the level II papers are prospective study, one compared the anatomical anteversion of TAL and the TAL-guided acetabular component orientation in relation to disease and gender using 3D reconstruction of computed tomography(CT) images [24], one was a single comparison of the TAL vs. free-hand technique for acetabular component orientation [17], and the final study compared the TAL to mechanical angle guide device placing acetabular component [33]. The only level I RCT that compared freehand introduction of acetabular component with TAL-guided introduction for anteversion of acetabular component [20].

The mean modified Coleman methodology score for included studies was 53.4, which ranged from 33 [26, 27] to 73[28]. This result indicates that the overall methodological quality is low to medium level.

Patient demographics

Among the 19 included studies, there were a total of 3,247 patients and 3,550 hips included. Sixteen studies (N=3,155) reported patients' gender distribution, of whom 45.0% were females, the average age across the studies was 64.8.

Surgical approach

Fifteen of the 19 studies reported the surgical approach utilized during the procedure [9, 12, 13, 17, 20–22, 25, 28–34]. The posterior approach was the most utilized (86.6%), 2 studies [9, 34] are the DAA (13.3%) and the remaining 1 study is anterolateral approach(6.7%) respectively. There is only one study of the supine surgical position [34]. All patients in the rest studies were positioned in the lateral decubitus position with the pelvis stabilized with a lumbar and pubic support in the operating room. Their findings and conclusions all affirm the effective-ness of TAL in improving the acetabular component position. No clinical studies were found to compare and analyze the effect of TAL on improving the position of

Author(year)	Journal	Study design	Pa- tients/ hips N	Gender(M/F)	Mean age (Y)	Approach	position	TAL visible	Anteversion angle	Inclination angle	FU (M)	Dis- loca- tions (%)	Level of evi- dence
Meermans G et al. (2014) [20]	Bone Joint J	RCT	80/80	34/46	69.6	posterior	lateral decubitus	100%	17(5–25)	45(30–63)	24	0	_
Salal MH (2017) [21]	J Coll Physicians Surg Pak	Case series	31/31	22/9	64±5.28	posterolateral	lateral decubitus	100%	14.7(5.7–24.4)	ЧЧ	-	0	≥
Hideaki Miyoshi et al. (2012) [22]	The Journal of Arthroplasty	Retrospec- tive study	46/47	8/38	67.7	posterolateral	lateral decubitus	81.6%	21.2±4.1(10.5-28.8)	38±7 (22.1-54.1)	17	0	=
Yoon BH et al. (2016) [23]	Journal of Orthopaedic Science	Retrospec- tive study	81/90	33/48	33.3±9.8	NA	ЧZ	AN	11.8±4.5(0-22.2)	NA	ΥZ	NA	=
Abe H et al. (2012) [24]	Acta Orthopaedica	Prospec- tive study	160/ 160	76/84	NA	NA	NA	100%	23(22–25)	66(64–67)	AN	ΝA	=
Fujita K et al. (2014) [25]	Bone Joint J	Prospec- tive study	121/ 134	26/95	60.2	posterolateral	lateral decubitus	83.6%	22.7 ± 8.5(7.7-54.7)	ЧЧ	AN	NA	≥
Ll L et al. (2021) [26]	zhongguo Zuzhi Gongcheng Yanjiu	Retrospec- tive study	192/ 384	84/108	54.52	NA	Ч	NA	12.9±3.3	NA	AN	ЧN	≡
A.R. Griffin et al. (2014) [27]	The Journal of Arthroplasty	Retrospec- tive study	160/ 218	79/81	58.7	NA	Z	NA	20.5° ± 7.0°	ЧЧ	AN	NA	=
Archbold HA et al. (2006) [13]	Journal of Bone and Joint Surgery	Case series	1000/ 1000	463/537	68.3	posterolateral	lateral decubitus	%2.66	ЧА	NA	8-41	0.6	≥
Kumar V et al. (2014) [28]	Bone Joint J	Case series	512/ 512	282/230	67	posterior	lateral decubitus	100%	18.2 (1.0-36.7)	45.02(18.6–73)	33.6 (6-79.2)	0.78	≥
Ho KW et al. (2012) [<mark>29</mark>]	Arch Orthop Trauma Surg	Retrospec- tive study	404/ 421	234/170	70±9.8	posterior	lateral decubitus	100%	NA	45 ± 5.5	18-96	0.5	=
Ling T et al. (2021) [30]	BMC Mus- culoskeletal Disorders	Retrospec- tive study	132/ 144	70/62	56.7	posterior	lateral decubitus	100%	21.7±5.6 (6−37)	38.4±6.9(20- 56)	12.8 (3–36)	4.16	≡
ldrissi ME et al. (2016) [12]	Acta Ortop Bras	Prospec- tive study	21/21	NA	AN	Minopenposterior	lateral decubitus	100%	16.9±5	39.85 ± 6	AN	0	≥
Epstein NJ et al. (2011) [17]	Clin Orthop Relat Res	Prospec- tive study	63/64	59/4	65	posterolateral	lateral decubitus	47%	23.6±9.9 (10–39)	41 ± 6.6 (28−54)	> 3	0	=
Archbold HAP et al. (2009) [31]	Current Ortho- paedic Practice	Prospec- tive study	40/40	NA	AN	posterolateral	lateral decubitus	100%	19.7±8.1	48.0 ± 7.1	12–18	NA	≥
Deep K et al. (2021) [32]	Arthroplasty Today	Prospec- tive study	66/66	41/58	67.6	posterior	lateral decubitus	100%	14.90 ± 8.22 (4-34)	42.60±6.19 (24-56)	ЧN	NA	≥
Kalteis T et al. (2011) [9]	J Bone Joint Surg [Br]	Prospec- tive study	39/39	15/24	67	DAA	lateral decubitus	100%	18(-1-36)	41(32–51)	NA	AN	≥

 Table 1
 Demographics and study description

Author(year) Journal	Journal	Study design	Pa- tients/ hips N	Gender(M/F)	Mean age (Y)	M/F) Mean Approach age (Y)	position	TAL visible	Anteversion angle Inclination FU (M) angle	Inclination angle		Dis- Level loca- of tions evi- (%) dence	Level of evi- dence
Agarwal A et al. (2020) [33]	Agarwal A et al. Journal of Clini- Prospec- 35/35 18/17 (2020) [33] cal Orthopaedics tive study and Trauma	Prospec- tive study	35/35	18/17	51.52	anterolateral	lateral decubitus	100%	23.8±4.9 (13.9-29.7)	44.8±4.9 (36.6–54.2)	12.7	0	=
Molho DA et al. Journal of (2022) [34] the Americ Academy o Orthopaed Surgeons	Journal of the American Academy of Orthopaedic Surgeons	Case series 31/31	31/31	ΥX	NA	DAA	supine	100%	12.9 (6–22)	48.1 (38–62) >1.5	> 1.5	0	≥

Table 1 (continued)

N number, M male, F female, Y year, TAL transverse acetabular ligament, M month, FU follow-up, DAA direct anterior approach, RCT randomized controlled trial, NA not applicable

the acetabular component between DAA and posterior approach.

TAL identification rate

Twelve of the 19 (63.2%) studies reported TAL identification rates in the literature, and all of them agreed on the application of TAL [9, 17, 21–26, 30, 32–34]; The details regarding these studies, are provided in Table 2. When TAL was used as an intraoperative landmark during THA there were a total of 1144 hips included to identify acetabular component anteversion alignment, and 343 hips included to identify acetabular component abduction alignment.

Excluding the literature with unclear preoperative diagnosis and etiological classification, 2247 hips (91.5%) included in various studies [9, 12–[13, 20–22, 24, 25, 28]–29, 31] were of inflammatory etiology, 208 cases (9.5%) were non- inflammatory hip joint. Only one literature [24] had a comparison of TAL localisation and orientation in inflammatory (OA)vs non-inflammatory hips(ON). In both groups, the TAL can be visualized intra-operatively. However, in non- inflammatory hip, TAL is a better intraoperative landmark for acetabular localization in THA than in inflammatory hip.

Of the measured value of anteversion angle of TAL, 79.1% (905 of 1144 hips) were within the safe zone (15 ± 10) as defined by Lewinnek. Of the measurements of the angle of acetabular component abduction, 81.3% (279 of 343 hips) were within the safe zone (40 ± 10) as defined by Lewinnek.

Appearance of the TAL

Six of the 19 (31.6%) studies reported appearance of the TAL in the literature [12, 13, 17, 20, 22, 25], there were a total of 1306 hips included, of which 94.8% (N=1238), the TAL can be visualized intraoperatively. In 3 studies [13, 20, 25], the appearance of the TAL was classified into four grades according to the scale by Archbold et al. [13]. Among the 3 studies that did (N=1,174), 49.1% (N=576) were Grade 1, TAL immediately visible; 31.7%(N=372) were Grade 2, TAL covered by soft tissue; 17.1% (N=201) were Grade 3, TAL covered by osteophytes; 2.1% (N=25) were Grade 4, TAL not identified, even after adequate clearance.

Anteversion and inclination angle

Four of the 19 (21.1%) studies reported TAL anteversion in the literature [23, 25–27]. Three studies [25–27] found that the TAL correctly represented the main orientation of the acetabulum and was a useful landmark for acetabular component implanted within the safe zone. Therefore, TAL can be used as an anatomical landmark for locating acetabular component anteversion in THA. However, the remaining 1 study [23] reported that TAL anteversion

Author(year)	Study population type	Pa- tients N	Hips N	TAL Identification Rate (%)	Reference standard	Measurement methods
Salal MH (2017) [21]	Patients	31	31	100 (anteversion)	Lewinnek's safe zone	Radiographic measurement (CT)
Hideaki Miyoshi et al. (2012) [<mark>22</mark>]	Patients	46	47	100 (anteversion)	Lewinnek's safe zone	Radiographic measurement (CT)
Yoon BH et al. (2016) [23]	Patients	81	90	91.2 (anteversion)	Lewinnek's safe zone	Radiographic measurement (CT)
Abe H et al. (2012) [24]	Patients	80	80	OA 61 (anteversion) ON 91 (anteversion)	Lewinnek's safe zone	The CT images and 3D template software
Fujita K et al. (2014) [25]	Patients	121	134	94.6 (anteversion)	Lewinnek's safe zone	CT-based and surface registra- tion-type navigation system
LI L et al. (2021) [26]	Patients	194	384	96 (anteversion)	Lewinnek's safe zone	CT-based and surface registra- tion-type navigation system
Ling T et al. (2021) [30]	Patients	132	144	73.6 (anteversion) 84 (inclination)	Lewinnek's safe zone	Radiographic measurement
Epstein NJ et al. (2011) [17]	Patients	63	64	59 (anteversion) 83 (inclination)	Lewinnek's safe zone	Radiographic measurement
Deep K et al. (2021) [32]	Patients	99	99	71.71 (anteversion, inclination)	Lewinnek's safe zone	Imageless computer-assisted navigation
Kalteis T et al. (2011) [9]	Patients	39	39	87(anteversion,inclination)	Lewinnek's safe zone	An imageless navigation system
Agarwal A et al. (2020) [33]	Patients	35	35	100 (anteversion)	Lewinnek's safe zone	Radiographic measurement (CT)
Molho DA et al. (2022) [34]	Patients	31	31	100 (anteversion) 90.4 (inclination)	Lewinnek's safe zone	Radiographic measurement

Table 2 TAL identification rate reported in the literature

N number, TAL transverse acetabular ligament, OA osteoarthritis, ON osteonecrosis, CT computerized tomography, 3D three dimensional

has a large individual variation, and in a significant proportion of hips, the TAL anteversion are outside the safe zone of acetabular component. They were skeptical about using TAL as a reference mark for optimal acetabular component orientation.

Three of the 19 (15.8%) studies were controlled trial of two groups [17, 20, 33]. Two studies [17, 20] compared freehand introduction of acetabular component with TAL-guided introduction for anteversion of acetabular component. Meermans et al. thought the TAL may be used to obtain the appropriate acetabular component anteversion but not acetabular component inclination in THA [20]. But Noah et al. thought the TAL could not be routinely identified during surgery and when used for acetabular component orientation it was no more accurate than free-hand technique [23]. The remaining one compare TAL with mechanical angle guide device for acetabular component orientation. In conclusion, both TAL and mechanical angle guide device can effectively locate acetabular component. The TAL is patient-specific intraoperative landmark independent of patient position, while the mechanical angle guide device can lead to false assessments of acetabular component orientation [33].

Seven of the 19 (36.8%) studies included clinical benefit of using the TAL for intraoperative determination of the anteversion of acetabular component [9, 12, 21–[22, 28, 31]–32]. They consistently found that the TAL was a practical anatomical landmark for determining acetabular component orientation in THA. Kamal Deep et al. described the orientation of outer, middle, and inner margins of TAL with respect to anterior pelvic plane and Lewinnek's safe zone. They showed that the inner margin of TAL provided the best opportunity to orient to acetabular component orientation [32].

Rate of dislocations

Eleven of the 19 (57.9%) studies reported rate of dislocations by using the TAL as a landmark for the orientation of the acetabular component [12, 13, 17, 20–22, 28–30, 33]–34]. there was a total of 2,355 patients and 2,386 hips included, the average rate of dislocations was 0.75%, the follow-up time ranged from 1 to 96 months. There are three comparative studies involving dislocation rates [17, 20, 33]. In total, 90 patients and 90 hips were included in the TAL group. During follow-up, no postoperative dislocations occurred in all patients. A total of 93 patients and 94 hips were included in the control group, the average rate of dislocations was 2.13%.

Discussion

In this systematic review we analyzed 19 articles to determine the significance of TAL as a landmark for the orientation of the acetabular component, and to identify proposed safe zone for acetabular component anteversion and inclination to reduce the risk of dislocation and impingement, achieve stability, maximize range of motion, improve survival. The results of the research indicate that the TAL can be used as a reference landmark to align the acetabular component in the safe zone for anteversion and inclination.

In THA, Lewinnek et al. reported that when the orientation of the acetabular component was set anteversion at 15°±10° and inclination at 40°±10°, the number of hip prosthesis dislocations evidently declined [6]. Since then, the fixed angle was known as the 'safe zone' of Lewinnek et al. for which the surgeons had been pursuing as a reference standard. Taking Lewinnek's safe zone as reference standard, 12 studies [9, 17, 21-26, 30, 32-34] identificated accuracy of TAL in the literature by imaging measurement methods, and agreed that using TAL as an intraoperative landmark was a simple and effective method for proper acetabular component orientation in THA (Table 2). K. Fujita et al. measured anteversion of TAL by aligning the inferomedial rim of acetabular component with the TAL using computer-assisted navigation during the operation, 94.6% (106 of 112 hips) were within the safe zone. They found that the TAL is a useful intraoperative landmark to implant the acetabular component within the safe zone. However, there are also individual differences that we should be aware of [25]. Kamal Deep et al. described the orientation of different parts of TAL for 99 patients relative to anterior pelvic plane. 17.17%, 28.28%,47.47% and 71.71% of acetabular component orientation were within Lewinnek's safe zone, when acetabular component corresponds to acetabular rim, outer, middle, and inner margin of TAL respectively. They found that the inner margin of TAL provided the best opportunity to locate the acetabular component [32].

The TAL spans the inferior acetabular notch and extends to the lateral rim of the acetabulum, which is a useful intraoperative landmark to align the acetabular component in the safe zone for anteversion and inclination. But it is mostly used for normal or primary hip osteoarthritis [9, 35]. Some authors recognize that the TAL may not be a practical intraoperative landmark in the revision THA or in the presence of dysplastic hips [10]. Hirohito Abe et al. compared the anatomical anteversion of TAL by examing 80 hips with osteoarthritis secondary to hip dysplasia and 80 hips with osteonecrosis of the femoral head. There was a significant difference regarding the anatomical anteversion of TAL between groups [24]. Conversely, K. Fujita et al. compared 52 dysplastic hips with 60 non-dysplastic hips, and found that there was no significant difference regarding the anatomical anteversion of TAL between groups [25]. In the group-related comparison of acetabular component orientation guided by the TAL, there was no statistical difference in radiographic anteversion. However, there was a significant statistical difference in radiographic inclination between groups, and the pelves in the dysplastic hip group tended to tilt more anteriorly [22]. TAL is a good intraoperative landmark in hips with normal anatomy including osteonecrosis of the femoral head, TAL is not a reliable intraoperative landmark in hips with osteoarthritis secondary to dysplasia for determining optimal ace-

The orientation of TAL varies greatly among individuals and is influenced by gender. The anteversion of TAL has a remarkable gender difference and is greater in females. 3 studies [24, 27, 32] reported the difference of TAL between gender (Table 4). Hirohito Abe et al.

tabular component orientation during THA [24]. Table 3

gives a summary of the results.

	Dysplastic Group			Non-dysplastic grou	р	
	Hideaki Miyoshi et al. (2012) [22]	Abe H et al. (2012) [24]	Fujita K et al. (2014) [25]	Hideaki Miyoshi et al. (2012) [22]	Abe H et al. (2012) [<mark>24</mark>]	Fujita K et al. (2014) [<mark>25</mark>]
Study Design	retrospective study	prospective study	prospec- tive study	retrospective study	prospective study	prospec- tive study
Patients N (hips)	15(15)	80(80)	(52)	14(15)	80(80)	(60)
Mean age (y)	63.5 (49–83)	54 (10, 34–81)	NA	69.7 (51–84)	47 (15,21–81)	NA
Sex (M/F)	(3/12)	(38/42)	NA	(4/10)	(38/42)	NA
Diagnosis	OA caused by dysplasia	OA caused by dysplasia	NA	OA,12 ON,1 RA, 2	ON	NA
Acetabular component Anteversion (P-Value)	21.5±3.3 (15.7–27.3) 0.917	23(22–25) <0.001	NA	21.4±4.3 (14.5–28.8) NA	17(15–18) NA	NA
Acetabular component Inclination (P-Value)	42.1±6.4 (30.9–54.1) 0.016	66(64–67) < 0.001	NA	35.1±7.3 (22.1–50.7) NA	66(64–67) NA	NA
Pelvic tilt (°) (P-Value)	-3.9±5.9 (-12.8-5.3) 0.074	5.9°±7.1 (-20-20) 0.8	NA	1.9±9.0 (-13.7-14.2) NA	5.6°±6.4 (–12–19) NA	NA
TAL anteversion (°) (P-Value)	NA	16(14.1–17.8) <0.001	21.1±6.9 (7.7–39.3) 0.14	NA	5.7(3.8–7.5) NA	24.1±9.4 (10.3–54.7) NA

 Table 3
 Dysplastic group VS non-dysplastic group

M/F male/female, N number, TAL transverse acetabular ligament, OA osteoarthritis, ON osteonecrosis, RA rheumatoid arthritis, NA not applicable

Author(year)		Male	Female	P-Value
Abe H et al. (2012) [24]	Patients N	38	42	NA
	Anteversion (°)	11° (8.3–14)	20° (17–23)	< 0.001
A.R. Griffin (2012) [27]	Patients N	79	81	NA
	Anteversion (°)	19.0±6.3	22.0 ± 7.4	0.001
Deep K et al. (2021) [32]	Patients N	41	58	NA
	Anteversion (°)	12.04±8.07	16.89±7.71	0.004

Table 4 The difference of TAL between gender

N number, NA not applicable

reported females in the group of hip osteoarthritis had considerably greater TAL anteversion than males, while there were no differences between the sexes in osteone-crosis of the femoral head group [24].

Andrew R. Griffin et al. report the mean anteversion angle of TAL for males and females was $19.0^{\circ}\pm6.3^{\circ}$ and $22.0^{\circ}\pm7.4^{\circ}$ respectively. Statistical analysis showed a significant difference between males and females for all ace-tabular and TAL anteversion angles [27].

Although the TAL was a practical anatomical landmark for determining acetabular component orientation in THA, some TALs were covered by soft tissue or osteophytes, so it may be difficult to visualise intraoperatively. Archbold et al divided TAL into 4 grades according to degree of the appearance [13]. 6 studies reported appearance of the TAL in the literature [12, 13, 17, 20, 22, 25], there were a total of 1306 hips included, of which 94.8% (N=1238), the TAL can be visualized intraoperatively. To accurately expose the TAL in the THA, firstly, we can start with its anatomical structure. Osteotomy was performed on the femoral neck during THA, the femoral head is removed, two important anatomical structures are clearly visible: the ligamenta capitis femoris and the acetabular notch. The ligamenta capitis femoris is a flat triangular fibrous band in the capsule of the hip joint, with bases attached to the TAL and the sides of the acetabulum notch. The TAL spans the inferior acetabular notch and extends to the lateral rim of the acetabulum. Therefore, TAL can be found along the ligamenta capitis femoris and the notch of the acetabulum during surgery to improve TAL exposure. In addition, the acetabular lip loses cartilage at the acetabular notch, forming a TAL across the notch, so the TAL can also be exposed along the acetabular lip in the inferior part of the acetabulum. Secondly, acetabular osteophytes and soft tissues are two major barriers to TAL exposure. Special tools such as teardrop retractors, bone knives, and small acetabular reamers can be used to improve TAL exposure [34, 36]. Osteophytes should be removed gradually, and this needs to be done slowly and carefully to avoid TAL damage. If the TAL cannot be found, it may be inadvertently destroyed in the THA [14]. Finally, after a TAL is found during THA, an acetabular retractor or tear drop retractor can be placed beneath the TAL to avoid occlusion of the osteophytes and soft tissue surrounding the acetabular and fully expose the TAL [34]. Intraoperative spot and line markers can also be used to improve the TAL exposure [37].

In addition, TAL anteversion is also influenced by acetabular anteversion. In the hips with retroverted or pauci-anteverted acetabulum, TAL should be cautiously used as an intraoperative landmark for acetabular component orientation. There was rarely a report to compare the anteversion angle between TAL and acetabulum by a direct measurement method. Byung-Ho Yoon et al. measured the anteversion of TAL in computed tomography arthrography and compared it with the anteversion of acetabulum, there was a significant correlation between two groups. In eight hips, the TAL anteversion (less than 5°) was outside of the safe zone, of which, the acetabular anteversion was also less than 5° in three hips [23].

Similarly, the TAL also has an individual variation influenced by the pelvic orientation, as well as disease and gender. In a few hips, TAL anteversion may be excessive, so we must pay attention to individual variations, especially in patients with severe pelvic tilt [24, 25]. Furthermore, pelvic malrotation can influence TAL-guided acetabular component orientation and result in different clinical outcomes after THA. Tingxian Ling et al. found that backward pelvis malrotation increased TAL-guided acetabular component inclination and anteversion, which contributed to outlier above the safe zone and increased the dislocation rates of the hips after THA by comparing normal pelvis group with backward pelvis malrotation group [30]. For the patients with abnormal pelvic orientation, acetabular component orientation should be performed individually instead of guiding by TAL.

TAL's reliability still needs to be confirmed among landmarks of localization for the acetabular component in THA. In one study (8 cadaveric pelves,14 hips), anatomical anteversions of the TAL, labrum and horns were measured relative to the anterior pelvic plane by using a navigator sensor and an optoelectronic device. The study showed that TAL anteversion was outside the safe zone, the labrum anteversion was within the safe zone [7]. In the other study (160 patients,218 hips), anteversion angles of the four positions at acetabular rim were measured (superiorly to inferiorly) in relation to the anterior pelvic plane. The TAL anteversion angle was closest to the central rim section of the acetabulum which was exactly the main orientation of the acetabulum, while the superior rim section of the acetabulum was relatively retroverted and the inferior rim section of acetabulum was comparatively more anteverted [27].

No clinical studies using TAL as an intraoperative landmark for acetabular component orientation in patients with stiff spine were found. Most patients with ankylosing spondylitis are accompanied by bony ankylosis of the hip joint, and they have bony fusion of the hip joint. As a result, it is difficult to accurately determine the location of the acetabulum and the bony anatomical landmarks surrounding the acetabulum during surgery. At this point, it is also difficult to locate the location of the acetabular component with reference to the bony landmarks. In clinical work, we found that the bone fusion in the hip is mostly located in the upper and outer weightbearing regions, while the soft tissue septum is located in the medial and lower acetabular notch, where the TAL is located. Therefore, for patients with hip ankylosis, using TAL as a landmark for the acetabular component in THA is a better option.

This systematic review was not without limitations. First, most studies included in the systematic review are limited by the low level of evidence and lack of long-term follow-up. Second, many of our studies were smaller case series of 21-100 hips and may have been under -powered to detect a statistically significant difference in adverse events. Therefore, more randomized controlled studies with large sample sizes are needed to allow us to make a valid comparison with a similar cohort to investigate the precision and accuracy of TAL as intraoperative landmark in THA. Although the above limitations exist, one of the strengths of this systematic review is that, for the first time, it provided a quantitative summary of the existing published literatures about TAL's reliability as an intraoperative landmark for acetabular component orientation in THA. The results of our review indicate that TAL may play a more important role than previously as an intraoperative landmark for proper acetabular component orientation in THA.

Conclusions

The TAL is a useful intraoperative landmark for the orientation of the acetabular component within the safe zone in THA, which can reliably be used to align the acetabular component in the safe zone for anteversion and inclination, and using TAL as an intraoperative landmark was a simple, effective method for proper acetabular component orientation in THA. However, the TAL has individual variation influenced by some risk factors, such as gender, abnormal pelvic orientation, dysplastic hips, retroverted or pauci-anteverted acetabulum. For the patients with these risk factors, TAL should be used cautiously as an intraoperative landmark for aligning acetabular component orientation during THA. In addition, more randomized controlled studies with larger numbers of patients are needed to make a valid comparison with a similar cohort to investigate the precision and accuracy of TAL as an intraoperative landmark in THA.

Acknowledgements

None.

Author contributions

Dongfang Ning – study design, data collection and analysis, writing. Feng Xu –manuscript review and revision. Zhongxing Zhang – data collection and analysis. Xiaolong Yang – study design and Jun Wei–literature search. All authors read and approved the fnal manuscript.

Funding

This review was supported by Youth Science Foundation of Guangxi Medical University (GXMUYSF202133). Dongfang Ning receive this funding.

Data Availability

All data generated or analysed during this study are included in this published article.

Declarations

Competing interests

The authors declare that they have no competing interests.

Ethics approval and consent to participate

This systematic review of the literature did not require the approval of Ethics Committee.

Consent for publication

Not applicable.

Received: 9 September 2022 / Accepted: 7 April 2023 Published online: 13 April 2023

References

- Biedermann R, Tonin A, Krismer M, et al. Reducing the risk of dislocation after total hip arthroplasty. The effect of orientation of the acetabular component. J Bone Joint Surg. 2005;87–B:762–9. https://doi. org/10.1302/0301-620X.87B6.14745.
- Lima DD, Chen PC, Colwell W CW. Optimizing acetabular component position to minimize impingement and reduce contact stress. J Bone Joint Surg. 2005;83–A:87–91. https://doi.org/10.2106/00004623-200100022-00005.
- Widmer KH, Zurfluh B. Compliant positioning of total hip components for optimal range of motion. J Orthop Res. 2004;22:815–21. https://doi. org/10.1016/j.orthres.2003.11.001.
- Patil S, Bergula A, Chen PC, Colwell CW, D'Lima DD. Polyethylene wear and acetabular component orientation. J Bone Joint Surg. 2003;85–A:56–63. https://doi.org/10.2106/00004623-200300004-00007.
- Sugano N, Takao M, Sakai T, Nishii T, Miki H. Does CT-based navigation improve the long- term survival in ceramic-on-ceramic THA? Clin Orthop Relat Res. 2003;470:3054–9. https://doi.org/10.1007/s11999-012-2378-4.
- Lewinnek GE, Lewis JL, Tarr R, Compere CL, Zimmerman JR. Dislocations after total hip- replacement arthroplasties. J Bone Joint Surg Am. 1978;60:217–20.
- Viste A, Chouteau J, Testa R, Chèze L, Fessy MH, Moyen B. (2011) Is transverse acetabular ligament an anatomical landmark to reliably orient the cup in primary total hip arthroplasty? Orthop Traumatol Surg Res. 97(3):241–245. https://doi.org/10.1016/j.otsr.2010.07.012
- Hassebrock JD, Makovicka JL, Clarke HD, et al. Frequency, cost, and clinical significance of incidental findings on Preoperative Planning images for

computer-assisted total joint arthroplasty. J Arthroplasty. 2020;35(4):945–9. https://doi.org/10.1016/j.arth.2019.11.030.

- Kalteis T, Sendtner E, Beverland D, et al. The role of the transverse acetabular ligament for acetabular component orientation in total hip replacement: an analysis of acetabular component position and range of movement using navigation software. J Bone Joint Surg Br. 2011;93(8):1021–6. https://doi. org/10.1302/0301-620X.93B8.25720.
- Pearce CJ, Sexton SA, Davies DC, Khaleel A. The transverse acetabular ligament may be used to align the acetabular cup in total hip arthroplasty. Hip Int. 2008;18(1):7–10. https://doi.org/10.5301/hip.2008.5625.
- 11. Hiddema WB, van der Merwe JF, van der Merwe W. The transverse Acetabular ligament as an intraoperative guide to Cup abduction. J Arthroplasty. 2008;31(7):1609–13. https://doi.org/10.1016/j.arth.2016.01.019.
- Idrissi ME, Elibrahimi A, Shimi M, Elmrini A. ACETABULAR COMPONENT ORIENTATION IN TOTAL HIP ARTHROPLASTY: THE ROLE OF ACETABULAR TRANSVERSE LIGAMENT. Acta Ortop Bras. 2016;24(5):267–9. https://doi. org/10.1590/1413-785220162405158405.
- Archbold HA, Mockford B, Molloy D, McConway J, Ogonda L, Beverland D. The transverse acetabular ligament: an aid to orientation of the acetabular component during primary total hip replacement: a preliminary study of 1000 cases investigating postoperative stability. J Bone Joint Surg Br. 2016;88(7):883–6. https://doi.org/10.1302/0301-620X.88B7.17577
- 14. Beverland D. The transverse acetabular ligament: optimizing version. Orthopedics. 2010;33(9):631. https://doi.org/10.3928/01477447-20100722-22.
- Hill JC, Gibson DP, Pagoti R, Beverland DE. Photographic measurement of the inclination of the acetabular component in total hip replacement using the posterior approach. J Bone Joint Surg [Br]. 2010;92–B:1209–14. https://doi. org/10.1302/0301-620X.92B9.24476.
- Beverland DE, O'Neill CK, Rutherford M, Molloy D, Hill JC. Placement of the acetabular component. Bone Joint J. 2016;1 Suppl A98–B. https://doi. org/10.1302/0301-620X.98B1.36343
- Epstein NJ, Woolson ST, Giori NJ. Acetabular component positioning using the transverse acetabular ligament: can you find it and does it help? Clin Orthop Relat Res. 2011;469(2):412–6. https://doi.org/10.1007/ s11999-010-1523-1.
- 18. xford Centre for Evidence-Based Medicine Levels of Evidence. CEBM. (2011).
- Coleman BD, Khan KM, Maffulli N, Cook JL, Wark JD. (2000) Studies of surgical outcome after patellar tendinopathy: clinical signifificance of methodological defificiencies and guidelines for future studies. Scand J Med Sci Sports. 10:2e11. https://doi.org/10.1034/j.1600-0838.2000.010001002.x
- Meermans G, Van Doorn WJ, Koenraadt K, Kats J. The use of the transverse acetabular ligament for determining the orientation of the components in total hip replacement: a randomised controlled trial. Bone Joint J. 2014;96– B(3):312–8. https://doi.org/10.1302/0301-620X.96B3.32989.
- Salal MH. Transverse Acetabular ligament as an anatomical Landmark for Intraoperative Cup Anteversion in primary total hip replacement. J Coll Physicians Surg Pak. 2017;27(10):642–4.
- Miyoshi H, Mikami H, Oba K, Amari R. Anteversion of the acetabular component aligned with the transverse acetabular ligament in total hip arthroplasty. J Arthroplasty. 2012;27(6):916–22. https://doi.org/10.1016/j.arth.2011.10.017.
- Yoon BH, Ha YC, Lee YK, Jo WL, Lee KM, Koo KH. Is transverse acetabular ligament a reliable guide for aligning cup anteversion in total hip arthroplasty?: a measurement by CT arthrography in 90 hips. J Orthop Sci. 2016;21(2):199–204. https://doi.org/10.1016/j.jos.2015.11.007.
- 24. Abe H, Sakai T, Hamasaki T et al. (2012) Is the transverse acetabular ligament a reliable cup orientation guide?. Acta Orthop. 83(5):474–480. https://doi.org/1 0.3109/17453674.2012.727077

- Fujita K, Kabata T, Maeda T, et al. The use of the transverse acetabular ligament in total hip replacement: an analysis of the orientation of the trial acetabular component using a navigation system. Bone Joint J. 2014;96–B(3):306–11. https://doi.org/10.1302/0301-620X.96B3.
- 26. LI L, WANG HL, KANG P, CHEN SG, Tuoheti Y. Transverse acetabular ligament as a marker for acetabular prosthesis anteversion in total hip arthroplasty. Zhongguo Zuzhi Gongcheng Yanjiu. 2021;25(27):4322–6.
- 27. Griffin AR, et al. An in vivo comparison of the orientation of the transverse Acetabular ligament and the Acetabulum. J Arthroplast. 2014;29:574–9. https://doi.org/10.1016/j.arth.2013.08.002.
- Kumar V, Sharma S, James J, Hodgkinson JP, Hemmady MV. Total hip replacement through a posterior approach using a 22 mm diameter femoral head: the role of the transverse acetabular ligament and capsular repair in reducing the rate of dislocation. Bone Joint J. 2014;96–B(9):1202–6. https://doi.org/10.1302/0301-620X.96B9.31831.
- Ho KW, Whitwell GS, Young SK. Reducing the rate of early primary hip dislocation by combining a change in surgical technique and an increase in femoral head diameter to 36 mm. Arch Orthop Trauma Surg. 2012;132(7):1031–6. https://doi.org/10.1007/s00402-012-1508-5.
- Ling T, Ding Z, Yuan M, Zhou K, Zhou Z. The influence of sagittal pelvic malrotation on transverse acetabular ligament guided cup orientation: a retrospective cohort study. BMC Musculoskelet Disord. 2021;22(1):495. https:// doi.org/10.1186/s12891-021-04391-6.
- Archbold HAP, Slomczykowski M, Cairns H, et al. Patient specific cup anteversion in total hip arthroplasty: a computed tomography study investigating the use of the transverse acetabular ligament to control cup placement. Curr Orthop Pract. 2009;20(1):73.
- 32. Deep K, Prabhakara A, Mohan D, Mahajan V, Sameer M. Orientation of transverse Acetabular ligament with reference to anterior pelvic plane. Arthroplast Today. 2020;7:1–6. https://doi.org/10.1016/j.artd.2020.11.018.
- Agarwal A, Pawar I, Singh S, et al. Validation of use of transverse acetabular ligament and mechanical angle guide device to orient the acetabular cup. J Clin Orthop Trauma. 2020;11(5):766–S771. https://doi.org/10.1016/j. jcot.2020.07.034.
- Molho DA, Kuether JP, Rubin LE. Anatomic Navigation using the transverse Acetabular ligament for Acetabular Component Positioning in Total Hip Arthroplasty through the Direct Anterior Approach. J Am Acad Orthop Surg. 2022;30(3):100–3. https://doi.org/10.5435/JAAOS-D-20-00839.
- Kelley TC, Swank ML. Role of navigation in total hip arthroplasty. J Bone Joint Surg Am. 2009;91(Suppl 1):153–8. https://doi.org/10.2106/JBJS.H.01463.
- 36. Sun H, Li S, He Y, Wang T, Yu Z, Yan X. Exposing the transverse acetabular ligament in the presence of large floor osteophytes in primary total hip arthroplasty. Hip international: the journal of clinical and experimental research on hip pathology and therapy. 2016;26(5):498–502. https://doi.org/10.5301/ hipint.5000380.
- Raghavan R, Plakogiannis C. (2018) "Channel Lines": A Simple Surgical Technique to Aid in Achieving Patient-specific Ante-version During Implantation of Uncemented Acetabular Cups. Techniques in orthopaedics (Rockville, Md.), 33(4),264–266. https://doi.org/10.1097/BTO.00000000000256

Publisher's Note

Springer Nature remains neutral with regard to jurisdictional claims in published maps and institutional affiliations.