RESEARCH

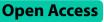

Core decompression with β-tri-calcium phosphate grafts in combination with platelet-rich plasma for the treatment of avascular necrosis of femoral head



Jinyang Lyu^{1,2†}, Tiancong Ma^{1,2†}, Xin Huang^{1,2}, Jingsheng Shi¹, Gangyong Huang^{1,3}, Feiyan Chen¹, Yibing Wei¹, Siqun Wang¹, Jun Xia¹, Guanglei Zhao^{1*†} and Jie Chen^{1*†}

Abstract

Background This study was aimed to investigate whether the application of platelet-rich plasma (PRP) combined with β -tri-calcium phosphate (β -TCP) grafts after core decompression (CD) could improve the clinical outcomes of early stage of avascular necrosis of femoral head.

Methods Forty-five (54 hips) patients with Ficat-Arlet classification stage I-II treated by CD with β -TCP grafts with or without the application of PRP from July 2015 to October 2020 were reviewed. Group A (CD + β -TCP grafts) included 24 patients (29 hips), while group B (CD + β -TCP grafts + PRP) included 21 patients (25 hips). Visual analogue scale (VAS) score, Harris hip score (HHS), change in modified Kerboul angle and the hip joint survival were evaluated and compared between the groups. Patients had a mean follow-up period of 62.1 ± 17.2 months and 59.3 ± 14.8 months in group A and group B, respectively.

Results The mean VAS scores in group A was significantly higher than group B at the 6 months $(2.9 \pm 0.7 \text{ vs } 1.9 \pm 0.6, p < 0.01)$ and final follow up postoperative $(2.8 \pm 1.2 \text{ vs } 2.2 \pm 0.7, p = 0.04)$. The mean HHS in group A was significantly lower than group B at the 6 months $(80.5 \pm 13.8 \text{ vs } 89.8 \pm 12.8, p = 0.02)$. However, at the final follow up, there is no significant difference between the groups $(77.0 \pm 12.4 \text{ vs } 83.1 \pm 9.3, p = 0.07)$. The mean change in modified Kerboul angle was -7.4 \pm 10.6 in group A and -19.9 \pm 13.9 in group B which is statistically significant (p < 0.01). Survivorship from total hip arthroplasty were 86.2%/84% (p = 0.86) at the final follow up, which was not statistically significant. No serious complications were found in both groups.

Conclusions A single dose of PRP combined with CD and β -TCP grafts provided significant pain relief, better functional outcomes, and delayed progression in the short term compared to CD combined with β -TCP grafts. However,

 $^\dagger J$ inyang Lyu and Tiancong Ma contributed equally to this work and share first authorship.

[†]Guanglei Zhao and Jie Chen contributed equally to this work and should be regarded as co-corresponding authors.

*Correspondence: Guanglei Zhao gzhao13@fudan.edu.cn Jie Chen cjhsgk0120@sina.com Full list of author information is available at the end of the article



© The Author(s) 2023. **Open Access** This article is licensed under a Creative Commons Attribution 4.0 International License, which permits use, sharing, adaptation, distribution and reproduction in any medium or format, as long as you give appropriate credit to the original author(s) and the source, provide a link to the Creative Commons licence, and indicate if changes were made. The images or other third party material in this article are included in the article's Creative Commons licence, unless indicated otherwise in a credit line to the material. If material is not included in the article's Creative Commons licence and your intended use is not permitted by statutory regulation or exceeds the permitted use, you will need to obtain permission directly from the copyright holder. To view a copy of this licence, visit http://creativecommons.org/licenses/by/4.0/. The Creative Commons Public Domain Dedication waiver (http://creativecommons.org/publicdomain/zero/1.0/) applies to the data made available in this article, unless otherwise stated in a credit line to the data.

the prognosis of the femoral head did not improve significantly in the long term. In the future, designing new implants to achieve multiple PRP injections may improve the hip preservation rate.

Keywords Core decompression, Platelet-rich plasma, Avascular necrosis of femoral head, Hip-preserving strategy, β -tri-calcium phosphate

Introduction

Avascular necrosis of femoral head (ANFH) is recognized as a refractory disease which usually results in the dysfunction and deterioration of the hip joint [1]. An estimated 300,000 to 600,000 cases of ANFH are diagnosed in the United States, while the estimated cumulative number of patients diagnosed with ANFH in China has reached 8.12 million [2, 3]. High risk factors for the development of ANFH include corticosteroids application, alcohol abuse, trauma, smoking, hyperlipidemia and sickle cell disease [4]. Total hip arthroplasty (THA) is the golden standard treatment once the femoral head collapses [5]. However, ANFH occurs predominantly in patients aged from 20 to 50 years old, which means they could probably undergo at least one revision operation in the future due to the limited prothesis service life [6, 7]. Consequently, a various of hip-preserving strategies such as core decompression (CD), vascularized cortical bone graft implantation, femoral osteotomies and so on, have been introduced to delay the progression of ANFH [8].

Historically, CD has been the most widely used hippreserving surgical procedure since first described in 1960s [9]. It is believed that CD decreases the intramedullary pressure which plays an important role in the pathogenesis of ANFH. However, it is reported that CD alone had a failure rate of up to 77% in Ficat-Arlet Stage II after long-term evaluations [10]. This is because CD does not have superior capacity in facilitating the angiogenesis in the necrotic area. In an attempt to improve rates of hip preservation, platelet-rich plasma (PRP) has been proposed to treat the ANFH currently [11].

PRP, as a biological adjuvant, contains multiple high concentrations of growth factors, such as plateletderived growth factor, transforming growth factor- β , basic fibroblast growth factor, endothelial growth factor, and vascular endothelial growth factor which can induce osteogenesis and angiogenesis by regulating the proliferation and differentiation of the bone marrow-derived mesenchymal stem cells and osteoblastic precursors [12–15]. In addition, PRP is safe to use as it is obtained autologously from the peripheral blood by centrifugation. Recently, PRP is being widely used in orthopaedics for its obvious advantages. Although increasing number of studies have reported excellent clinical outcomes combined with PRP in treating early stage ANFH patients [16, 17], the routine use was still restrained lacking the support of conclusive evidence. There is a need for further investigation on its short and long term outcomes in hip-preserving strategies.

In our clinical centre (Orthopaedics Department of Huashan Hospital Fudan University, Shanghai, China), the angio-conductive β -tri-calcium phosphate (β -TCP) grafts as described previously were chosen to fill in the tunnel left after CD [18]. To our knowledge, its use in combination with PRP after CD to treat ANFH has not been investigated in clinical study. One animal study using the ANFH model demonstrated that PRP combined with β -TCP, which can promote new bone formation and inhibit inflammatory response, showed higher efficiency in repairing ANFH than internal fixation alone [19].What would be the results from combining PRP with core decompression and β -TCP grafts in clinic? We presumed that the application of PRP could further (1) relieve the pain and improve the hip function of early stage ANFH; (2) retard the collapse of the femoral head.

Materials and methods

Patients

The study was performed according to the ethical standards of the Ethics Committee of the National Health Commission, and written approval was obtained from the Ethics Committee of Huashan Hospital Fudan University, Shanghai, China. All the patients provided written informed consent.

This study reviewed 52 consecutive patients undergoing CD+ β -TCP grafts with or without the application of PRP from July 2015 to October 2020. All participants were classified by the modified Ficat-Arlet classification system [20] according to the plain radiographs of the hips at the anteroposterior and frog-leg lateral positions. This is the most widely used radiographic classification, where stage I presents normal or minor changes such as blurring of the trabecular pattern, stage II shows signs of a sclerotic rim or radiolucent subchondral crescent, while stage III and IV present the partial or complete collapse of the femoral heads respectively. Magnetic resonance with T1, T2 and STIR sequences were also examined and the modified Kerboul angle [21] was measured before operation.

The inclusion criteria were: (1) patients aged from 18–70 years old, of either sex; (2) ANFH diagnosis with Ficat-Arlet classification I-II stage(either unilateral

or bilateral);(3) No history of hip trauma; (4) all the medical history and radiographic data available;(5) the minimum follow- up period > 2 years. The exclusive criteria were: (1) patients lost to follow up; (2) a history of hip surgery on the same side; (3) Ficat-Arlet classification III-IV stage;(4) patients with history of infections, tumours, rheumatoid arthritis, bone marrow suppression or patients in pregnancy. After screening, two patients were excluded because of previous hip surgery, two patients were excluded as the Ficat-Arlet classification reached III stage and three patients lost follow up. Finally, a total of forty-five (54 hips) patients were involved. Group A (CD + β -TCP grafts) included 24 patients (29 hips), while group B (CD+ β -TCP grafts + PRP) included 21 patients (25 hips) (Table 1). Average age of the patients at the time of surgery was 45.8 years (range from 22 to 70 years, median 47 years) in group A and 39.6 years (range from 21 to 52 years, median 35 years) in group B. 19 patients (79.2%) in group A and 17 patients (81%) in group B had unilateral hip involvement, whereas bilateral involvement was seen 5 patients (20.8%) in group A and 4 patients (19.0%) in group B. In group A, 58.3% patients had the history of corticosteroids administration and 29.1% patients had the history of alcohol abuse. In group B, 66.7% patients had the history of corticosteroids application and 23.8% patients had the history of chronic alcoholism. We had 7 hips cases in stage I and 22 hips cases in stage II in group A, 6 hips cases in stage I and 19 hips cases in stage II in group B. The mean final follow-up periods were 62.1 ± 17.2 months and 59.3 ± 14.8 in group A and B respectively.

Table	e 1	Basic demogra	phic and	l epide	emiolo	ogic d	ata

Variables	Group A (<i>N</i> =24)	Group B (<i>N</i> =21)	
Gender (male/female)	16/8	16/5	
Age at surgery (mean \pm SD; years)	45.8±11.7	39.6±10.8	
Hip involved			
Unilateral (%)	19(79.2%)	17(81.0%)	
Bilateral (%)	5(20.8%)	4(19.0%)	
Etiology			
Corticosteroids (%)	14(58.3%)	14(66.7%)	
Alcohol (%)	7(29.1%)	5(23.8%)	
Others (%)	3(12.6%)	2(9.5%)	
Ficat-Arlet classification (hips)			
Class I (%)	7(24.1%)	6(24.0%)	
Class II (%)	22(75.9%)	19(76.0%)	
Follow-up (months)	62.1 ± 17.2	59.3 ± 14.8	

SD Standard Deviation

Platelet-rich plasma preparation

The platelet-rich plasma was prepared as per the instruction of the Platelet Rich Plasma Preparation Kits produced by Shandong Wego New Life Medical Devices CO., Ltd.After the induction of anesthesia, 30 ml peripheral venous blood was harvested using the Platelet Rich Plasma Preparation Kits The sample was centrifuged for 10 min at 1400 rpm to obtain the buffy coat, followed by second centrifugation for 5 min at 2350 rpm. After the supernatant was removed, the remaining was the PRP.

Calcium chloride and thrombin were added to keep the bio-activity of PRP.

Surgical procedure

The surgical procedure was performed as per the previous published study [18]. The procedure was performed on a traction table in the supine position under general anesthesia in all patients. A guide wire was inserted from the level of lesser trochanter, through the centre of the femur neck, to 5 mm below the cartilage of the femoral head (Fig. 1). The position of the guide wire was confirmed by anteroposterior and lateral X-rays. An approximately 1-2 cm skin incision was made along the femoral shaft, with the guide wire as centre; subcutaneous fascia and vastus lateralis were carefully cut layer by layer until reaching the bone. Then a bone channel of 8 mm diameter was drilled over the K-wire to have adequate core decompression. During drilling, bone sludge containing mesenchymal stem cells, stromal cells, and blood cells was collected, immediately mixed with 3 g porous and 5 g dense β -TCP granules [18] and in addition mixed with or without pre-prepared PRP (Fig. 2). Necrosis debridement was carried out with the reamer through progressive expansion of the blades. Using the graft delivery system, the above mixture was grafted and impacted into the necrotic area. The β-TCP rod (Shanghai Bio-Lu Biomaterials Co, Ltd) was then inserted and must extend at least to the two third of the femoral head to facilitate new tissue formation. After fluoroscopic confirmation of implant positioning, the incision was cleaned and sutured.

Rehabilitation

All patients followed a standard post-operative rehabilitation program [18, 22]. Patients were kept nonweight-bearing on the operative side for three months and allowed to walk with the crutches. Partial weightbearing was allowed for the subsequent four weeks and full weight-bearing was started on the fifth month. The exercise of the gluteal muscles and quadriceps was encouraged.

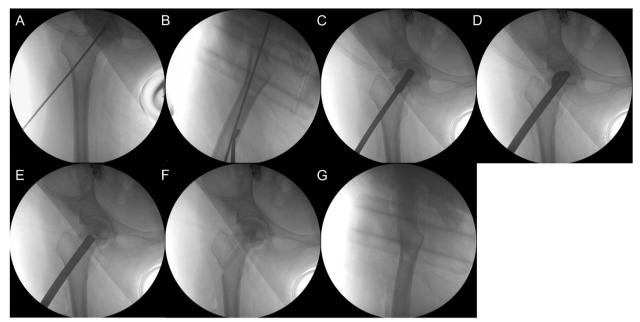

Fig. 1 Intraoperative positioning by X-rays. The position of the guide wire was confirmed by anteroposterior (A) and lateral (B) X-rays. C A bone channel was reamed out over the K-wire to achieve core decompression. D Necrosis debridement was carried out with the reamer through progressive expansion of the blades. E The porous and dense granules previously mixed with bone sludge and pre-prepared PRP (Fig. 2) were grafted and impacted into the necrotic area. F and G The β -TCP rod was then inserted and implant positioning was confirmed by anteroposterior and lateral X-rays finally

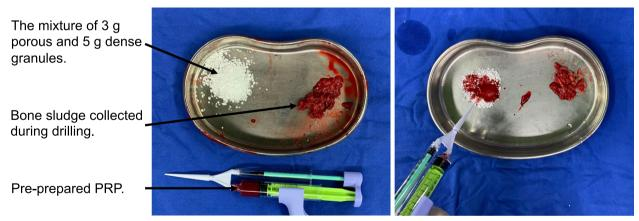

Fig. 2 The porous and dense granules mixed with bone sludge, and then immediately mixed with pre-prepared PRP

Clinical assessment

Pain relief and function of the hip were assessed by visual analogue scale (VAS) score and Harris hip score (HHS) [23], respectively, at different time points(before surgery, at 6 months and > 2 years follow up). At each follow up, anteroposterior and frog-leg lateral radio-graphs were evaluated to monitor the collapse of the femoral head. The MRI images of the hips were

followed up every year to assess the change of modified Kerboul angle compared with the pre-operative one.

Statistical analysis

SPSS (version18.0; SPSS Inc, Chicago) was used to analyse the data. The Kaplan–Meier method was used to make survival curves in order to assess the survivorship free from THA. Comparison between the two groups was performed using independent samples t-test for continuous data and Mann–Whitney U test for non-parametric data. A p value less than 0.5 was considered significant.

Results

The mean VAS score was 4.7 ± 0.9 in group A and 4.7 ± 0.8 in group B at the baseline (p = 0.98) and reduced to 2.9 ± 0.7 in group A and 1.9 ± 0.6 in group B at 6 months postoperative. At the final follow up, the VAS score has reduced to 2.8 ± 1.2 in group A and 2.2 ± 0.7 in group B. The mean VAS scores in group B was significantly lower than group A at 6 months (p < 0.01) and final follow up postoperative (p = 0.04) (Table 2).

The mean HHS was 64.6 ± 4.1 in group A and 64.7 ± 4.7 in group B at the baseline (p = 0.92) and increased to 80.5 ± 13.8 in group A and 89.8 ± 12.8 in group B at 6 months postoperative. At the final follow up, the score reduced to 77.0 ± 12.4 in group A and 83.1 ± 9.3 in group B. The mean HHS in group B was significantly higher than group A at 6 months (p = 0.02). However, at the final follow up, there is no significant difference between the groups (p = 0.07) (Table 3).

The mean modified Kerboul angle was $202\pm7.2^{\circ}$ in group A and $203.9\pm5.6^{\circ}$ in group B at the baseline (p=0.57) and reduced to $195.4\pm9.8^{\circ}$ in group A and $189.1\pm16.0^{\circ}$ in group B at final follow up postoperative. The mean change in modified Kerboul angle was $-7.4\pm10.6^{\circ}$ in group A and $-19.9\pm13.9^{\circ}$ in group B which is statistically significant (p < 0.01) (Table 4).

In both groups, THA occurred in four collapsed femoral heads at the final follow up. Survivorship from THA at the final follow were 86.2%vs.84% (p = 0.86); as shown by the Kaplan–Meier survival curve (Fig. 3), which was not statistically significant. All hips that had undergone THA were in Stage II of the Ficat-Arlet classification system. In group A, there were two failed hips caused by corticosteroids and two by alcohol, while in group B, there were three failed hips caused by corticosteroids and one by other reason. No serious complications were found in both groups.

Table 2 VAS score at the baseline and after intervention

Description(mean \pm SD)	Group A	Group B	<i>p</i> Value
VAS Score preoperative	4.7 ± 0.9	4.7 ± 0.8	0.98
VAS Score at 6 months	2.9 ± 0.7	1.9 ± 0.6	< 0.01
VAS Score final	2.8 ± 1.2	2.2 ± 0.7	0.04

VAS Visual Analogue Scale, SD Standard Deviation

Table 3 HHS Score At The Baseline And After Inte	tervention
--	------------

Description(mean \pm SD)	Group A	Group B	<i>p</i> Value
HHS preoperative	64.6 ± 4.1	64.7 ± 4.7	0.92
HHS at 6 months	80.5 ± 13.8	89.8 ± 12.8	0.024
HHS final	77.0+12.4	83.1 + 9.3	0.07

HHS Harris Hip Score, SD Standard Deviation

Discussion

In the present study, the clinical assessment data of 45 early stage ANFH patients who received CD plus β -TCP grafts with or without the application of PRP treatment from July 2015 to October 2020 was retrospectively analysed. Our study indicated that the application of PRP combining with CD and β -TCP grafts could significantly improve the symptoms and inhibit the progression of femoral head necrosis in the short term. Unfortunately, it did not significantly improve the rate of hip preservation.

The β -TCP material has been gradually studied and applied in ANFH because of their good biocompatibility, biodegradability, and osseointegration properties [24]. The β -TCP bio-ceramics grafts used in our study were designed and produced by Bio-Lu Biomaterial Co., Ltd. The pore size and interconnection diameter of the porous microstructure were optimized for a good compromise between angio-conductivity and mechanical property, which contribute significantly to the capacity of vascularization and osteogenesis. After implantation in the femoral head, the mechanical strength of the femoral neck and femoral head recovers gradually as the bio-ceramics degrade and new bone is formed, until the biomechanical support is fully restored.

Our team has achieved good results reporting an overall joint survival rate of 90.27% in the previous study of the application of bio-ceramic grafts prepared by β -TCP in the treatment of early femoral head necrosis [18].In our present study, the total hip survival rate was 86.2% at the mean time of 60 months follow-up. The overall survival rate were well-matched but the follow up time was much longer than the previous one. Wan et al. [22]

 Table 4
 Modified
 Kerboul
 angle
 at
 the
 baseline
 and
 after
 intervention

Description(mean \pm SD)	Group A(°)	Group B(°)	<i>p</i> Value
Modified Kerboul Angle preopera- tive	202.8 ± 7.2	203.9 ± 5.6	0.57
Modified Kerboul Angle final	195.4 ± 9.8	189.1 ± 16.0	0.12
Change in the Modified Kerboul Angle	-7.4±10.6	-19.9±13.9	< 0.01

SD Standard Deviation

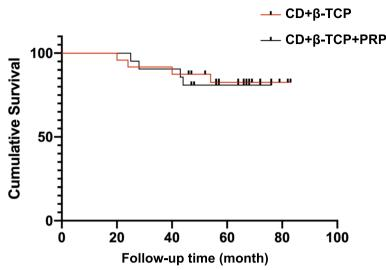

Fig. 3 Cumulative survival of two groups during follow-up time

compared the outcome of different bone grafts including the free fibular graft, the free vascularized fibular graft, autologous iliac bone, and β -TCP graft in early stage of ANFH. Satisfactory early-middle outcomes were shown in all the four bone graft implantation. However, as compared to other bone grafts, the β -TCP graft has the advantages of shorter operation time and lesser blood loss. In addition, the application of β -TCP grafts would not cause any damage to other parts of the body.

.PRP is defined as the plasma fraction of autologous blood with platelet concentrations above baseline. The normal platelet concentration is 200,000–450,000/ml. Studies have shown that clinical efficacy can be expected to increase by at least 4 times baseline (1 million/ml). Platelets play an important role in the normal healing response through the local secretion of growth factors and the recruitment of repair cells [25]. PRP may exert the beneficial effect in ANFH in the following ways: inducing angiogenesis and osteogenesis to accelerate bone healing, inhibiting inflammatory reactions in necrotic lesions, and preventing apoptosis induced by glucocorticoids [26, 27].

Theoretically, the CD combined with the β -TCP grafts provided the 'land' for the bone regeneration. For better healing, extra 'fertilizer'--PRP, is needed. Our study shows that the application of combining PRP with CD and β -TCP grafts can significantly improve the symptoms including VAS scores at 6 months (p < 0.01), HHS (p = 0.02) and inhibit the progression of femoral head necrosis in the short term with change in the modified Kerboul angle (p < 0.01) as compared with group A. Unfortunately, it does not significantly improve the rate of hip preservation at the finial follow up (p = 0.86). Aggarwal et al. [25] conducted a prospective randomized double blinded comparative study in 40 early stage ANFH patients to investigate the efficacy of CD+PRP compared with CD alone, and the results showed that PRP use after CD provides significant pain relief, better midterm functional outcome, retards the progression, and enhances the survivorship free from reoperation for hip arthroplasty and femoral head collapse than CD alone. The survivorship from femoral head collapse in PRP+CD group/ CD group was 84%/68%. Compared with the CD+ β -TCP group in our study, the survival rate in CD group was much lower, which indicates the significance of the mechanical support of β -TCP grafts and the adjuvant function of PRP.

In another study, Marco Grassi et al. [16] reported that core decompression combined with PRP could be indicated as a treatment for the I and II stages of ANFH in a prospective not controlled study The overall survival rate was 80% at two years follow up and 47% at five years follow up. Our hip-preserving strategy with the combination of $CD + PRP + \beta$ -TCP presented better survival rate both at the two years and five years follow up.

In a prospective comparative study [28], forty-four patients (57 hips) with early ANFH were randomized into two groups: group A received CD, autologous bone marrow buffy coat (BBC) and β -TCP grafts; group B received treatment of CD with β -TCP grafts. BBC is obtained from bone marrow and it has stem cell activity to promote cell proliferation. The survival rate in group A was 95.5%, which is much higher than our results in PRP group. However, in this study, the patients age was much younger and the follow up time was relatively shorter than ours. Similar survival rate was reported in group B at the final follow up as compared to our study

in $CD + \beta$ -TCP group. Compared with BBC, the preparation of PRP is more minimally invasive and convenient.

Our result suggests that single-dose PRP effectively inhibits the progression of femoral head necrosis (modified Kerboul angle, p < 0.01), but also suggests that single-dose PRP may not be able to improve hip preservation rate, even with early stage ANFH. In the latest case report [29], the authors presented a case of ARCO IV glucocorticoid-induced ANFH received five consecutive ultrasound-guided intra-articular injections of PRP. Surprisingly, at 9-month follow-up, clinical and radiological reassessments demonstrated favorable outcomes. This case highlights the therapeutic potential of multiple times PRP injections for ANFH, even late-stage ANFH. At present, there is no relevant literature to propose a new solution. On the basis of the previous research, our team designed a femoral head implantation catheter technology (an invention patent has been applied for), hoping to achieve continuous input of PRP after CD to obtain better therapeutic effect and inhibit the progress of femoral head necrosis, and improve the hip preservation rate.

The results of the current series should be interpreted acknowledging certain limitations. Our study was retrospective without rigorous paired controls, and the strength of the evidence is limited. Second, the small sample size of this study still requires a large number of patients to support the further advantages of CD and β -TCP grafts combined with PRP. The specific location and size of the lesion were not analysed. In addition, some patients had bilateral disease; however, we analysed each hip independently. Study results may have been different if survival without THA, reoperation, or femoral head collapse was analysed for only one hip per patient.

Conclusions

A single dose of PRP combined with CD and β -TCP grafts provided significant pain relief, better functional outcomes, and delayed progression in the short term compared to CD combined with β -TCP grafts. However, the prognosis of the femoral head did not improve significantly in the long term. In the future, designing new implants to achieve multiple PRP injections may improve the hip preservation rate.

Abbreviations

PRP	Platelet-rich plasma
β-ΤСΡ	β-Tri-calcium phosphate
CD	Core decompression
VAS	Visual analogue scale
HHS	Harris hip score
ANFH	Avascular necrosis of femoral head
THA	Total hip arthroplasty
BBC	Bone marrow buffy coat

Acknowledgements

Not applicable.

Authors' contributions

JC, GZ were the principal investigators of the study. JC, GZ, JL and TM participated in the design of the study and performed the statistical analysis. XH, JS, GH and YW wrote the study protocol. JL obtained local ethics approval. JX, SW and JC obtained grant funding. JL and TM drafted this article. All authors read and approved the final manuscript.

Funding

This work was supported by grants from the Ministry of Science and Technology of China (2020YFC2002804), Shanghai Municipal Health Commission (201940170) and Natural Science Foundation of Shanghai (21ZR1411000).

Availability of data and materials

The datasets used and/or analyzed during the current study available from the corresponding author on reasonable request.

Declarations

Ethics approval and consent to participate

The study was performed according to the ethical standards of the Ethics Committee of the National Health Commission, and written approval was obtained from the Ethics Committee of Huashan Hospital Fudan University. All the patients provided written informed consent.

Consent for publication

Not applicable.

Competing interests

The authors declare that they have no competing interests.

Author details

¹Department of Orthopaedic Surgery, Huashan Hospital Fudan University, 12Th Wulumuqi Middle Road, Jing'an District, Shanghai, China. ²Fudan University, 220Th Handan Road, Yang'pu District, Shanghai, China. ³Department of Orthopaedic Surgery, North Branch of Huashan Hospital Fudan University, 518Th Jingpohu Road, Bao'shan District, , Shanghai, China.

Received: 25 September 2022 Accepted: 27 December 2022 Published online: 18 January 2023

References

- Mont MA, Zywiel MG, Marker DR, McGrath MS, Delanois RE. The natural history of untreated asymptomatic osteonecrosis of the femoral head: a systematic literature review. J Bone Joint Surg Am. 2010;92(12):2165–70.
- Zhao D, Zhang F, Wang B, Liu B, Li L, Kim SY, Goodman SB, Hernigou P, Cui Q, Lineaweaver WC, et al. Guidelines for clinical diagnosis and treatment of osteonecrosis of the femoral head in adults (2019 version). J Orthop Transl. 2020;21:100–10.
- 3. Zalavras CG, Lieberman JR. Osteonecrosis of the femoral head: evaluation and treatment. J Am Acad Orthop Surg. 2014;22(7):455–64.
- Chan KL, Mok CC. Glucocorticoid-induced avascular bone necrosis: diagnosis and management. Open orthop J. 2012;6:449–57.
- Johnson AJ, Mont MA, Tsao AK, Jones LC. Treatment of femoral head osteonecrosis in the United States: 16-year analysis of the Nationwide Inpatient Sample. Clin Orthop Relat Res. 2014;472(2):617–23.
- Kim YH, Choi Y, Kim JS. Cementless total hip arthroplasty with ceramicon-ceramic bearing in patients younger than 45 years with femoral-head osteonecrosis. Int Orthop. 2010;34(8):1123–7.
- Hernigou P, Poignard A, Nogier A, Manicom O. Fate of very small asymptomatic stage-I osteonecrotic lesions of the hip. J Bone Joint Surg Am. 2004;86(12):2589–93.
- Hong YC, Zhong HM, Lin T, Shi JB. Comparison of core decompression and conservative treatment for avascular necrosis of femoral head at early stage: a meta-analysis. Int J Clin Exp Med. 2015;8(4):5207–16.

- 9. Lieberman JR. Core decompression for osteonecrosis of the hip. Clin Orthop Relat Res. 2004;418:29–33.
- 10. Yoon TR, Song EK, Rowe SM, Park CH. Failure after core decompression in osteonecrosis of the femoral head. Int Orthop. 2001;24(6):316–8.
- 11. Rocchi M, Del Piccolo N, Mazzotta A, Giavaresi G, Fini M, Facchini F, Stagni C, Dallari D. Core decompression with bone chips allograft in combination with fibrin platelet-rich plasma and concentrated autologous mesenchymal stromal cells, isolated from bone marrow: results for the treatment of avascular necrosis of the femoral head after 2 years minimum follow-up. Hip Int. 2020;30(2_suppl):3–12.
- Zhang XL, Shi KQ, Jia PT, Jiang LH, Liu YH, Chen X, Zhou ZY, Li YX, Wang LS. Effects of platelet-rich plasma on angiogenesis and osteogenesisassociated factors in rabbits with avascular necrosis of the femoral head. Eur Rev Med Pharmacol Sci. 2018;22(7):2143–52.
- Lanzillotti C, De Mattei M, Mazziotta C, Taraballi F, Rotondo JC, Tognon M, Martini F. Long Non-coding RNAs and MicroRNAs Interplay in Osteogenic Differentiation of Mesenchymal Stem Cells. Front Cell Dev Biol. 2021;9:646032.
- 14. Plachokova AS, Nikolidakis D, Mulder J, Jansen JA, Creugers NH. Effect of platelet-rich plasma on bone regeneration in dentistry: a systematic review. Clin Oral Implant Res. 2008;19(6):539–45.
- Khan AS, Zaheer N, Zaigham AM, Shahbaz M, Zaheer U, Alam MK. Effect of Platelet-Rich Plasma on Bone Healing in Immediate Implants Analyzed by Cone Beam Computerized Tomography: A Randomized Controlled Trial. Biomed Res Int. 2021;2021:6685991.
- Grassi M, Salari P, Massetti D, Papalia GF, Gigante A. Treatment of avascular osteonecrosis of femoral head by core decompression and platelet-rich plasma: a prospective not controlled study. Int Orthop. 2020;44(7):1287–94.
- Han J, Gao F, Li Y, Ma J, Sun W, Shi L, Wu X, Li T. The Use of Platelet-Rich Plasma for the Treatment of Osteonecrosis of the Femoral Head: A Systematic Review. Biomed Res Int. 2020;2020:2642439.
- Lu Y, Lu X, Li M, Chen X, Liu Y, Feng X, Yu J, Zhang C, Niu D, Wang S, et al. Minimally invasive treatment for osteonecrosis of the femoral head with angioconductive bioceramic rod. Int Orthop. 2018;42(7):1567–73.
- Zhang XL, Wang YM, Chu K, Wang ZH, Liu YH, Jiang LH, Chen X, Zhou ZY, Yin G. The application of PRP combined with TCP in repairing avascular necrosis of the femoral head after femoral neck fracture in rabbit. Eur Rev Med Pharmacol Sci. 2018;22(4):903–9.
- 20. Ficat RP. Idiopathic bone necrosis of the femoral head. Early diagnosis and treatment. J Bone Joint Surg Br volume. 1985;67(1):3–9.
- Ha YC, Jung WH, Kim JR, Seong NH, Kim SY, Koo KH. Prediction of collapse in femoral head osteonecrosis: a modified Kerboul method with use of magnetic resonance images. J Bone Joint Surg Am. 2006;88(Suppl 3):35–40.
- Wan J, Hu Y, Li J, Zeng Y, Ren H. Comparison of the outcome of different bone grafts combined with modified core decompression for the treatment of ARCO II stage femoral head necrosis. Int Orthop. 2022;46(9):1955–62.
- Harris WH. Traumatic arthritis of the hip after dislocation and acetabular fractures: treatment by mold arthroplasty. An end-result study using a new method of result evaluation. J Bone Joint Surg Am. 1969;51(4):737–55.
- 24. Li B, Lei P, Liu H, Tian X, Wen T, Hu R, Hu Y. Clinical value of 3D printing guide plate in core decompression plus porous bioceramics rod placement for the treatment of early osteonecrosis of the femoral head. J Orthop Surg Res. 2018;13(1):130.
- Aggarwal AK, Poornalingam K, Jain A, Prakash M. Combining Platelet-Rich Plasma Instillation With Core Decompression Improves Functional Outcome and Delays Progression in Early-Stage Avascular Necrosis of Femoral Head: a 4.5- to 6-Year Prospective Randomized Comparative Study. J Arthroplasty. 2021;36(1):54–61.
- Xu HH, Li SM, Fang L, Xia CJ, Zhang P, Xu R, Shi ZY, Zou Z, Ge QW, Wang P, et al. Platelet-rich plasma promotes bone formation, restrains adipogenesis and accelerates vascularization to relieve steroids-induced osteonecrosis of the femoral head. Platelets. 2021;32(7):950–9.
- Tao SC, Yuan T, Rui BY, Zhu ZZ, Guo SC, Zhang CQ. Exosomes derived from human platelet-rich plasma prevent apoptosis induced by glucocorticoid-associated endoplasmic reticulum stress in rat osteonecrosis of the femoral head via the Akt/Bad/Bcl-2 signal pathway. Theranostics. 2017;7(3):733–50.

- 28. Li Q, Liao W, Fu G, Liao J, Zhang R, Li M, Yang Y, Ma Y, Zheng M, Zheng Q. Combining autologous bone marrow buffy coat and angioconductive bioceramic rod grafting with advanced core decompression improves short-term outcomes in early avascular necrosis of the femoral head: a prospective, randomized, comparative study. Stem Cell Res Ther. 2021;12(1):354.
- Luan S, Liu C, Lin C, Ma C, Wu S. Platelet-rich plasma for the treatment of adolescent late-stage femoral head necrosis: a case report. Regen Med. 2020;15(9):2067–73.

Publisher's Note

Springer Nature remains neutral with regard to jurisdictional claims in published maps and institutional affiliations.

Ready to submit your research? Choose BMC and benefit from:

- fast, convenient online submission
- thorough peer review by experienced researchers in your field
- rapid publication on acceptance
- support for research data, including large and complex data types
- gold Open Access which fosters wider collaboration and increased citations
- maximum visibility for your research: over 100M website views per year

At BMC, research is always in progress.

Learn more biomedcentral.com/submissions

