# RESEARCH

# **Open Access**



# Clinical and radiographic outcomes after total hip arthroplasty with the NANOS neck preserving hip stem: a 10 to 16-year follow-up study

Vincenzo De Santis<sup>1,2</sup>, Nadia Bonfiglio<sup>2,3</sup>, Mattia Basilico<sup>2,3</sup>, Greta Tanzi Germani<sup>2</sup>, Maria Rosaria Matrangolo<sup>2,3</sup>, Angelo Carosini<sup>2,3</sup>, Giuseppe Malerba<sup>3\*</sup> and Giulio Maccauro<sup>2,3</sup>

### Abstract

**Background:** Short-stem Hip Arthroplasty (SHA) are increasingly implanted in recent years thanks to their potential advantage in preserving metaphyseal bone-stock. Among them, the NANOS<sup>®</sup> short-stem implant demonstrated satisfactory results to short and mid-term. The purpose of this retrospective study was to evaluate the clinical and radiographic outcome of the Nanos<sup>®</sup> short stem at a minimum follow-up of 10 years.

**Methods:** Sixty-seven patients aged  $53 \pm 20$  years were enlisted in the study, for a total of 72 hips. Primary outcomes were survivorship of the implant and clinical outcome measured using the Hip disability and Osteoarthritis Outcome scores (HOOS) and the Short Form Survey (SF12) questionnaire. The secondary outcome was a radiological evaluation calculating the inclination and the anteversion angle of the acetabular cup for each implant and investigating osteolysis, heterotopic ossifications and stem position.

**Results:** We observed a 95.5% stem survivorship. The complication rate was 7.6% and three implants underwent revision because of an aseptic loosening, an infection and a periprosthetic fracture due to trauma.

Among 58 patients (63 hips) evaluated in an outpatient visit 10–16 years after surgery, improvement in clinically relevant scores comparing with baseline was observed: HOOS score increased after surgery in all its subcategories (from  $32.25 \pm 14.07\%$  up to  $91.91 \pm 9.13\%$ ) as well as SF12 which increased by more than 18 percentage points.

On clinical assessment, the range of motion (ROM) was restored at follow-up, 1 patient (1.7%) showed a squeaking hip and 2 (3.4%) reported *leg-length discrepancy*. Neutral stem positioning was achieved in 58 hips and heterotopic ossifications occurred in 10 hips (16%).

**Conclusions:** The current study reports good clinical and radiological outcomes following NANOS<sup>®</sup> short-stem hip implant at minimum 10 years-follow-up. Since the high rate of stem survivorship, the low complication rate demonstrated and the overall patient satisfaction, our results suggest NANOS<sup>®</sup> neck-preserving prostheses should be considered as a valid alternative to standard implants.

Keywords: Total hip arthroplasty, Short stem hip arthroplasty, Survivorship, Outcome

\*Correspondence: drgmalerba@gmail.com <sup>3</sup> Department of Orthopaedics, Fondazione Policlinico Universitario A. Gemelli IRCSS, Università Cattolica del Sacro Cuore, Largo A. Gemelli 8, 00168 Rome, RM, Italy

Full list of author information is available at the end of the article



## Background

The incidence of Total Hip Arthroplasty (THA) in young patients is currently increasing [1]. Restoring high-impact lifestyle and attaining high levels of pain relief and

© The Author(s) 2022. **Open Access** This article is licensed under a Creative Commons Attribution 4.0 International License, which permits use, sharing, adaptation, distribution and reproduction in any medium or format, as long as you give appropriate credit to the original author(s) and the source, provide a link to the Creative Commons licence, and indicate if changes were made. The images or other third party material in this article are included in the article's Creative Commons licence, unless indicated otherwise in a credit line to the material. If material is not included in the article's Creative Commons licence and your intended use is not permitted by statutory regulation or exceeds the permitted use, you will need to obtain permission directly from the copyright holder. To view a copy of this licence, visit http://creativecommons.org/licenses/by/4.0/. The Creative Commons Public Domain Dedication waiver (http://creativecommons.org/publicdomain/zero/1.0/) applies to the data made available in this article, unless otherwise stated in a credit line to the data.

enhanced function are the targets after THA in young patients [2]. Nevertheless, it involves a greater risk of long-term complications and therefore future revision within their lifetime [3]. As a result, it was necessary to guarantee a longer life of the implants, introducing more wear resistant bearing surfaces and developing prosthetic models that preserve the bone stock [4–6]. The amount of remaining bone stock is an important technical aspect in planning revision hip arthroplasty [7].

The short-stem implants were designed to facilitate a minimally invasive approach since they anchored mostly in the femoral head-metaphysis area and were hypothesized to preserve more bone stock ensuring better condition in case of revision surgery [8–15]. Several Short-stem Hip Arthroplasty (SHA) implants have been introduced and developed during the last decades [16-18]. They are classified according to several items such as the anchoring femoral zone, the anatomic region they occupy, main stress distribution zones, geometric design, bone resection level in the femoral head, neck or metaphysis and the orientation axes used for insertion [8, 17, 19, 20]. Though long-term studies are not available yet, the SHAs have demonstrated good short- and mid-term clinical and radiographic outcomes and early survival rates comparable to standard stems [21-25].

Among them, the NANOS<sup>®</sup> short-stem implant (Smith & Nephew, Marl, Germany) demonstrated satisfactory results to short- and mid-term [23, 26-28]. The NANOS® short-stem implant was introduced in 2004 and it is designed to have an extended contact area at the calcar region to ensure optimal load transfer and to bind along the distal lateral cortex to support and compensate for varus load [11]. The NANOS<sup>®</sup> stem is made of a proximal osteoconductive coated titanium forged-alloy (ISO 5832-3) and an additional calcium phosphate coating. It is a partial collum design that yields metaphyseal anchoring and load transfer and requires minimal bone resection [29]. Since a minimum of ten-year survival should be considered to support the comparison with conventional stems, this retrospective study aims to evaluate the survivorship and the clinical outcome and secondly the radiographic outcome of NANOS<sup>®</sup> short-stem prosthesis over 10 years of follow-up [30]. We assume that NANOS neck preserving stems are a viable option in hip arthroplasty, particularly in young patients.

#### **Material and methods**

Through our hospital database system, we identified a cohort of patients who underwent total hip replacement using the NANOS<sup>®</sup> short-stem prosthesis between 2005, when the implant was introduced in our hospital, and January 2011, in order to have a minimum follow-up of 10 years.

jects; expression of informed consent to take part in the study. The patient's medical records and the operative reports were reviewed in order to collect clinical scores and sur-

gery data of each subject. Stem survivorship and a clinical assessment were con-

sidered as the primary outcomes.

The secondary outcome was the radiographic assessment.

In January 2021 the patients were called to confirm the vital status. The available subjects were evaluated in an outpatient visit and questioned about any complications that had occurred.

#### Surgical technique

NANOS<sup>®</sup> stem (sizes 2–6) was implanted in combination with a ceramic femoral head and insert (BIOLOX forte, Rotkreuz, Switzerland), and EP-FIT PLUS<sup>®</sup> (Smith and Nephew, Rotkreuz, Switzerland) acetabular cup.

Thirty minutes before incision, a single preoperative dose (2g) of cefazolin was used as antimicrobial prophylaxis.

All implantations were performed with the patient in the lateral position, using the Gibson-Moore posterolateral approach.

The insertion of the short external rotator muscles was sectioned and then reinserted at the end of the implantation.

The femoral neck resection was done with a straight cross-cut osteotomy, preserving maximum bone stock. After acetabular cup implantation, the femoral path was prepared by the opening rasp and then by the forming rasps that were inserted with a slightly curved motion. This was followed by finishing with the cancellous compactors.

Then the trial positioning took place and the range of motion and leg length were checked.

Finally, NANOS<sup>®</sup> stem, ceramic femoral head and ceramic insert were implanted. The wound was sutured.

#### Post-surgery routine

No intra-articular drainage was positioned after surgery; all patients wore graduated compression stockings postoperatively [31]. Mobilization and physiotherapy began the day after surgery; all patients were allowed to fully weight-bear with crutches, except for one patient who was allowed to protect weight-bearing for 15 days due to an intraoperative incomplete fracture. No antibiotic was administered post-surgery. All subjects 2 received low-molecular-weight Heparin (LMWHs) i once a day for 5 weeks postoperatively as antithrom-

#### **Clinical and radiographic evaluation**

botic prophylaxis.

Survivorship analysis was performed considering revision as the endpoint.

In outpatient visit the patients were clinically and radiographically evaluated by N.B. and G.T.G.. Any discordance was solved by consensus with a third senior author (G.M.)

The clinical examination consisted of the evaluation of the hip range of motion, leg-length discrepancy (LLD) which has been measured by the method "anterior superior iliac spine (ASIS) to the medial malleolus", with the patient lying on the examination table [32], presence of hip pain assessed with VAS scale, or any evocable audible noises of the hip as squeaking, clicking and grinding. Squeaking has been considered as a high-pitched audible sound from the hip; clicking as a "click" that occurs during hip movement or walking; grinding as "crepitus" during movement [33].

Two questionnaires were administered to each subject: the Hip disability and Osteoarthritis Outcome Score (HOOS) and the Short Form health survey (SF-12). They are both self-reported questionnaires.

The HOOS evaluates the assessment of the hip by analyzing 5 items: pain, symptoms, activities of daily living, sport and hip-related quality of life; the higher percentage value, the higher self-satisfaction [34, 35]. The SF-12 score evaluates physical and mental health; a lower score corresponds to a higher disability [36, 37].

The postoperative scores were then compared to the preoperative ones.

The radiographic evaluation was based on an AP X-ray of the pelvis in order to calculate hip socket inclination and anteversion, investigate presence of osteolysis, heterotopic ossifications and evaluate stem position.

The cup inclination was measured on standard X-ray as the angle between a line drawn along the opening of the acetabular component and a line joining the ischial tuberosities (Fig. 1a) while the anteversion was calculated according to Bachal's method (Fig. 1b) [38, 39].

Any areas of osteolysis were investigated according to the Gruen zones (Fig. 1c), and any heterotopic ossifications following the Brooker Classification System [40, 41].

Stem position was considered varus or valgus when the tip of the stem touched the medial or lateral cortex, respectively [26].

#### Results

Between March 2005 and January 2011, 67 patients underwent total hip arthroplasty using the NANOS<sup>®</sup> short-stem were recruited. Since 5 patients had bilateral arthroplasty, the total hips were 72 (32 left and 40 right hips).

Forty-three patients were males and 24 were females, with a mean age of 53 years (range 20-72 years). The mean follow-up was 13.3 years (10-16 years).

The diagnoses were primary osteoarthritis (82%), femoral head avascular necrosis (FHAN) (7%), post-traumatic osteoarthritis (11%) (Table 1).

The head size was 36 mm in 82% (n=59 THA), 32 mm in 14% (n=10 THA) and 28 mm in 4% of cases (n=3 THA). The medium size of the stem was 3 (range 2–6).

The size of acetabular cup was different between men and women: in the first group the 50 mm cup was used in 10 implants (14%), 52 mm in 14 (19%) THA), 56 mm in 17 (23%) and 58 mm in 5 (7%) THA). In the second group

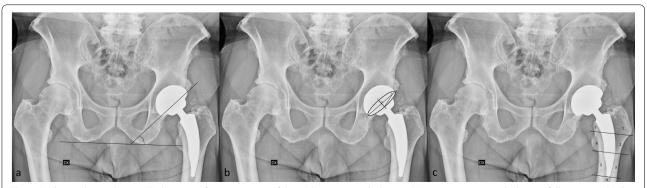

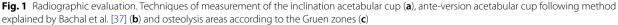

Table 1 Patient characteristics

Patients	67
THA	72
Patients with bilateral THA (%)	5 (7.5%)
Men	43
Women	24
Age (y), mean $\pm$ SD	$53 \pm 20$
Ethiologies	
Primary osteoarthritis (%)	82%
FHAN (%)	7%
Post-traumatic osteoarthritis (%)	11%
Complications	
Asepting loosening	1
Infection	1
Periprosthetic fracture	1
Intraoperative fracture	1
Dislocation	1

Abbreviations: THA total hip arthroplasty, FHAN Femoral head avascular necrosis

48 mm cup was implanted in 13 hips (19%), 50 mm in 7 (10%), and 46 mm in 6 (8%).

Six patients were lost to follow-up as four of them died and 2 did not answer the phone and were excluded from the analysis.

Among the remaining 61 patients (66 hips), 5 (7.6%) implants had complications; 3 of these underwent revision, because of an aseptic loosening after 12 years (1.5%), an infection identified within 5 months (1.5%), a periprosthetic fracture 2 years after surgery (1.5%). They were included in the complication rate and in the stem survivorship rate but not considered in clinical and radiographic evaluation (Fig. 2).

The other complications were an intraoperative incomplete fracture (1.4%) of the calcar region of the femur that was synthesized with a circle band without implant sequelae and a dislocation occurred 2 months after surgery (1.4%) treated without surgery and then both were included in the outpatient evaluation.

Overall, the stem survivorship was 95.5%.

Finally, 58 patients were evaluated in an outpatient visit and questioned about any complications that had occurred after surgery. Five of them had bilateral prostheses, so a total of 63 cementless SHAa were evaluated clinically and radiographically.

#### **Clinical results**

On clinical observation, leg-length discrepancy after surgery was reported in two patients (3.4%), but none of these exceeded 15mm or was painful and 1 squeaking hip was found (1.6%). The range of motion (ROM) for extension/flexion, internal rotation/external rotation were restored at follow-up, none of the patients had a Trendelenburg gait or reported severe or disabling pain, as shown by the score of the visual analog scale (VAS).

A clinical and functional improvement was observed by HOOS and SF12 scores. We analyzed the Hip disability and Osteoarthritis Outcome Score (HOOS) and the Short Form Survey (SF-12) comparing the data before surgery (extrapolated from medical records) and after surgery. The mean HOOS score increased from  $32.25 \pm 14.07\%$  preoperatively to  $91.91 \pm 9.13\%$  at the final follow-up, with an increase of 60 percentage points. In addition, each subcategory of the HOOS questionnaire showed an improvement at follow-up, as demonstrated by preoperative and postoperative mean value (expressed in percentage points) and their relative difference ( $\Delta$ ):

 $32.94 \pm 15.69\%$  and  $89.68 \pm 12.14\%$  for the S-section (Symptoms & Stiffness) ( $\Delta = 56.74$  points);

 $33.25 \pm 18.80\%$  and  $94.37 \pm 7.28\%$  for the P-section (Pain) ( $\Delta = 61.12$  points);

 $33.29 \pm 14.45\%$  and  $80.16 \pm 8.19\%$  for the A-section (Function, daily living) ( $\Delta = 46.87$  points);

 $22.04 \pm 17.95\%$  and  $85.17 \pm 13.65\%$  for the SP-section (Function, sports and recreational activities) ( $\Delta$ =62.77 points);

and, finally,  $19.94 \pm 16.51\%$  and  $74.42 \pm 19.03\%$  for the Q-section (Quality of life) ( $\Delta = 54.48$  points).

An important increase was also achieved in SF12 questionnaire, starting from a score of  $28.57 \pm 9.93$  to  $47.09\% \pm 5.96$  for the PCS (Physical Score) section ( $\Delta = 18.07$ ) and  $36.08 \pm 9.14\%$  to  $54.15 \pm 8.52\%$  for MCS (Mental Score) section ( $\Delta = 18.52$ ) (Table 2 & Fig. 3.)

#### **Radiological results**

On radiographs a total of 63 hips were assessed; the mean acetabular inclination was  $45^{\circ}$  (range  $38^{\circ}$ -  $55^{\circ}$ ) and the mean value of the ante-version angle was  $12^{\circ}$  (range  $15^{\circ} \pm 10^{\circ}$ ) (Fig. 4).

Three osteolysis were identified in zone 1 e one in zone 7 according to Gruen zone.

Heterotopic ossifications occurred in 10 hips (15%): 4 (6%) were classified as Brooker I, 4 (6%) as Brooker II, and 2 (3%) as Brooker III. Neutral stem positioning was achieved in 58 hips (92%) and 5 stems (8%) were valgus.

#### Discussion

Our retrospective study showed interesting results concerning the NANOS neck preserving stems outcomes, at a minimum of 10 years of follow-up.

As the incidence of THA in young patients has increased, several short stem implants have been introduced to achieve minimally invasive surgery, faster

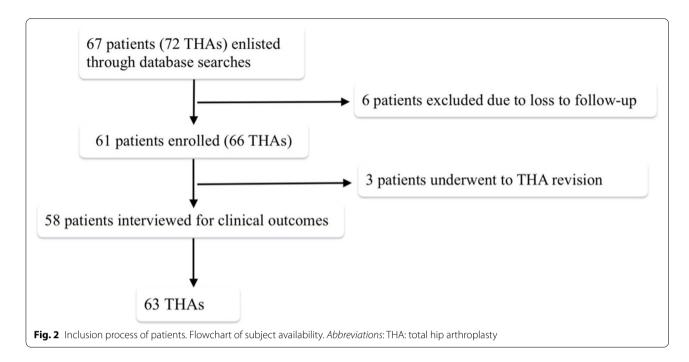

rehabilitation and bone stoke sparing [1, 8, 11]. Preservation of proximal femoral bone is critical considering that the lower the average age, the greater the risk of revision. According to Bieger et al., the preservation of the bone stock should potentially reduce stress shielding and bone resorption thanks to better load distribution [42]. SHAs were introduced during the last decades so there are only few mid- and long-terms studies. To the authors' knowledge, the current is the longest follow-up study of patients receiving the same single short-stem implants.

Our study showed good to excellent clinical results at a minimum of 10-years follow-up. Both HOOS and SF12 showed a significant improvement from preoperative to the last follow-up. No tight pain was identified, confirming a lower incidence of this symptom in SHAs than in conventional THAs as shown by Banerjee et al. [43]. One patient declared an occasional noisy sound from his hip replacement that we detected as a squeaking sound. Similar clinical results at 5.6 years of follow-up were reported by Capone et al., revealing NANOS<sup>®</sup> stem implant as a safe option even in osteonecrosis of the femoral head, for which traditional THA has resulted in worse outcomes than other indications [26]. The complication rate was 7.6% and the revision rate was 4.5% because of an aseptic loosening, an infection and a periprosthetic fracture due to trauma; one patient had a dislocation treated with closed reduction and one patient had an intraoperative fracture that was solved with a cerclage without any sequelae. According to the literature, the number of complications is comparable with those of conventional stems [44]. We observed a 95.5% stem survivorship. Other studies published higher survivorship rates for Nanos

Table 2	Clinical scores	

	Subcategories	Preoperative	Follow-up at 10–16 years	Δ (points)
HOOS total score (0–100)		32.25% (o=14.07)	91.91% (o=9.13)	59.66
	S (Symptoms & Stiffness)	32.94% (σ=15.69)	$89.68\% (\sigma = 12.14)$	56.74
	P (Pain)	33.25% (σ=18.80)	94.37% ( $\sigma$ = 7.28)	61.12
	A (Function, daily living)	33.29% (o=14.45)	80.16% (o = 8.19)	46.87
	SP (Function, sports and recrea- tional activities)	22.04% ( $\sigma$ = 17.95)	85.17% (σ=13.65)	62.77
	Q (Quality of life)	19.94% (σ=16.51)	74.42% (o=19.03)	54.48
SF12 PCS score		36.08% (o=9.14)	54.15% ( $\sigma = 8.52$ )	18.07
SF12 MCS score		28.57% ( $\sigma$ = 9.93)	$47.09\% (\sigma = 5.96)$	18.52

Clinical outcome of patients treated with the Nanos total hip implant, assessed through Hip disability and Osteoarthritis Outcome Score (HOOS) and Short Form Survey (SF-12) Abbreviations: HOOS Hip Disability and Osteoarthritis Outcome, SF12 Short Form Survey, PCS Physical score, MCS Mental score, standard deviation

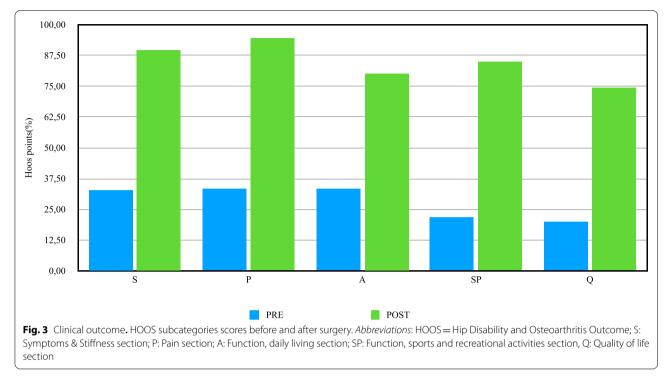

stems; no stem revisions were reported by Capone et al. and Ettinger et al. and only 2 (1.9%) revisions were identified by Budde et al. in their cohort after 24 months [23, 26, 27]. Although our results show lower survivorship rates, they are concerning a longer follow-up; in comparison with other short-stems and standard implants, similar survival rates are reported in the literature [45].

It is increasingly accepted that preserving bone stock is essential in case of revision surgery and should potentially reduce complications such as loosening of the stem or periprosthetic fracture due to less bone resorption [46]. Furthermore, short-stem implants have proven to be a safe and efficient procedure that has demonstrated good primary stability and osteointegration and therefore a low risk of aseptic loosening despite their smaller surface area and implant-bone interface [12, 28, 47, 48]. On the other hand, the surgical technique requires precision and experience to avoid misalignment, incorrect sizing of the stems and intraoperative fracture and is related with a steep learning curve [30–43]. In this regard, our case series supports it since all the implants were performed by the same surgeon. This represents one of the strengths of the study, as well as the longterm follow-up. Since the average follow-up over 10years, the current study represents a strong value in supporting short-stem hip arthroplasty, mainly in young patients.

#### Limits of the study

The major limitation of this study is that it is a retrospective analysis so there is a lack of information on any comorbidities or preoperative clinical conditions of the patients that may have influenced the post-surgery period and therefore the

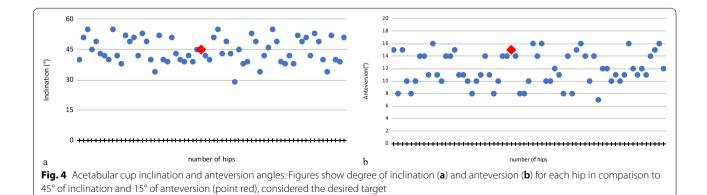

parameters analyzed. Another limitation is the low sample of patients; six subjects were lost at follow-up, so the survivorship rate and complication rate could be different than those reported. Lastly, since the aim of the current study was to describe the outcomes of the analyzed subjects, there is no comparison with a control group. We consider a comparison with conventional stems should be a focus for future studies.

#### Conclusions

This study shows that NANOS<sup>®</sup> short stem prostheses result in good clinical and radiological outcomes after 10-year minimum follow-up. Our results confirm the ones previously reported in shorter follow-up studies. We observed a high rate of stem survivorship and a low complication rate according to the literature, as well as high patient satisfaction. Despite the limits of the study, the results are promising and demonstrate that NANOS<sup>®</sup> neck-preserving prostheses represent a valid alternative to standard implants, mainly in young patients. Further prospective studies are needed with a larger sample to obtain ever more complete information.

#### Abbreviations

SHA: Short-stem Hip Arthroplasty; THA: Total Hip Arthroplasty; HOOS: Hip disability and Osteoarthritis Outcome scores; SF12: Short Form Survey; LMWH: Low-molecular-weight Heparin; LLD: Leg-length discrepancy; ASIS: Anterior superior iliac spine; ROM: Range of motion; VAS: Visual analog scale; FHAN: Femoral head avascular necrosis.

#### Acknowledgements

Not applicable.

#### About this supplement

This article has been published as part of BMC Musculoskeletal Disorders Volume 22 Supplement 2 2021: All about the hip. The full contents of the supplement are available at https://bmcmusculoskeletdisord.biomedcentral.com/ articles/supplements/volume-22-supplement-2.

#### Authors' contributions

VDS created the study design and performed the text revision; NB collected the data and wrote the text; MB performed bibliographic research and wrote the text; GTG performed data collection and created and processed the figures; MRM and AC reviewed the literature; GM.ba was corresponding Author, revised and formatted the text; GM.ro collected the data and revised the text. All authors have read and approved the final manuscript.

#### Funding

Publication costs are funded by research fund of Orthopedic and Traumatology School of Università Cattolica del Sacro Cuore – Roma. The funders did not play any role in the design of the study, the collection, analysis, and interpretation of data, or in writing of the manuscript.

#### Availability of data and materials

The datasets used and/or analyzed during the current study are available from the corresponding author on reasonable request.

#### Declarations

#### Ethics approval and consent to participate

All procedures performed were in accordance with the 1964 Helsinki declaration and its later amendments. Informed written consent was obtained from all individual participants included in the study. Orthopedic school council provides authorization for this study.

#### **Consent for publication**

Not applicable.

#### **Competing interests**

The authors declare no potential conflict of interest.

#### Author details

<sup>1</sup>Department of Orthopaedics, Mater Olbia Hospital, Olbia, Italy. <sup>2</sup>Università Cattolica del Sacro Cuore, Rome, Italy. <sup>3</sup>Department of Orthopaedics, Fondazione Policlinico Universitario A. Gemelli IRCSS, Università Cattolica del Sacro Cuore, Largo A. Gemelli 8, 00168 Rome, RM, Italy.

# Received: 9 December 2021 Accepted: 10 December 2021 Published: 10 January 2022

#### References

- 1. American Joint Replacement Registry (AJRR): 2019 Annual Report.
- Rometsch E, Bos PK, Koeas BW. Survival of short hip stems with a "modern", trochanter-sparing design - a systematic literature review. Hip Int. 2012;22:344–54.
- Santaguida PL, Hawker GA, Hudak PL, Glazier R, Mahomed NN, Kreder HJ, et al. Patient characteristics affecting the prognosis of total hip and knee joint arthroplasty: a systematic review. Can J Surg. 2008;51:428–36.
- D'Adamio S, Maccauro G, Malerba G, Piconi C. Ceramic roles in aseptic loosening: in vivo macro- and microscopic histological evaluation. Key Eng Mater. 2017;758:228–33.
- Piconi C, Maccauro G, Muratori F, Brach Del Prever E. Alumina and zirconia ceramics in joint replacements. J Appl Biomater Biomech Jan-Apr. 2003;1:19–32.
- Maccauro G, Bianchino G, Sangiorgi S, Magnani G, Marotta D, Manicone PF, et al. Development of a new zirconia-toughened alumina: promising mechanical properties and absence of in vitro carcinogenicity. Int J Immunopathol Pharmacol. 2009;22:773–9.
- Maurer SG, MD, Baitner AC, Di Cesare PE. Reconstruction of the failed femoral component and proximal femoral bone loss in revision hip surgery. J Am Acad Orthop Surg. 2000;8:354–63.
- Gómez-García F, Fernández-Fairen M, Espinosa-Mendoza RL. A proposal for the study of cementless short-stem hip prostheses. Acta Ortopédica Mexicana. 2016;30:204–15.
- Berger RA. Total hip arthroplasty using the minimally invasive two-incision approach. Clin Orthop Relat Res. 2003;417:232–41. https://doi.org/ 10.1097/01.blo.0000096828.67494.95.
- Bertin KC, Röttinger H. Anterolateral mini-incision hip replacement surgery: a modified Watson-Jones approach. Clin Orthop Relat Res. 2004;429:248–55.
- Yan SG, Weber P, Steinbrück A, Hua X, Jansson V, Schmidutz F. Periprosthetic bone remodelling of short-stem total hip arthroplasty: a systematic review. Int Orthop. 2018;42:2077–86. https://doi.org/10.1007/ s00264-017-3691-z.
- Budde S, Seehaus F, Schwarze M, Hurschler C, Floerkemeier T, Windhagen H, et al. Analysis of migration of the Nanos<sup>®</sup> short-stem hip implant within two years after surgery. Int Orthop. 2016;40:1607–14. https://doi. org/10.1007/s00264-015-2999-9.
- Falez F, Casella F, Panegrossi G, Favetti F, Barresi C. Perspectives on metaphyseal conservative stems. J Orthop Traumatol. 2008;9:49–54.
- Schmidutz F, Grote S, Pietschmann M, Weber P, Mazoochian F, Fottner A, et al. Sports activity after short-stem hip arthroplasty. Am J Sports Med. 2012;40:425–32. https://doi.org/10.1177/0363546511424386.
- Jerosch J. Is shorter really better? : Philosophy of short stem prosthesis designs. Orthopade. 2011;40:1075–83. https://doi.org/10.1007/ s00132-011-1848-9.
- 16. Stukenborg-Colsman C. Femoral neck prostheses. Orthopade. 2007;36:347–52. https://doi.org/10.1007/s00132-007-1070-y.
- Gulow J, Scholz R, Freiherr von Salis-Soglio G. Short-stemmed endoprostheses in total hip arthroplasty. Orthopade. 2007;36:353–9. https://doi. org/10.1007/s00132-007-1071-x.

- Jerosch J. Differences between short stem prostheses. Orthopade. 2014;43:783–95. https://doi.org/10.1007/s00132-014-2308-0.
- Khanuja HS, Banerjee S, Jain D, Pivec R, Mont MA. Short bone conserving stems in cementless hip arthroplasty. J Bone Joint Surg Am. 2014;96:1742–52.
- 20. Falez F, Casella F, Papalia M. Current concepts, classification, and results in short stem hip arthroplasty. Orthopedics. 2015;38(Suppl):S6–13.
- Thorey F, Hoefer C, Abdi-Tabari N, Lerch M, Budde S, Windhagen H. Clinical results of the metha short hip stem: a perspective for younger patients? Orthop Rev (Pavia). 2013;5:e34. https://doi.org/10.4081/or.2013. e34.
- 22. Floerkemeier T, Tscheuschner N, Calliess T, Ezechieli M, Floerkemeier S, Budde S, et al. Cementless short stem hip arthroplasty METHA® as an encouraging option in adults with osteonecrosis of the femoral head. Arch Orthop Trauma Surg. 2012;132:1125–31. https://doi.org/10.1007/s00402-012-1524-5.
- Ettinger M, Ettinger P, Lerch M, Radtke K, Budde S, Ezechieli M, et al. The NANOS short stem in total hip arthroplasty: a mid term follow-up. Hip Int. 2011;21:583–6.
- 24. Huo SC, Wang F, Dong LJ, Wei W, Zeng JQ, Huang HX, et al. Short-stem prostheses in primary total hip arthroplasty: a meta-analysis of rand-omized controlled trials. Medicine (Baltimore). 2016;95:e5215.
- Liang HD, Yang WY, Pan JK, Huang HT, Luo MH, Zeng LF, et al. Are short stem prostheses superior to conventional stem prostheses in primary total hip arthroplasty? BMJ Open. 2018;8:e021649.
- Capone A, Bienati F, Torchia S, Podda D, Marongiu G. Short stem total hip arthroplasty for osteonecrosis of the femoral head in patients 60 years or younger: a 3- to 10-year follow-up study. BMC Musculoskelet Disord. 2017;18:301. https://doi.org/10.1186/s12891-017-1662-6.
- Budde S, Schwarze M, Floerkemeier T, Plagge J, Wirries N, Windhagen H, et al. Clinical and radiographic outcomes with the Nanos<sup>™</sup> short-stem hip implant at 24 months: a prospective, single-center study. J Orthop. 2020;20:326–31. https://doi.org/10.1016/j.jor.2020.06.007.
- Kaipel M, Grabowiecki P, Sinz K, Farr S, Sinz G. Migration characteristics and early clinical results of the NANOS<sup>®</sup> short-stem hip arthroplasty. Wien Klin Wochenschr. 2015;127:375–8. https://doi.org/10.1007/ s00508-015-0756-0.
- Smith & Nephew, Surgical Instructions NANOS<sup>™</sup> femoral neck prosthesis.
- Castelli CC, Rizzi L. Short stems in total hip replacement: current status and future. Hip Int. 2014;24(Suppl):S25–8.
- Basilico M, Vitiello R, Liuzza F, Minutillo F, Ruberto P, Matrangolo M, et al. Efficacy of postoperative drainage in total knee arthroplasty: Review of the literature. Orthop Rev (Pavia). 2020;12:8663.
- Woerman AL, Binder-Macleod SA. Leg length discrepancy assessment: accuracy and precision in five clinical methods of evaluation. JOSPT. 1984;5:230–9.
- Walter WL, Jenabzdadeh AR, Reinhardt C. Practical guide for handling noises in hard-on-hard bearings. Berlin Heidelberg: Springer-Verlag; 2015.
- Nilsdotter AK, Lohmander LS, Klässbo M, Roos EM. Hip disability and osteoarthritis outcome score (HOOS)--validity and responsiveness in total hip replacement. BMC Musculoskelet Disord. 2003;4:10.
- Torre M, Luzi I, Mirabella F, Del Manso M, Zanoli G, Tucci G, et al. Crosscultural adaptation and validation of the Italian version of the hip disability and osteoarthritis outcome score (HOOS). Health Qual Life Outcomes. 2018;16:115. https://doi.org/10.1186/s12955-018-0935-6.
- 36. Ware J. SF-36 health survey update. Spine. 2000;25:3130-9.
- Ware J Jr, Kosinski M, Keller SD. A 12-item short-form health survey: construction of scales and preliminary tests of reliability and validity. Med Care. 1996;34:220–33.
- Woo RY, Morrey BF. Dislocations after total hip arthroplasty. J Bone Joint Surg Am. 1982;64-A:1295–306.
- Bachhal V, Jindal N, Saini G, Sament R, Kumar V, Chouhan D, et al. A new method of measuring acetabular cup anteversion on simulated radiographs. Int Orthop. 2012;36:1813–8.
- Gruen TA, McNeice GM, Amstutz HC. "modes of failure" of cemented stem-type femoral components: a radiographic analysis of loosening. Clin Orthop Relat Res. 1979;141:17–27.
- Brooker AF, Bowerman JW, Robinson RA, Riley LH Jr. Ectopic ossification following total hip replacement. Incidence and a method of classification. J Bone Joint Surg Am. 1973;55:1629–32.

- 42. Bieger R, Ignatius A, Decking R, Claes L, Reichel H, Dürselen L. Primary stability and strain distribution of cementless hip stems as a function of implant design. Clin Biomech (Bristol, Avon). 2012;27:158–64.
- Banerjee S, Pivec R, Issa K, Harwin SF, Mont MA, Khanuja HS. Outcomes of short stems in total hip arthroplasty. Orthopedics. 2013;36:700–7.
- Beaupre LA, Manolescu A, Johnston DWC. A randomized trial of ceramicon-ceramic bearing versus ceramic-on-crossfire-polyethylene bearing in total hip arthroplasty: five-year outcomes. J Arthroplast. 2013;28:485–9.
- Giardina F, Castagnini F, Stea S, Bordini B, Montalti M, Toni A. Stems versus conventional stems in Cementless Total hip arthroplasty: a long-term registry study. J Arthroplast. 2018;33:1794–9.
- Patel RM, Stulberg SD. The rationale for short Uncemented stems in Total hip arthroplasty. Orthop Clin N Am. 2014;45:19–31.
- Nahas S, Patel A, Blucher N, Vedi V. Independent assessment and outcomes of 196 short-tapered stems short-term follow-up and review of the literature. J Orthop Surg. 2018;26:1–6.
- Reimeringer M, Nuno N, Desmarais-Trepanier C, Lavigne M, Vendittoli PA. The influence of uncemented femoral stem length and design on its primary stability: a finite element analysis. Comput Methods Biomed Eng. 2013;16:1221–31.

#### **Publisher's Note**

Springer Nature remains neutral with regard to jurisdictional claims in published maps and institutional affiliations.

#### Ready to submit your research? Choose BMC and benefit from:

- fast, convenient online submission
- thorough peer review by experienced researchers in your field
- rapid publication on acceptance
- support for research data, including large and complex data types
- gold Open Access which fosters wider collaboration and increased citations
- maximum visibility for your research: over 100M website views per year

#### At BMC, research is always in progress.

Learn more biomedcentral.com/submissions

