CASE REPORT

Minimally displaced unilateral facet fracture of cervical spine can lead to spinal cord injury: a report of two cases

Satoshi Maki^{*}®, Mitsuhiro Kitamura, Takeo Furuya, Takuya Miyamoto, Sho Okimatsu, Yasuhiro Shiga,

Satoshi Maki 💿, Mitsuhiro Kitamura, Takeo Furuya, Takuya Miyamoto, Sho Okimatsu, Yasuhiro Shiga Kazuhide Inage, Sumihisa Orita, Yawara Eguchi and Seiji Ohtori

Abstract

Background: According to most of the commonly used classification systems for subaxial spine injuries, unilateral and minimally displaced facet fractures without any sign of a spinal cord injury would be directed to non-operative management. However, the failure rate of non-operative treatment varies from 20 to 80%, and no consensus exists with regard to predictors of failure after non-operative management.

Case presentation: Case 1 is a patient with a unilateral facet fracture. The patient had only numbness in the right C6 dermatome but failed non-operative treatment, which resulted in severe spinal cord injury. Case 2 is a patient who had a similar injury pattern as case 1 but presented with immediate instability and underwent fusion surgery. Both patients had a minimally displaced unilateral facet fracture accompanied by disc injury and blunt vertebral artery injury, which are possible signs indicating significant instability.

Conclusions: This is the first report of an isolated unilateral facet fracture that resulted in catastrophic spinal cord injury. These two cases illustrate that an isolated minimally displaced unilateral facet fracture with disc injury and vertebral artery injury were associated with significant instability that can lead to spinal cord injury.

Keywords: Unilateral minimally displaced facet fractures, Spinal injury, Spinal cord injury, Vertebral artery injury

Background

Isolated minimally displaced facet fractures occur in 5% of all traumatic cervical spine injuries [1]. According to most of the commonly used classification systems for subaxial spine injuries [2, 3], unilateral and minimally displaced facet fractures without any sign of a spinal cord injury would be directed to non-operative management. However, the failure rate of non-operative treatment varies from 20 to 80%, and no consensus exists

with regard to predictors of failure after non-operative management [4–6]. The first patient with an unilateral facet fracture had only numbness in the right C6 dermatome but failed non-operative treatment, resulting in severe spinal cord injury. The second patient presented with a similar injury pattern as the first one. Both involved an unilateral facet fracture, disc injury and blunt vertebral artery injury (VAI), which are possible signs indicating significant instability. However, the second pa-

licence and your intended use is not permitted by statutory regulation or exceeds the permitted use, you will need to obtain permission directly from the copyright holder. To view a copy of this licence, visit http://creativecommons.org/licenses/by/4.0/. The Creative Commons Public Domain Dedication waiver (http://creativecommons.org/publicdomain/zero/1.0/) applies to the

data made available in this article, unless otherwise stated in a credit line to the data.

* Correspondence: satoshimaki@gmail.com

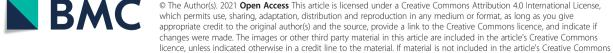





Department of Orthopaedic Surgery, Chiba University Graduate School of Medicine, 1-8-1 Inohana, Chuou-Ku, Chiba 260-8670, Japan

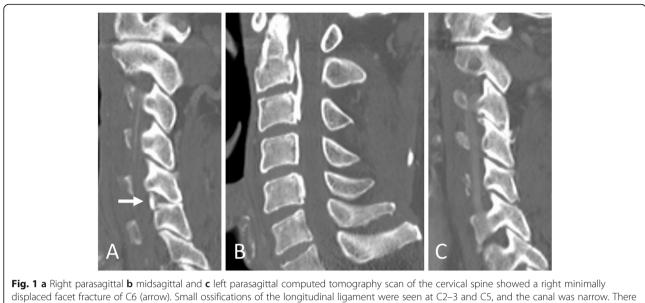

were no signs of subluxation of the left facet joint or disc widening in these images

tient presented with central cord syndrome and obvious instability immediately after injury and underwent surgical stabilization. To the best of our knowledge, this is the first report in which non-operative treatment of unilateral, minimally displaced facet fracture resulted in catastrophic spinal cord injury.

Case presentation

Case 1

An 81-year-old Asian man who was hit by a car while riding on a bike was transferred to our emergency room. He had no neurological symptoms except numbness in the right C6 dermatome area. Computed tomography (CT) of his cervical spine showed a right minimally displaced facet fracture of C6. The fracture fragment size was 6 mm, involving 25% of the height of the intact lateral mass (Fig. 1). CT angiography (CTA) at initial survey revealed a right blunt VAI, which was overlooked at initial admission (Fig. 2). CTA was used because it is integrated into a whole-body CT protocol for patients with high energy or multiple traumas. His blood data showed no abnormal findings of coagulation or platelet count. The fracture fragment was small, and the fracture was considered stable and the patient was treated with a Philadelphia collar and discharged four days after admission. We ordered magnetic resonance imaging (MRI); however, the patient could not undergo MRI during his first hospital stay. In addition to the MRI reservation being full, an MRI was deemed less urgent as he had no motor deficit. A visit to the outpatient department, including an MRI, was scheduled nine days after injury.

However, 9 days after the injury, he developed quadriplegia gradually and was re-admitted to the hospital. He presented with complete paralysis of the lower extremity and bilateral motor weakness of the upper extremity including the elbow flexors and extensors, wrist extensors, and the finger abductors and flexors. Muscular power was graded as 0/5 to 4/5 by manual muscle testing (MMT). His neurological level of injury (NLI) was C4, and American Spinal Injury Association (ASIA) Impairment Scale was A. MRI at re-admission showed a disc injury at C5/6 with spinal cord compression from a posterior epidural mass accompanied by intramedullary signal intensity changes at the same level (Fig. 3). Immediately after admission we surgically performed a midsplitting laminoplasty with instrumented fusion of C5-6 using lateral mass screws (Fig. 4). At surgery, fibrous scar tissue compressing the posterior aspect of the cord was observed and removed. We consulted a neurosurgeon about the blunt VAI, and the patient underwent endovascular stenting. At four months after surgery motor function in his upper extremities had improved and he was able to eat by himself using an assistive device but motor loss persisted in both of his legs.

Case 2

A 74-year-old Asian female who fell off a chair and hit her head was transferred to our emergency room. Upon arrival at our hospital, she had motor weakness of the left elbow flexors and extensors, wrist extensors, and both finger abductors. Muscular power was graded as 3/5 to 4/5 by MMT. There

Fig. 2 Coronal image of computed tomography angiography revealed a right blunt vertebral artery injury (arrows)

was no lower extremity weakness, indicating that she had central cord syndrome. Computed tomography of her cervical spine showed signs of instability, including a widening of the right C4/5 facet joint space, left facet fracture of C4/5 and anterior subluxation of C4 (Fig. 5). The fracture fragment size was 6 mm and involved 25% of the height of the intact lateral mass. An MRI showed an intramedullary signal change of the spinal cord with disc injury at the C4/5 level (Fig. 6). Preoperative CT angiography revealed a left blunt VAI (Fig. 7). We consulted a neurosurgeon, and the patient underwent endovascular stenting. After endovascular therapy, we performed combined anterior-posterior fusion surgery with a cage and lateral mass screws bilaterally at the C4-5 level (Fig. 8). For this case we used a combined anterior-posterior approach to avoid disc collapse and kyphosis. Generally, an anterior or posterior only approach yields favorable outcomes for this type of injury [4-8]. The patient presented numbness of her left arm but no motor weakness two years after surgery.

Discussion and conclusion

A minimally displaced unilateral facet fracture can result in severe neurological compromise. From our experience with two cases, both disc injury and VAI are considered possible indicators for significant instability.

Our first patient was the first to be reported who developed quadriplegia a few days after injury during non-operative treatment of the unilateral facet fracture. Based on a previous study, failure of non-operative treatment dictated surgery to prevent listhesis progression or worsening of radiculopathy [4-6]. In that study, no patients were found to have

Fig. 3 Magnetic resonance imaging using a sagital short T1 inversion recovery (STR) sequence and b axial T2 weighted image at C5/6 at readmission shows disc injury and spinal cord compression by a posterior epidural mass accompanied by an intramedullary signal intensity change at this level. Preventebral softtissue edema, injury of the interspinous ligament, and a narrowed canal also are evident. There is no flow void in right vertebral atery on axial T2 weighted image, suggesting vertebral atery injury.

В

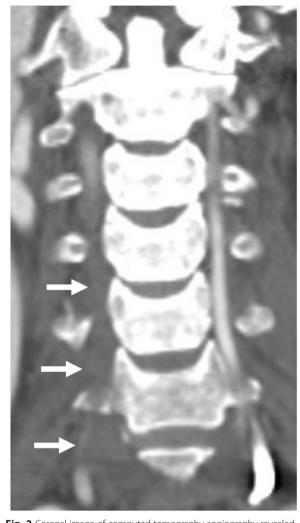

Fig. 4 Postoperative lateral radiograph of the cervical spine. Lateral mass screws were inserted into C5 and C6 bilaterally. A coil for the vertebral artery injury at C6/7 also can be observed

new-onset myelopathy or catastrophic spinal cord related symptoms at the follow-up. Most of the patients in the prior studies initially were treated non-operatively, and 2 to 14 weeks later treated surgically if needed [4].

Several studies sought to define predictors of instability or failure of non-operative treatment in isolated cervical spine facet fractures. Van Eck et al. defined risk factors as the presence of radiculopathy at the time of presentation, a higher body mass index, increased Injury Severity Score (ISS), greater initial fracture displacement, and more than 2 mm of listhesis. Spector et al. found that patients with fractures involving more than 40% of the height of the intact lateral mass or an absolute height of more than 1 cm are at increased risk for failure of nonoperative treatment [6]. Aarabi et al. could not find any correlation between instability and any of the predictors, including conventional demographic, clinical, imaging, or injury severity variables, morphology classifications, or instability checklists [5]. Most studies on this topic have used a study design in which the outcomes of nonoperative treatment were compared to operative treatment. This design leads to a high degree of selection bias. Among proposed risk factors, our first patient only had radiculopathy at his initial presentation. Risk factors were not applicable to our second patient because she presented with central cord syndrome immediately after injury, although she had a similar spinal injury pattern as the first patient.

Halliday et al. recommended selecting surgical treatment based on the presence of a subluxation and the

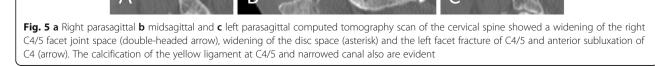

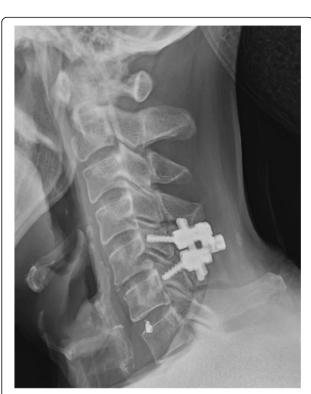

Fig. 6 Computed tomography angiography in the coronal plane revealed a left blunt vertebral artery injury (arrows)

integrity of the ligamentous structures [9]. Following MRI evaluation, the anatomical integrity of the anterior and posterior longitudinal ligaments, the facet capsule, and the interspinous ligament were analyzed. They concluded that surgical intervention was indicated if 3 of 4 ligaments were damaged after trauma. A biomechanical study also showed that partial injury to the intervertebral disc resulted in a significant increase in angular displacement [10] whereas superior articular facet fractures alone involving 40% of the lateral mass did not necessarily result in intervertebral instability. CT was the mainstay in diagnosis and decision-making in most prior studies for this type of fracture, and MRI was used in only a limited number of patients. However, we recommend that patients should undergo MRI to assess anterior soft tissue injury if there is any evidence of bone injury even without neurologic deficit because of higher sensitivity of MRI for detection of acute soft tissue injury compared to CT [11]. Dynamic flexion/extension radiographs might allow an imaging evaluation for this patient population. However, dynamic flexion/extension radiographs remain a level 3 recommendation in the guidelines for the management of acute cervical spine and spinal cord injuries [12] because these radiographs tend to fail to identify the ligamentous injuries identified on MRI [13, 14].

VAI associated with cervical spine injury is a marker for more severely injured patients [15]. Facet fractures without dislocation account for only 6% of the VAIs associated with a cervical spine injury [16]. Higher energy injury mechanisms may result in fracture dislocation accompanied by VAI [16]. Facet fracture without dislocation has been reported to be relatively stable and to yield favorable outcomes when compared to other types of cervical spine fracture. Facet fracture without dislocation is the result of hyperextension, lateral compression, and rotation of the cervical spine, and has been classified by Allen et al. as a "compression-extension Stage 1" fracture [7, 8, 17].

This is the first report of an isolated unilateral facet fracture that resulted in catastrophic spinal cord injury. These two cases illustrate that an isolated minimally displaced unilateral facet fracture with disc injury and VAI were associated with significant instability that can lead to spinal cord

Fig. 7 Magnetic resonance imaging using sagittal short T1 inversion recovery (STIR) sequence showed an intramedullary signal change at C4/5 with disc injury. Prevertebral soft-tissue edema and injury of the interspinous ligament, and narrowed canal also are evident

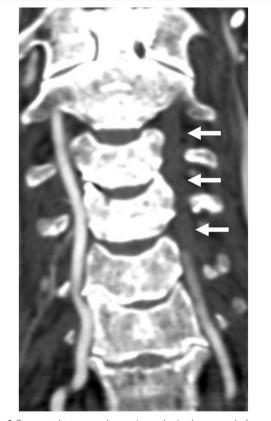

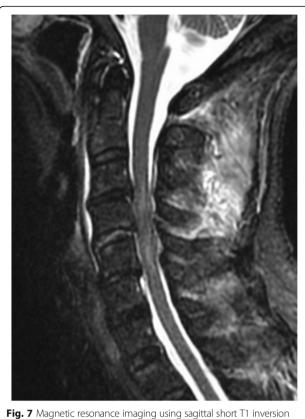

mass screws were inserted in C4 and C5 bilaterally. Coils for the vertebral artery injury at the C2 and C5 levels also can be seen

injury. Clinicians should be aware of disc injury and VAI as possible signs of intervertebral instability in patients with an isolated unilateral facet fracture.

Abbreviations

VAI: Vertebral artery injury; CT: Computed tomography; CTA: Computed tomography angiography; MRI: Magnetic resonance imaging; MMT: Manual muscle testing; NLI: Neurological level of injury; ASIA: American Spinal Injury Association; ISS: Injury Severity Score

Acknowledgements

Not applicable.

Authors' contributions

SM wrote the initial draft of this manuscript. MK, TF, TM, SO, YS, KI, SO, and YE assisted with drafting the manuscript and data collection. SO is responsible for the oversight of the report and editing the manuscript. All authors read and approved the final manuscript.

Funding

The authors received no specific grant for this research from any funding agency in the public, commercial or not-for-profit sectors.

Availability of data and materials

Data sharing is not applicable to this article as no datasets were generated or analyzed during the current study.

Ethics approval and consent to participate

Not applicable.

Consent for publication

Written informed consent was obtained from the patients for publication of this case report and any accompanying images.

Competing interests

The authors declare that they have no competing interests.

Received: 16 November 2020 Accepted: 27 January 2021 Published online: 11 February 2021

References

- 1. Beyer CA, Cabanela ME, Berguist TH. Unilateral facet dislocations and fracture-dislocations of the cervical spine. J Bone Joint Surg Br 1991;73:977-981. http://www.ncbi.nlm.nih.gov/pubmed/1955448. Accessed 23 Jan 2020.
- Vaccaro AR, Koerner JD, Radcliff KE, Oner FC, Reinhold M, Schnake KJ, et al. 2 AOSpine subaxial cervical spine injury classification system. Eur Spine J. 2016;25:2173-84.
- Vaccaro AR, Hulbert RJ, Patel AA, Fisher C, Dvorak M, Lehman RA, et al. The 3. subaxial cervical spine injury classification system: a novel approach to recognize the importance of morphology, neurology, and integrity of the disco-ligamentous complex. Spine (Phila Pa 1976). 2007;32:2365. https://doi. org/10.1097/BRS.0b013e3181557b92.
- van Eck CF, Fourman MS, Abtahi AM, Alarcon L, Donaldson WF, Lee JY. Risk 4. factors for failure of nonoperative treatment for unilateral cervical facet fractures. Asian Spine J. 2017;11:356-64.
- Aarabi B, Mirvis S, Shanmuganathan K, Vaccaro AR, Holmes CJ, Akhtar-Danesh N, et al. Comparative effectiveness of surgical versus nonoperative management of unilateral, nondisplaced, subaxial cervical spine facet fractures without evidence of spinal cord injury: clinical article. J Neurosurg Spine. 2014;20:270-7. https://doi.org/10.3171/2013.11.SPINE13733.
- Spector LR, Kim DH, Affonso J, Albert TJ, Hilibrand AS, Vaccaro AR. Use of 6. computed tomography to predict failure of nonoperative treatment of unilateral facet fractures of the cervical spine. Spine (Phila Pa 1976). 2006;31: 2827-35.
- 7. Lee SH, Sung JK. Unilateral lateral mass-facet fractures with rotational instability: new classification and a review of 39 cases treated conservatively and with single segment anterior fusion. J Trauma. 2009;66:758-67.
- Lifeso RM, Colucci MA. Anterior fusion for rotationally unstable cervical 8. spine fractures. Spine (Phila Pa 1976). 2000;25:2028-34.
- 9 Halliday AL, Henderson BR, Hart BL, Benzel EC. The Management of Unilateral Lateral Mass/Facet Fractures of the Subaxial Cervical Spine. Spine (Phila Pa 1976). 1997;22:2614-21. https://doi.org/10.1097/00007632-199711150-00007
- 10. Caravaggi P, Chen L, Uko L, Zorrilla A, Hauser S, Vives MJ. Kinematics of the Cervical Spine After Unilateral Facet Fracture. Spine (Phila Pa 1976). 2017;42: E1042-9. https://doi.org/10.1097/BRS.000000000002080.
- 11. Kumar Y, Hayashi D. Role of magnetic resonance imaging in acute spinal trauma: a pictorial review. BMC Musculoskelet Disord. 2016;17:1-11. https:// doi.org/10.1186/s12891-016-1169-6.
- 12. Walters BC, Hadley MN, Hurlbert RJ, Aarabi B, Dhall SS, Gelb DE, et al. Guidelines for the Management of Acute Cervical Spine and Spinal Cord Injuries. Neurosurgery. 2013;60 CN_suppl_1:82-91. doi:https://doi.org/10. 1227/01.neu.0000430319.32247.7f.
- 13. Duane TM, Cross J, Scarcella N, Wolfe LG, Mayglothling J, Aboutanos MB, et al. Flexion-extension cervical spine plain films compared with MRI in the diagnosis of ligamentous injury. Am Surg 2010;76:595-598. https://www. ncbi.nlm.nih.gov/pubmed/20583514. Accessed 10 May 2020.
- 14. Insko EK, Gracias VH, Gupta R, Goettler CE, Gaieski DF, Dalinka MK. Utility of flexion and extension radiographs of the cervical spine in the acute evaluation of blunt trauma. J Trauma Inj Infect Crit Care. 2002;53:426-9. https://doi.org/10.1097/00005373-200209000-00005.
- Lebl DR, Bono CM, Velmahos G, Metkar U, Nguyen J, Harris MB, et al. Spine (Phila Pa 1976), 2013;38:1352-61,
- 16. Gupta P, Kumar A, Gamangatti S. Mechanism and patterns of cervical spine fractures-dislocations in vertebral artery injury. J Craniovert Junct Spine. 2012;3:11-5. https://doi.org/10.4103/0974-8237.110118.
- 17. Allen BL, Ferguson RL, Lehmann TR, O'Brien RP, et al. Spine (Phila Pa 1976). 1982;7:1-27. https://doi.org/10.1097/00007632-198200710-00001.

Publisher's Note

Springer Nature remains neutral with regard to jurisdictional claims in published maps and institutional affiliations.

(2021) 22:168

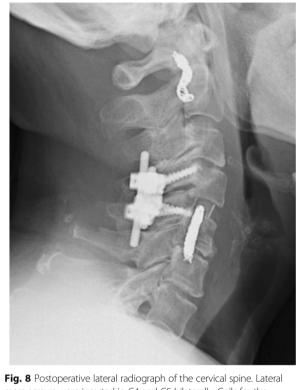

Maki et al. BMC Musculoskeletal Disorders