**Open Access** 



## Cut-off values of latent infection in patients with rapid migration following bipolar hip hemiarthroplasty

Takao Setoguchi<sup>1\*†</sup>, Hirotaka Kawakami<sup>2†</sup>, Yasuhiro Ishidou<sup>3</sup>, Hideki Kawamura<sup>4</sup>, Junichiro Nishi<sup>5</sup>, Takako Yoshioka<sup>6</sup>, Hironori Kakoi<sup>2</sup>, Satoshi Nagano<sup>2</sup>, Masahiro Yokouchi<sup>2</sup>, Akihide Tanimoto<sup>6</sup> and Setsuro Komiya<sup>2</sup>

### Abstract

**Background:** Although most patients achieve favorable results following bipolar hip hemiarthroplasty (BHA), some experience rapid migration of the prosthesis. We retrospectively reviewed 18 patients with BHA that necessitated revision.

**Methods:** We examined soft tissues obtained from periprosthetic lesions. In total, 18 patients with pain and acetabular migration of the BHA prosthesis were included. The patients were divided into a polymorphonuclear leukocyte (PMN)-positive (≥5 PMNs per high-power field [HPF]) and PMN-negative (<5 PMNs/HPF) group.

**Results:** Pathological findings showed that 11 patients were PMN-positive, which was indicative of infection. All patients in the PMN-positive group showed no polyethylene particles or foreign body giant cells, while all patients in the PMN-negative group showed polyethylene debris or foreign body giant cells (p < 0.001). BHA survival, C-reactive protein (CRP) levels, and the Japanese Orthopaedic Association (JOA) hip score were significantly different between the PMN-positive and PMN-negative group (p < 0.01). A BHA survival cut-off value of 3270 days was diagnostic for PMN positivity (sensitivity: 100 %; specificity: 100 %). The cut-off values for CRP and the JOA hip score were 0.43 mg/dl and 56 points, respectively. Four of 11 PMN-positive patients showed no clinical symptoms of infection (asymptomatic PMN-positive and PMN-negative and PMN-negative group (p < 0.05). A BHA survival cut-off of 3270 days was diagnostic for asymptomatic PMN-positive and PMN-negative group (p < 0.05). A BHA survival cut-off of 3270 days was diagnostic for asymptomatic PMN-positive and PMN-negative group (p < 0.05). A BHA survival cut-off of 3270 days was diagnostic for asymptomatic PMN positivity (sensitivity: 100 %; specificity: 100 %). The cut-off values for CRP and the JOA hip score structure of a symptomatic PMN positivity (sensitivity: 100 %; specificity: 100 %). The cut-off values for CRP and the JOA hip score were 0.43 mg/dl and 57 points, respectively.

**Conclusion:** Our findings suggest that some portion of rapid BHA prosthesis migration is caused by mild infection. Careful pathological examination should be performed to identify infection before removal of the BHA prosthesis in patients who develop migration within 9 years.

**Keywords:** Bipolar hip hemiarthroplasty (BHA), Migration, Radiographic evaluation, Periprosthetic joint infection, Cut-off value prosthesis survival, Polymorphonuclear leukocyte (PMN)

\* Correspondence: setoro@m2.kufm.kagoshima-u.ac.jp

<sup>1</sup>The Near-Future Locomotor Organ Medicine Creation Course (Kusunoki Kai), Graduate School of Medical and Dental Sciences, Kagoshima University, 8-35-1 Sakuragaoka, Kagoshima 890-8520, Japan

Full list of author information is available at the end of the article



© 2016 Setoguchi et al. **Open Access** This article is distributed under the terms of the Creative Commons Attribution 4.0 International License (http://creativecommons.org/licenses/by/4.0/), which permits unrestricted use, distribution, and reproduction in any medium, provided you give appropriate credit to the original author(s) and the source, provide a link to the Creative Commons license, and indicate if changes were made. The Creative Commons Public Domain Dedication waiver (http://creativecommons.org/publicdomain/zero/1.0/) applies to the data made available in this article, unless otherwise stated.

<sup>&</sup>lt;sup>†</sup>Equal contributors

### Background

Bipolar hip hemiarthroplasty (BHA) is currently the gold standard treatment for unstable femoral neck fractures and was introduced by Bateman in 1974 [1]. BHA was developed to reduce both wear on the acetabular cartilage and acetabular migration, both of which frequently occurred with unipolar prostheses of the Moore and Thompson type [2–4]. Although BHA has achieved moderately successful results, revision surgery is needed when the BHA prosthesis migrates [5–8].

Because the clinical symptoms of periprosthetic joint infection (PJI) are not always reliable, diagnosis relies on a combination of blood tests, culture, and histological examination [9]. It has been reported that accumulation of polymorphonuclear leukocytes (PMNs) in periprosthetic tissue is highly reliable evidence for PJI [10]. We performed histopathological examinations and found  $\geq$ 5 PMNs per high-power field (HPF) in the periprosthetic tissues from 11 of 18 patients who underwent BHA revisions due to acetabular migration of the prosthesis. The patients were divided into a PMN-positive and PMN-negative group. We examined which factors were associated with PMN positivity.

### Methods

### Patients

This study was based on the data of 18 patients who had been hospitalized in the Department of Orthopaedic Surgery of Kagoshima University Hospital from April 2006 to January 2014. All patients had hip joint pain and acetabular migration of the BHA prosthesis. The mean age of the 11 women and seven men was 65 years (range, 37-87 years). The primary diagnosis was idiopathic osteonecrosis of the femoral head in six patients and fracture of the femoral neck in 12. The median survival of the BHA was 2830 days (range, 56-9291). A preoperative diagnosis of infection was made based on clinical presentation, laboratory data, and diagnostic imaging. The clinical symptoms of infection were defined as pyrexia, local swelling and heat, tenderness, and the presence of pus before the time of BHA prosthesis removal [11, 12]. Laboratory evidence of infection was an elevated C-reactive protein (CRP) level of >1 mg/dl. Of the 18 patients, four had clinical signs of local infection with an accompanying fistula and purulent discharge. Another three patients showed a CRP level of >1 mg/dl. Eight of the 18 patients were preoperatively diagnosed with aseptic loosening. The remaining 10 patients were preoperatively diagnosed with PJI. One to three periprosthetic tissue specimens of each patient were examined postoperatively by histopathological examination. Several articles have reported that 5 PMNs/HPF is a suitable diagnostic threshold for diagnosis of PJI [10, 13]. The patients were divided into a PMN-positive (≥5 PMNs/HPF) and PMN-negative (<5 PMNs/HPF) group. In addition, the PMN-positive group was subdivided into a symptomatic PMN-positive group and an asymptomatic PMN-positive group (no pus, pyrexia, local swelling, heat, or tenderness and a CRP level of  $\leq 1 \text{ mg/dl}$ ).

	-						-							
sex	Ag	Prim.	Preop.	PM	FBGD/	BMI	DM	comorbidity	WBC	CRP	Pyrexia/local swelling, heat,	Pus	Prosthesis	culture
	e	dis.	diag	Ν	particle						or tenderness		survival	results
F	58	ION	asept.	<5	+	20.0	-	SLE	4100	0.03	-	-	8845	-
М	63	ION	asept.	<5	+	21.9	-	Palmo. pustu.	4730	0.05	-	-	4043	-
F	45	ION	asept.	<5	+	19.5	-	RA	8420	0.2	-	-	9387	-
М	61	ION	asept.	<5	+	25	-	Neph. Synd.	7560	0.21	-	-	7485	-
F	76	Fx	asept.	<5	+	25.3	-		6780	0.27	-	-	9291	-
F	81	Fx	asept.	<5	+	19.9	-		3860	0.02	-	-	4040	-
М	48	Fx	asept.	<5	+	25.6	-	Psoriasis	6770	0.02	-	-	7693	-
F	58	Fx	infect.	≥5	-	19.8	-		6000	1.47	-	-	1630	-
М	58	Fx	infect.	≥5	-	17.9	-	ALC	4490	2.43	+	+	3269	E.coli
F	87	Fx	infect.	$\geq 5$	-	22.3	-		3980	2.76	-	-	743	-
F	87	Fx	infect.	≥5	-	18.1	-	C. I.	4800	1.34	+	+	336	MSSA
F	78	Fx	asept.	≥5	-	22.5	-	Epi.	4670	0.43	-	-	3270	-
F	83	Fx	infect.	≥5	-	29.2	+	asthma.	9920	20.6	+	+	56	MRSA
М	63	Fx	infect.	$\geq 5$	-	20.9	-	Epi.	4800	9.26	+	+	204	MSSA
F	70	Fx	infect.	≥5	-	22.6	+		6760	0.79	-	-	2830	-
Μ	54	Fx	infect.	≥5	-	21.8	+	C. I.	7590	0.09	-	-	1994	-
F	66	Fx	infect.	≥5	-	18.4	+	Ca.	7090	3.18	-	-	561	MRSA
М	37	ION	infect.	≥5	-	19.2	-		11370	0.65	-	-	2445	MRSA

Table 1 Clinicopathological data of the patients

Grey lines show asymptomatic PMN-positive groups

F Female, M Male, Fx Fracture, ION Idiopathic osteonecrosis of the femoral head, Prim. dis. Primary disease, Preop. diag. Preoperative diagnosis, asept. aseptic loosening, infect. infection, FBGD foreign body giant cell, particle particles, BMI body mass index, DM Diabetes mellitus, Palmo. pustu. Palmoplantar pustulosis, RA Rheumatoid arthritis, Neph. Synd. Nephrotic syndrome, ALC Alcoholic liver cirrhosis, C. I. Cerebral infarction, Epi. Epilepsy, athma. Bronchial asthma, Ca. Multiple cancer, WBC white blood cells

 Table 2
 Clinicopathological data in which the differences

 between PMN-negative and PMN-positive patients

	1 1.		
Polymorphonuclear leukocytes	PMN-negative	PMN-positive	<i>p</i> -value
Presence of polyethylene debris or foreign body giant cell	7/7	0/11	<0.001
Age (years, mean $\pm$ SD)	61.7 ± 13.3	67.4 ± 15.6	=0.779
Female (%)	0.57	0.64	=0.783
Body Mass Index (median)	21.9	20.9	=0.258
Diabetes mellitus	0/7	4/11	=0.137
Primary disease (ION:fracture)	4:3	1:10	=0.052
W.B.C. (cells/mL, mean ± SD)	6031 ± 1793	6497 ± 2382	=0.664

### Statistical analysis

The distributions of the variables of each group were assessed using the Kolmogorov–Smirnov test. Significant differences (p < 0.05) between groups were determined using Student's *t*-test, the Mann–Whitney *U* test, and Fisher's exact test. The BHA survival rate was calculated using the Kaplan–Meier method and

the log-rank test. Receiver operating characteristic (ROC) curve analysis was performed to determine the cut-off value with maximum sensitivity and specificity. All statistical analyses were performed using Excel Statistics 2012 (SSRI, Osaka, Japan).

### Pathological examination

Specimens for histopathological examination were obtained from one to three sites of the periprosthetic tissues. The specimens were stained with hematoxylin and eosin. Multiple sections from each site were examined for the number of PMNs per HPF (×400) and presence of polyethylene particles or foreign body giant cells in more than 10 separate microscopic fields. All histopathological examinations were performed by a skilled pathologist with no knowledge of the data. Several articles have reported that 5 PMNs/ HPF is a suitable diagnostic threshold for diagnosis of PJI [9, 14]; therefore, we regarded 5 PMNs/HPF as positive for infection.

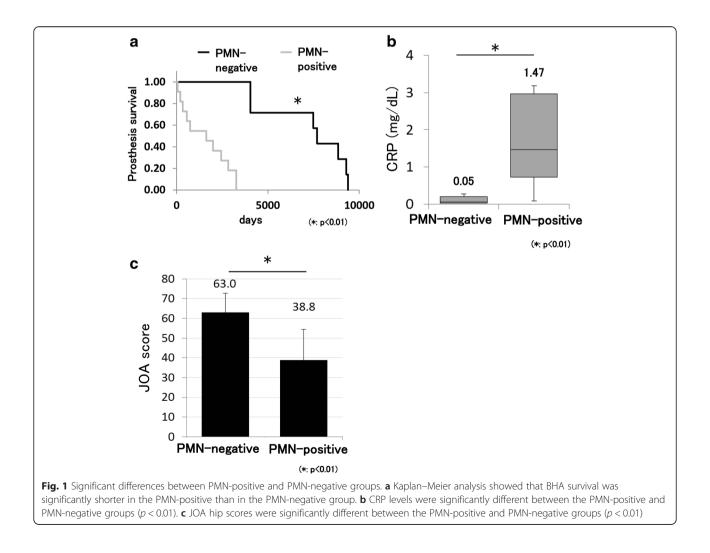

### **Ethics statement**

This research protocol was approved by the Ethics Committee on Clinical Research at Kagoshima University Hospital (Pathological examination of periprosthetic infection for rapidly migrating hip hemiarthroplasty: No. 437).

### **Consent statement**

All patients gave their informed written consent for participation in this clinical study.

### Results

### Invasion of periprosthetic tissues by PMNs in 11 of 18 patients

The patients were divided into a PMN-negative (<5 PMNs/HPF) (n = 7) and PMN-positive ( $\geq$ 5 PMNs/HPF) (n = 11) group. The demographic data are summarized in Table 1. All patients in the PMN-positive group showed no polyethylene particles or foreign body giant cells, while all patients in the PMN-negative group showed polyethylene debris or foreign body giant cells

# Significant differences in BHA survival, CRP level, and Japanese Orthopaedic Association hip score between PMN-positive and PMN-negative groups

was caused by infection.

Both the Kaplan–Meier and log-rank tests showed a statistically significant difference in BHA survival between the PMN-positive and PMN-negative groups (p < 0.01) (Fig. 1a). The median level of CRP just prior to BHA removal showed a statistically significant difference between the PMN-positive and PMN-negative groups (p < 0.01) (Fig. 1b). In addition, the total average clinical Japanese Orthopaedic Association (JOA) hip score just before BHA removal showed a statistically significant difference between the PMN-positive and PMN-negative groups (p < 0.01) (Fig. 1c). Pain in the hip joint resulted in a lower

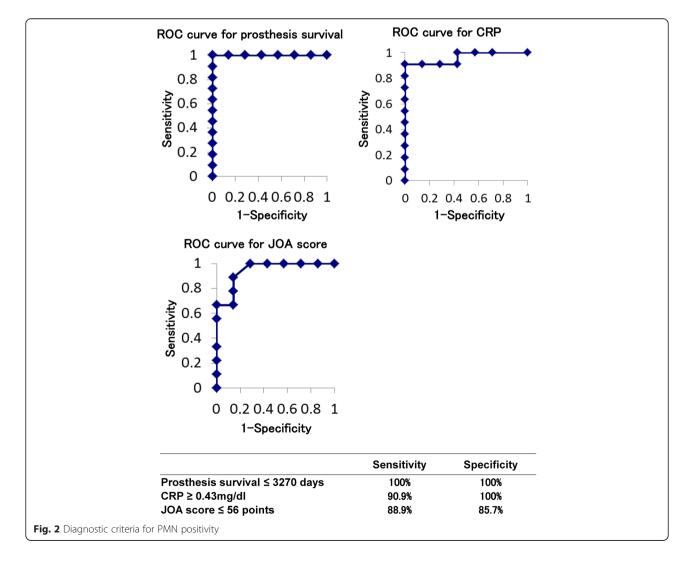

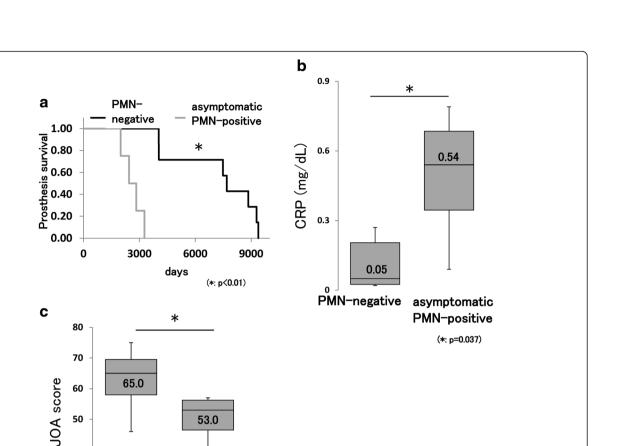

**Fig. 3** Significant differences between asymptomatic PMN-positive and PMN-negative groups. Asymptomatic PMN positivity was defined as a CRP level of <1 mg/dl and no local swelling, local heat, tenderness, or evidence of pus. **a** Kaplan–Meier analysis showed that BHA survival was significantly shorter in the asymptomatic PMN-positive than in the PMN-negative group. **b** CRP levels were significantly different between the asymptomatic PMN-negative groups (p < 0.05). **c** JOA hip scores were significantly different between the asymptomatic PMN-negative groups (p < 0.05).

Table 3 Clinicopathological data in which the differences
between PMN-negative and asymptomatic PMN-positive
patients

40

30

PMN-negative asymptomatic

PMN-positive (\*: p=0.047)

Polymorphonuclear leukocytes	PMN negative	Asymptomatic PMN-positive	<i>p</i> -value
Presence of polyethylene debris or foreign body giant cell	7/7	0/4	=0.003
Age (years, median)	61.0	62.0	=0.850
Female (%)	0.57	0.50	=0.652
Body Mass Index (median)	21.9	22.1	=0.571
Diabetes mellitus	0/7	2/4	=0.109
Primary disease (ION:fracture)	4:3	1:3	=0.359
W.B.C. (cells/mL, median)	6770	7175	=0.450

JOA hip score in the PMN-positive group. The other factors were not significantly different (Table 2). The ROC curve analysis showed that the cut-off values of BHA survival, CRP level, and JOA hip score that were diagnostic for PMN positivity were 3270 days (sensitivity: 100.0 %; specificity: 100.0 %), 0.43 mg/dl (sensitivity: 90.9 %; specificity: 100.0 %), and 56 points (sensitivity: 88.9 %; specificity: 85.7 %), respectively (Fig. 2).

# Significant differences in BHA survival, CRP level, and JOA hip score between asymptomatic PMN-positive and PMN-negative groups

Four patients in the PMN-positive group showed no clinical symptoms of infection (asymptomatic PMN-positive group: gray lane in Table 1). Both the Kaplan–Meier and log-rank test showed a statistical

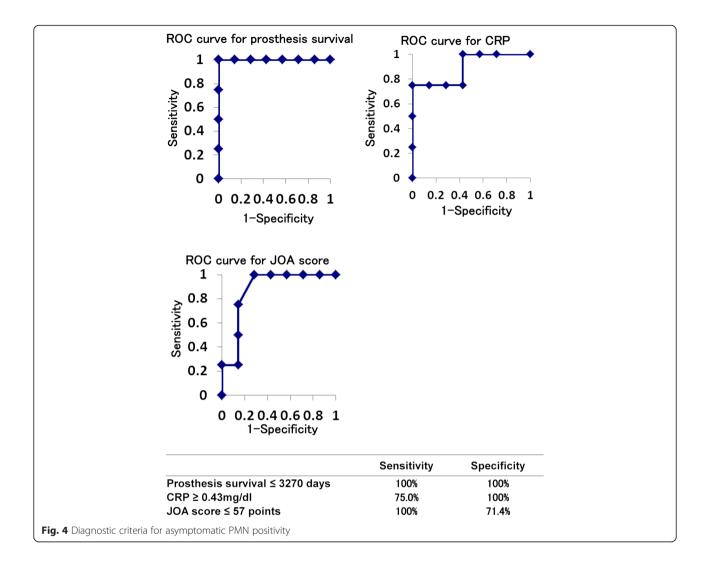

difference in BHA survival (p < 0.01) (Fig. 3a). The median level of CRP just prior to BHA removal showed a statistically significant difference between the asymptomatic PMN-positive and PMN-negative groups (p = 0.037) (Fig. 3b). In addition, the median JOA hip score just before BHA removal showed a statistically significant difference (p = 0.047) (Fig. 3c). The other factors were not significantly different (Table 3). The ROC curve analysis showed that the cut-off values of BHA survival, CRP level, and JOA score that were diagnostic for asymptomatic PMN positivity were 3270 days (sensitivity: 100.0 %; specificity: 100.0 %), and 57 points (sensitivity: 100.0 %; specificity: 71.4 %), respectively (Fig. 4).

### Discussion

According to the guidelines on prosthetic joint infection of the Infectious Diseases Society of America, the accumulation of PMNs in periprosthetic tissue is highly suggestive of PJI [13]. In our study, 11 patients experienced migration of the BHA prosthesis within 9 years and showed accumulation of PMNs in the periprosthetic tissue, consistent with the PJI criteria. The ROC analysis showed that the cut-off value for BHA survival between the PMN-positive and PMN-negative groups was 3270 days (sensitivity: 100 %; specificity: 100 %). Although the sample size was small, these highly specific findings suggest that migration of the BHA prosthesis within 9 years might be caused by PJI.

The long-term results of BHA are generally satisfactory [15–18]. The acetabular migration distance following BHA is reportedly 0.5–3.5 mm at 5–15 years postoperatively [5]. Kim et al. [19] reported that the mean degeneration rate of acetabular cartilage was 0.34  $\pm$  0.35 mm/year. However, Nakata et al. [20] reported progressive migration and massive acetabular osteolysis at  $\geq$ 5 years after BHA. Several groups have reported that revision THA is required because of early acetabular

migration [18, 21]. Why some patients develop rapid migration of the BHA prosthesis is unclear. Our findings suggest the involvement of infection, although the patients showed no clinical symptoms of infection. In our PMN-positive group (n = 11), four patients had a CRP level of <1 mg/dl and no local swelling, local heat, tenderness, or evidence of pus. Our findings suggest that if the BHA prosthesis migrates within 9 years, diagnosis should rely on pathological examination of the periprosthetic tissues, even when patients show no clinical symptoms of infection.

Other explanations of rapid migration following BHA have been proposed. Several groups reported that excess outer-bearing motion in the absence of inner-bearing motion leads to a high degree of wear particles and thus osteolysis and migration [20, 22–24]. However, wear debris as a cause of rapid migration was unlikely in our patients because the pathological findings showed no evidence of polyethylene debris or foreign body reactions in any of the 11 PMN-positive patients, while all of the PMN-negative patients showed polyethylene debris or foreign body giant cells. These findings reinforce the idea that early migration of the BHA within 9 years was caused by infection in this study.

### Conclusions

Although most patients who undergo BHA have satisfactory results, a small number of patients experience rapid migration and failure of the BHA prosthesis. Our findings suggest that if the BHA prosthesis migrates within 9 years, careful inspection including pathological examination should be performed before revision to prevent sustained infection of the revised THA.

### Abbreviations

BHA: Bipolar hip hemiarthroplasty; PJI: Periprosthetic joint infection; PMNs: Polymorphonuclear leukocytes; CRP: C-reactive protein; JOA: Japanese Orthopaedic Association; HPF: High-power field; ROC: Receiver operating characteristic; THA: Total hip arthroplasty.

### **Competing interests**

The authors declare that they have no competing interests.

### Authors' contributions

TS conceived of and designed the experiments. H. Kawakami, YI, and TY collected the data. H. Kakoi, SN, MY, H. Kawamura, and TS analyzed the data. JN, AT, TS, and SK wrote the manuscript. All authors read and approved the final manuscript.

#### Acknowledgements

We thank Edanz Editing Japan (Fukuoka, Japan) for providing medical editing services.

#### Author details

<sup>1</sup>The Near-Future Locomotor Organ Medicine Creation Course (Kusunoki Kai), Graduate School of Medical and Dental Sciences, Kagoshima University, 8-35-1 Sakuragaoka, Kagoshima 890-8520, Japan. <sup>2</sup>Department of Orthopaedic Surgery, Graduate School of Medical and Dental Sciences, Kagoshima University, Kagoshima, Japan. <sup>3</sup>Department of Medical Joint Materials, Graduate School of Medical and Dental Sciences, Kagoshima University, Kagoshima, Japan. <sup>4</sup>Kagoshima University Hospital, Infection Control Team, Kagoshima, Japan. <sup>5</sup>Department of Microbiology, Graduate School of Medical and Dental Sciences, Kagoshima University, Kagoshima, Japan. <sup>6</sup>Department of Molecular and Cellular Pathology, Graduate School of Medical and Dental Sciences, Kagoshima University, Kagoshima, Japan.

### Received: 18 June 2015 Accepted: 6 January 2016 Published online: 19 January 2016

### References

- Bateman JE. Single-assembly total hip prosthesis-preliminary report. 1974. Clin Orthop Relat Res. 1990;251:3–6.
- D'Arcy J, Devas M. Treatment of fractures of the femoral neck by replacement with the Thompson prosthesis. J Bone Joint Surg Br. 1976; 58(3):279–86.
- Kaltsas DS, Klugman DJ. Acetabular erosion: a comparison between the Austin Moore and Monk hard top prostheses. Injury. 1986;17(4):230–6.
- Phillips TW. Thompson hemiarthroplasty and acetabular erosion. J Bone Joint Surg. 1989;71(6):913–7.
- Tsumura H, Torisu T, Kaku N, Higashi T. Five- to fifteen-year clinical results and the radiographic evaluation of acetabular changes after bipolar hip arthroplasty for femoral head osteonecrosis. J Arthroplast. 2005;20(7):892–7. doi:10.1016/j.arth.2004.11.010.
- Nagoya S, Nagao M, Takada J, Kuwabara H, Kaya M, Yamashita T. Efficacy of cementless total hip arthroplasty in patients on long-term hemodialysis. J Arthroplast. 2005;20(1):66–71. doi:10.1016/j.arth.2004.09.055.
- Ga Gala J, Tarczyn Ska M, Gaweda K. A seven- to 14-year follow-up study of bipolar hip arthroplasty in the treatment of osteonecrosis of the femoral head. Hip Int. 2014;0. doi:10.5301/hipint.5000084.
- Diwanji SR, Kim SK, Seon JK, Park SJ, Yoon TR. Clinical results of conversion total hip arthroplasty after failed bipolar hemiarthroplasty. J Arthroplast. 2008;23(7):1009–15. doi:10.1016/j.arth.2007.09.006.
- Tsaras G, Maduka-Ezeh A, Inwards CY, Mabry T, Erwin PJ, Murad MH, et al. Utility of intraoperative frozen section histopathology in the diagnosis of periprosthetic joint infection: a systematic review and meta-analysis. J Bone Joint Surg. 2012;94(18):1700–11. doi:10.2106/JBJSJ.00756.
- Osmon DR, Berbari EF, Berendt AR, Lew D, Zimmerli W, Steckelberg JM, et al. Diagnosis and management of prosthetic joint infection: clinical practice guidelines by the Infectious Diseases Society of America. Clin Infect Dis. 2013;56(1):e1–25. doi:10.1093/cid/cis803.
- Trampuz A, Osmon DR, Hanssen AD, Steckelberg JM, Patel R. Molecular and antibiofilm approaches to prosthetic joint infection. Clin Orthop Relat Res. 2003;414:69–88. doi:10.1097/01.blo.0000087324.60612.93.
- Berbari EF, Marculescu C, Sia I, Lahr BD, Hanssen AD, Steckelberg JM, et al. Culture-negative prosthetic joint infection. Clin Infect Dis. 2007;45(9):1113–9. doi:10.1086/522184.
- Osmon DR, Berbari EF, Berendt AR, Lew D, Zimmerli W, Steckelberg JM, et al. Executive summary: diagnosis and management of prosthetic joint infection: clinical practice guidelines by the Infectious Diseases Society of America. Clin Infect Dis. 2013;56(1):1–10. doi:10.1093/cid/cis966.
- Wu C, Qu X, Mao Y, Li H, Dai K, Liu F, et al. Utility of intraoperative frozen section in the diagnosis of periprosthetic joint infection. PLoS One. 2014; 9(7):e102346. doi:10.1371/journal.pone.0102346.
- Kindsfater KA, Spitzer AI, Schaffer JL, Scott RD. Bipolar hemiarthroplasty for primary osteoarthritis of the hip: a review of 41 cases with 8 to 10 years of follow-up. Orthopedics. 1998;21(4):425–31.
- 16. Hanssen AD, Cabanela ME, Michet Jr CJ. Hip arthroplasty in patients with systemic lupus erythematosus. J Bone Joint Surg. 1987;69(6):807–14.
- Cabanela ME. Bipolar versus total hip arthroplasty for avascular necrosis of the femoral head. A comparison. Clin Orthop Relat Res. 1990;261:59–62.
- Hwang KT, Kim YH, Kim YS, Choi IY. Is bipolar hemiarthroplasty a reliable option for Ficat stage III osteonecrosis of the femoral head? 15- to 24-year follow-up study. Arch Orthop Trauma Surg. 2012;132(12):1789–96. doi:10. 1007/s00402-012-1613-5.
- Kim YS, Kim YH, Hwang KT, Choi IY. The cartilage degeneration and joint motion of bipolar hemiarthroplasty. Int Orthop. 2012;36(10):2015–20. doi:10. 1007/s00264-012-1567-9.
- Nakata K, Ohzono K, Masuhara K, Matsui M, Hiroshima K, Ochi T. Acetabular osteolysis and migration in bipolar arthroplasty of the hip: five- to 13-year follow-up study. J Bone Joint Surg (Br). 1997;79(2):258–64.
- 21. Kojima ATA, Ueda T, Mizuno N, Mizuno H. A follow-up study of femoral head prosthesis in cases over ten years. Hip Joint. 1991;17.

- 22. Izumi H, Torisu T, Itonaga I, Masumi S. Joint motion of bipolar femoral prostheses. J Arthroplasty. 1995;10(2):237–43.
- 23. Ollivere B, Wimhurst JA, Clark IM, Donell ST. Current concepts in osteolysis. J Bone Joint Surg (Br). 2012;94(1):10–5. doi:10.1302/0301-620X.94B1.28047.
- 24. Kadoya Y, Kobayashi A, Ohashi H. Wear and osteolysis in total joint replacements. Acta Orthop Scand Suppl. 1998;278:1–16.

### Submit your next manuscript to BioMed Central and we will help you at every step:

- We accept pre-submission inquiries
- Our selector tool helps you to find the most relevant journal
- We provide round the clock customer support
- Convenient online submission
- Thorough peer review
- Inclusion in PubMed and all major indexing services
- Maximum visibility for your research

Submit your manuscript at www.biomedcentral.com/submit

