CASE REPORT Open Access

Complete resorption of the humerus in metastatic thyroid carcinoma: a case report



Xiajie Huang¹, Yeping Chen¹, Daofu Zeng¹, Rongyuan Liang¹, Zhidong Liao¹, Guizheng Wei¹, Wenjun Hao¹, William Lu² and Yan Chen^{1*}

Abstract

Background Thyroid carcinoma is the most common endocrinological malignancy, but its spread to bone is rare. Particularly, bone metastases leading to complete resorption of the humerus are extremely uncommon. We aimed to explore factors affecting treatment decision in humeral metastasis by presenting a case and analyze the possible treatments via conducting a literature review.

Case presentation We described a case of a 68-year-old woman experiencing chronic pain in her right upper arm for six years. Clinical, radiological, and pathological evaluations confirmed humeral metastasis from thyroid carcinoma. Surgical treatments like tumor removal or limb amputation were suggested for prolonging life and pain relief, but the patient refused them and pursued conservative managements such as herbal medicine, radioactive iodine (131) therapy, and Levothyroxine Sodium(L-T4). The humeral destruction aggravated gradually, ultimately leading to complete resorption of her right humerus. The patient could not move her right shoulder, but her forearm motion was almost normal; thus, she could complete most of her daily living activities independently. Surgical treatments such as limb amputation were advised but she still refused them for preservation of the residual limb function and preferred conservative managements.

Conclusion A personalized multidisciplinary approach is important for patients with bone metastasis. The balance between limb amputation for life-prolonging and pain relief and limb salvage for preservation of residual function and social and psychological well-being should be considered. Our literature review revealed that some novel surgical treatments and techniques are available for bone metastases. This case adds to our current understanding of bone metastases and will contribute to future research and treatments.

Keywords Thyroid carcinoma, Bone metastasis, Humeral metastasis, Surgical treatment, Individualized treatment, Multidisciplinary approach

*Correspondence: Yan Chen cy003@connect.hku.hk

¹Department of Bone and Joint Surgery, The First Affiliated Hospital of Guangxi Medical University, Nanning, China

²Department of Orthopaedics and Traumatology, The University of Hong Kong, Hong Kong, China



Background

Thyroid carcinoma is the most common endocrine cancer worldwide [1, 2]. Epidemiological studies demonstrated a significant increase in the incidence of thyroid carcinoma over the past two decades, particularly in Asian countries [3]. Distant metastases are rare in thyroid carcinomas, with bone involvement found in only 3.9 to 4.2% of cases [4, 5]. In such cases, the axial skeleton, particularly the spine and ribs, are commonly affected, leading to symptoms such as severe pain and compression fractures [6]. The complete resorption of the humerus as an initial presentation of late diagnosis of differentiated thyroid carcinoma (DTC) is extremely rare and has been scarcely reported.

Studies indicated a mortality rate of 67.2% within an 8-year follow-up for follicular thyroid cancer with bone metastasis [7]. One of the treatment challenges is the balance between extending the patient's survival time and preserving the quality of life. Here, we described a case of a woman who experienced chronic pain in her right upper arm due to metastasis from thyroid carcinoma for six years, and then, we conducted a literature review to summarize the advancements in the treatment of bone metastasis related to thyroid carcinoma. We aimed to explore factors affecting treatment decision in humeral metastasis by presenting a case (a woman with complete resorption of humerus due to thyroid carcinoma) and analyze the possible treatments via conducting a literature review.

Case presentation

A 68-year-old woman was admitted to the Department of Nuclear Medicine of our hospital for intermittent chronic pain in her right upper arm, which had lasted six years and worsened over the past month, on September 9th, 2022, (Fig. 1). Six years earlier, the patient had acute pain in her right upper limb following a fall, although no skin injuries were evident. She did not undergo any imaging investigations and only sought treatment from a traditional healer who prescribed her some herbal medicine. Despite this treatment, the pain persisted for six months and progressively intensified. She gradually lost the mobility in the right shoulder and finally sought

medical help. X-ray imaging revealed obvious erosion of the proximal humeral cortex and bone marrow, indicating lytic bone metastasis. A subsequent bone biopsy confirmed the diagnosis of bone metastasis from follicular thyroid carcinoma (Fig. 2A). Orthopedic specialists recommended surgical interventions such as tumor excision or upper limb amputation for prolonging life and pain relief. However, the patient declined any surgical intervention. She pursued alternative methods of care, including massage, stretching exercises, and herbal medicine during the subsequent six years. In the month preceding her admission, she had increased nocturnal pain in her upper limb, which subsided to some extent during day-time movement.

The patient's medical history was characterized by diagnostic endeavors aimed at confirming the presence of humeral metastasis. These efforts encompassed a series of procedures, including computed tomography (CT) scan, ultrasound, magnetic resonance imaging (MRI), and needle biopsy of her right upper arm, all of which corroborated the thyroid as the primary cancer site. Following these diagnostics, the patient underwent partial thyroidectomy and modified lymph node dissection performed by a surgical team. Postoperative pathological examination confirmed follicular thyroid carcinoma, with evidence of capsular and lymphovascular infiltrations (Fig. 2B). Consequently, thyroid ablation was administered twice, two and six months postoperatively, respectively, reaching a total dose of ¹³¹I at 200 mCi. Furthermore, the patient received L-T4 treatment to maintain a thyroid stimulating hormone (TSH) level below 0.1 µIU/mL. Despite the utilization of herbal medicines and L-T4 administration twice daily for over a year, the patient experienced no significant pain relief. Moreover, the swelling in her right upper arm progressively worsened. In terms of personal and family history, the patient had not reported instances of food or drug allergies or genetic diseases.

During the physical examination, severe swelling in the middle and proximal upper arm was found (Fig. 2C, D, E). The patient's sensory functions were generally fine, although numbness and tingling was present some parts of her right upper arm. Importantly, the ability to actively

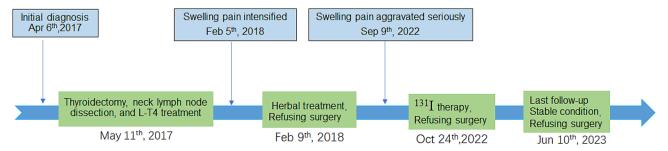

Fig. 1 The timeline of the diagnosis and treatment course of the patient in the present case

Huang et al. BMC Musculoskeletal Disorders

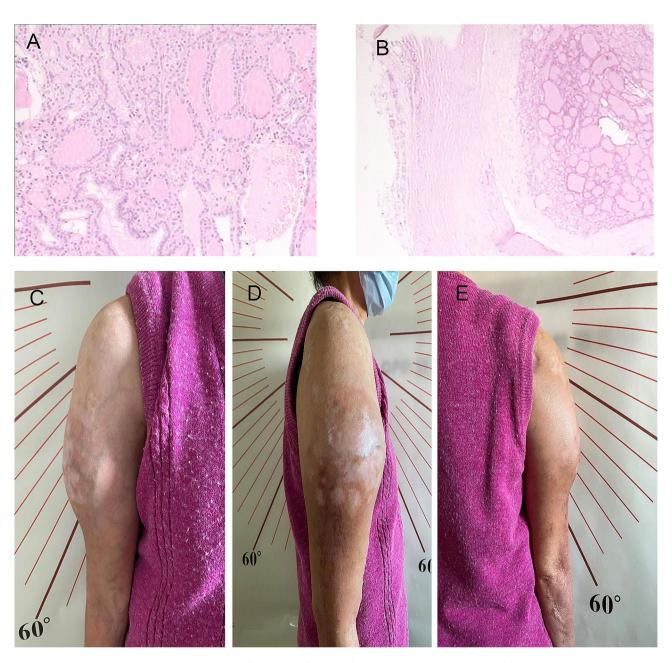

Fig. 2 Pathological examination and measurement of the range of motion of the right upper arm. (A) A biopsy of the right humerus revealed bone metastases of follicular thyroid carcinoma. (B) Postoperative pathological examination confirmed a typical follicular thyroid carcinoma originating from the thyroid gland. (C) Anterior view. (D) Lateral view. (E) Posterior view

move her right shoulder was limited, affecting movements like bending and straightening, moving towards and away from her body, and rotating inward and outward (Supplementary video 1). On the contrary, her forearm displayed relatively normal movement, allowing her to bend and straighten her elbow, turn her palm up and down, move her wrist back and forth, and perform various finger movements such as bending, spreading, bringing together, and pushing back (Supplementary videos 2 and 3). Consequently, she could still manage most of her daily activities independently.

Then, a series of imaging examinations were performed to further evaluate the patient's condition. A CT scan showed complete absence of her upper humerus and metastases in the axillary lymph nodes and both lungs (Fig. 3A, B). Furthermore, a whole-body bone scan demonstrated lytic bone destruction in her right upper limb and thyroid carcinoma (Fig. 3D). Thyroid emission computed tomography (ECT) scans showed no noticeable absorption of the radioactive substance 99mTcO4 in the neck area (Fig. 3C). Ultimately, the patient was diagnosed

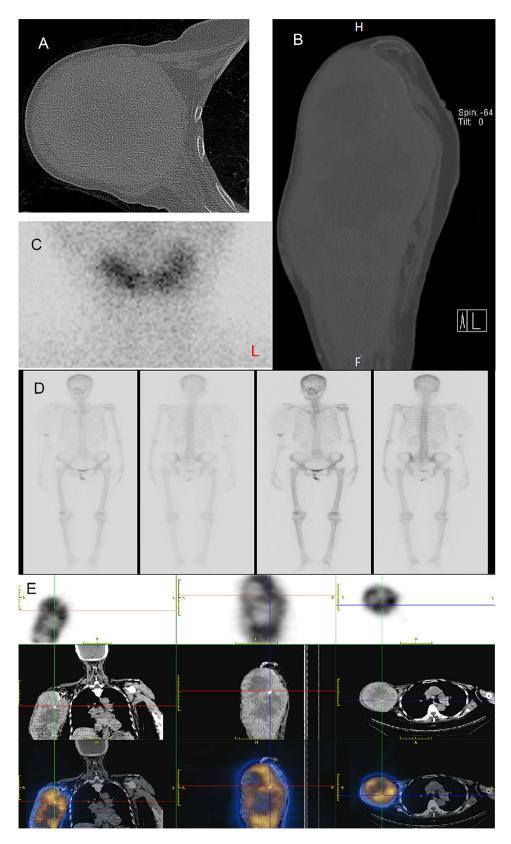

Fig. 3 (A, B) Computed tomography (CT) images of the right shoulder and upper arm. (C) Thyroid emission computed tomography scan. (D) Wholebody bone imaging. (E) Whole-body imaging on the fifth day after oral administration of 350 mCi of 1311. There was no clear residual functional tissue in the thyroid region, but obvious functional metastasis could be seen in the right upper arm

with follicular thyroid carcinoma with metastasis to her right humerus and both lungs.

Upon consultation with the surgical team, she was advised to undergo upper limb amputation. However, the patient declined it since the functionality of her right hand remained intact. Due to significant swelling and tenderness in the affected area, along with the identification of large fluid-filled regions on both the CT scan and MRI, the patient received ¹³¹I treatment without any notable discomfort (Fig. 3E). Subsequent therapeutic options would be contemplated based on the evolving clinical situation. A follow-up plan included a recommendation for the patient to visit the orthopedic department approximately 3 to 4 weeks post-discharge for local fluid aspiration.

In June 2023, physical examination showed that the patient's general condition remained stable, and the mobility of her right forearm exhibited no substantial alterations relative to previous assessments (Supplementary videos 4–5). Furthermore, MRI examination of the patient's right shoulder and right upper arm indicated no significant progression compared to earlier results (Fig. 4). The patient refused against any surgical intervention for her right upper arm.

Literature review

A literature review was conducted using the three major databases: PubMed (https://pubmed.ncbi.nlm.nih.gov/), Web of Science (https://www.webofscience.com/wos/woscc/basic-search), and EBSCOhost (https://search.ebscohost.com/), to retrieve English articles reporting on bone metastasis in follicular thyroid carcinoma from January 2003 to July 2023. The search terms include "follicular thyroid carcinoma," "thyroid cancer", "bone", "Bone metastases", and "case report". We included only papers that were published in English and had the full text available.

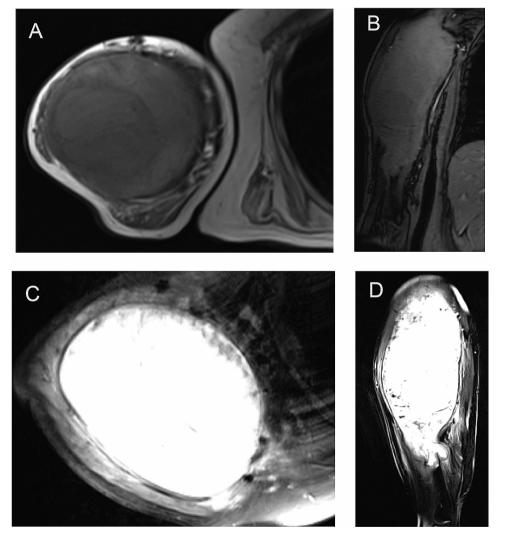

Fig. 4 (A, B, C, D) Magnetic resonance imaging (MRI) of the right shoulder and the right upper arm

A total of 21 articles reporting on 22 cases were obtained (Table 1) [8-27]. All cases were confirmed to have follicular thyroid carcinoma with bone metastasis. The average age of the 22 patients was 60.0 ± 11.2 years, with a prominent female predilection (male-to-female ratio of approximately 1:4). Eighteen patients underwent total/near-total thyroidectomy or lobectomy, resulting in effective control of the primary lesion, indicating the efficacy of primary tumor management strategies. The most common sites of metastasis were the skull (36.4%, 8/22) and spine (31.8%, 7/22), while other sites such as the mandible (13.6%, 3/22), ribs (9.0%, 2/22), femoral head (4.5%, 1/22), hip bone (4.5%, 1/22), and humerus (4.5%, 1/22) were also reported. The tendency of metastasis to certain bones, particularly the skull and spine, is a key area of concern. This contributes to diverse symptoms seen in patients. Common symptoms such as pain, swelling, and limb weakness, along with specific issues like numbness and limb weakness in cases of spinal metastasis, highlight the clinical challenges linked to bone involvement in follicular thyroid carcinoma. Intervention strategies for bone metastasis included adjuvant therapy with ¹³¹I (68.2%, 15/22), surgical resection (50.0%, 11/22), suppression therapy with thyroid hormones (40.9%, 9/22), and chemotherapy (4.5%, 1/22). Surgery is still the main method for treating bone metastases, among the varied interventions available (surgical resection, reconstruction, adjuvant therapies, and chemotherapy) [28]. Among the 11 surgical cases, orthopedic procedures made up 90.9%, involving activities such as joint replacement or fusion(45.5%, 5/11), prosthesis reconstruction(18.2%, 2/11), internal fixation(18.2%, 2/11), bone cement formation(9.1%, 1/11), and decompression surgery (9.1%, 1/11). With the ongoing progress and expansion of minimally invasive surgical techniques, the effectiveness of surgical treatment may continue to improve in the future [29]. Furthermore, the comprehensive approach to handling bone metastasis emphasizes the need for a personalized and multidisciplinary therapy. The wide range of interventions, including surgery, reconstruction, and additional therapies like 131I and thyroid hormone suppression, highlights the difficulty in standardizing treatment methods. Notably, the significant reliance on therapies like ¹³¹I underscores its role in managing bone metastasis, though it is often used alongside other treatments. However, the limited use of chemotherapy in addressing bone metastasis underscores the ongoing search for more effective overall treatments. The relatively low use may be due to concerns about effectiveness, disease-specific limitations, or a preference for localized treatments.

Discussion and conclusion

Follicular thyroid carcinoma is the second most common differentiated type of thyroid cancer, accounting for approximately 10–15% of differentiated thyroid cancers [31]. Typical sites of bone metastasis in follicular thyroid carcinoma include the skull, spine, mandible, and ribs [6]. Follicular thyroid carcinoma spreading to humerus is extremely rare, with only one case reported in the past 20 years [30]. The presented case underscores the challenging in decision-making process in managing humeral metastasis from thyroid carcinoma, especially when the humerus was completely.

When weighing surgical options, the choice between limb amputation and limb salvage is not always easy. The potential life-saving benefits of limb amputation must be balanced against the functional advantages of limb salvage [7]. This highlights the need for personalized treatments, considering the patient's medical history, preferences, and values. Furthermore, our case underscores the importance of multidisciplinary treatment in managing rare and complex bone metastasis.

In conclusion, our case contributes to medical literature, emphasizing the importance of personalized and multidisciplinary approach for patients with bone metastasis. This patient-centered approach, tailored to the unique circumstances of rare cases, is crucial for optimal outcomes and advancing our understanding of managing humeral metastasis from thyroid carcinoma.

Table 1 Clinical data of 22 cases with bone metastasis from follicular thyroid carcinoma

Authors	Year	Age (year)	Sex	Symptom of metastasis	Location of metastasis	Surgery on primary site	Treatments of bone metastasis	Outcomes
Akdemir et al. [9]	2005	57	М	Headache and a mass in the right occipitoparietal region	Skull	Total thyroidectomy	Metastasectomy, radiotherapy	No recur- rence for 12 months
Araki et al. [10]	2008	55	F	The feeling of constant discoordination after tooth extraction and gingival swelling	Mandible	Total thyroidectomy	Mastectomy, radiotherapy	Not available
Matsuno et al. [8] Present Case 1	2010	58	F	Hearing disturbance and swelling of the right maxilla	Skull base	Left thyroidectomy	Metastasectomy, ¹³¹ I therapy and thyroid hormone	No recur- rence for 12 months
Present Case 2		71	F	Hoarseness	Skull base	Right thyroidectomy	Metastasectomy, ¹³¹ I therapy and thyroid hormone	No recur- rence for 12 months
Sandu et al. [11]	2011	50	F	Progressive spinal cord compression	Vertebra	Total thyroidectomy	Metastasectomy, bone cement plaster, posterior arthrodesis and ¹³¹ I therapy	No recur- rence for 36 months
Tahamtan et al. [12]	2012	42	F	Frontal scalp subcutane- ous nodule	Skull	Total thyroidectomy	Reconstruction of bone defect	Not available
Koppad et al. [13]	2012	48	F	Swelling in the frontal region of the skull	Massive skull	No intervention	Supraphysiological, dose of thyroxine	Not available
Coban et al. [14]	2014	63	F	Bowel and bladder incontinence	Vertebra	Total thyroidectomy	¹³¹ I therapy	Not available
C et al. [15]	2014	76	М	Painless swelling in the left side body of the mandible	Mandible	Not available	Not available	Not available
De Pasquale et al [16].	2014	65	F	A large painful mass developed on the left inferior part of her face	Mandible	Total thyroidectomy	Metastasectomy, ¹³¹ I therapy, prosthetic bone reconstruction	No recurrence fo 46 months
Zhang et al. [17]	2014	65	F	Progressive swelling of her neck	Cervical vertebra	Total thyroidectomy	Metastasectomy, internal fixation, ¹³¹ I therapy, and thyroid hormone	No recur- rence for 15 months
Mizoshiri et al. [18]	2015	68	F	Left hip joint pain	Femoral head; right rib	Partial thyroidectomy	Bipolar hip arthroplasty, metastasectomy	No recur- rence for 18 months
Bansal et al. [19]	2016	55	F	Progressively increasing swelling on the scalp	Skull	Total thyroidectomy	No intervention	No recur- rence for 6 months
Baião et al. [20]	2017	84	F	Acute paraparesis	Vertebra	Total thyroidectomy	¹³¹ I therapy and thyroid hormone	No recur- rence for 6 months
Akgedik et al. [21]	2017	51	М	Pleuritic pain	Rib	Total thyroidectomy	Metastasectomy, ¹³¹ I therapy, and thyroid hormone	No recur- rence for 12 months
Yang et al. [30]	2017	38	М	Pathological fracture of the humerus	Humerus	Total thyroidectomy	Metastasectomy, replacement of left proximal humerus, and ¹³¹ I therapy	Not available
Karimifar et al. [22]	2018	52	М	Hip fracture and hypercalcemia	Hip and vertebra	Total thyroidectomy	Metastasectomy, internal fixation, ¹³¹ I therapy, and thyroid hormone	Not available
Liu et al. [23]	2021	65	F	Numbness in right hand, weakness in right lower limbs	Skull	Not available	Metastasectomy	Not available
Omar et al. [24]	2022	74	F	Sacral pain	Sacral region	Right thyroidectomy	Decompressive surgery, ¹³¹ I therapy, and thyroid hormone	Not available
Yang et al. [25]	2022	57	F	Progressive dysphagia, hoarse voice, weakness of her right shoulder, and a goiter.	Skull base	Total thyroidectomy	Radiotherapy, chemotherapy	Not available

Table 1 (continued)

Authors	Year	Age (year)	Sex	Symptom of metastasis	Location of metastasis	Surgery on primary site	Treatments of bone metastasis	Outcomes
Chen et al. [26]	2022	67	F	Vertebral pain	Vertebra	Total thyroidectomy	Artificial vertebral body replace- ment, ¹³¹ I therapy, and thyroid hormone	No recur- rence for 12 months
Fataftah et al. [27]	2022	60	F	Knee pain and limping	Knee	Total thyroidectomy	Total knee replacement, ¹³¹ I therapy	No recur- rence for 12 months

Abbreviations

Radioactive iodineL-T4 Levothyroxine Sodium

DTC Differentiated thyroid carcinoma CT Computed tomography

MRI Magnetic resonance imaging
TSH Thyroid stimulating hormone

Supplementary Information

The online version contains supplementary material available at https://doi.org/10.1186/s12891-024-07250-2.

Supplementary video 1
Supplementary video 2
Supplementary video 3
Supplementary video 4
Supplementary video 5
Supplementary Material 1

Acknowledgements

We thank the patient and families for their participation.

Author contributions

XJH and YC designed the study and analyzed the data. YPC, DFZ, RYL, ZDL, GZW, WJH and WL Collected the data. XJH and YC drafted the manuscript. The final manuscript was reviewed by YC. All authors reviewed and approved the final version.

Funding

This study was supported by grants from the National Natural Science Foundation of China (82060406, 82360429), the Natural Science Foundation of Guangxi (2022JJA141126), Advanced Innovation Teams and Xinghu Scholars Program of Guangxi Medical University, China Postdoctoral Science Foundation (2019M650235), Key R&D Project of Qingxiu District, Nanning, Guangxi (2021003).

Data availability

Data is provided within the manuscript or supplementary information files.

Declarations

Ethics approval and consent to participate

All procedural consents and details have been approved by the Medical Ethics Committee of the First Affiliated Hospital of Guangxi Medical University. Simultaneously, we confirm that written informed consent has been obtained from the legal guardian of the patient.

Consent for publication

Written informed consent has been obtained from the patient for publication of this case report and any accompanying images.

Competing interests

The authors declare no competing interests.

Received: 7 December 2023 / Accepted: 1 February 2024

Published online: 27 February 2024

References

- Deng Y, Li H, Wang M, Li N, Tian T, Wu Y, et al. Global burden of thyroid Cancer from 1990 to 2017. JAMA Netw Open. 2020;3:e208759.
- Sung H, Ferlay J, Siegel RL, Laversanne M, Soerjomataram I, Jemal A, et al. Global Cancer statistics 2020: GLOBOCAN estimates of incidence and Mortality Worldwide for 36 cancers in 185 countries. CA Cancer J Clin. 2021;71:209–49.
- Miranda-Filho A, Lortet-Tieulent J, Bray F, Cao B, Franceschi S, Vaccarella S, et al. Thyroid cancer incidence trends by histology in 25 countries: a populationbased study. Lancet Diabetes Endocrinol. 2021;9:225–34.
- Choksi P, Papaleontiou M, Guo C, Worden F, Banerjee M, Haymart M. Skeletal complications and mortality in thyroid Cancer: a Population-based study. J Clin Endocrinol Metab. 2017;102:1254–60.
- Liu W-C, Li M-P, Hong W-Y, Zhong Y-X, Sun B-L, Huang S-H, et al. A practical dynamic nomogram model for predicting bone metastasis in patients with thyroid cancer. Front Endocrinol. 2023;14:1142796.
- Kallel F, Hamza F, Charfeddine S, Amouri W, Jardak I, Ghorbel A, et al. Clinical features of bone metastasis for differentiated thyroid carcinoma: a study of 21 patients from a Tunisian center. Indian J Endocrinol Metab. 2014;18:185–90.
- Lin J-D, Lin S-F, Chen S-T, Hsueh C, Li C-L, Chao T-C. Long-term follow-up of papillary and follicular thyroid carcinomas with bone metastasis. PLoS ONE. 2017;12:e0173354.
- Matsuno A, Katakami H, Okazaki R, Yamada S, Sasaki M, Nakaguchi H, et al. Skull Base Metastasis from follicular thyroid carcinoma - two case reports. Neurol Med Chir (Tokyo). 2010;50:421–5.
- Akdemir I, Erol FS, Akpolat N, Ozveren MF, Akfirat M, Yahsi S. Skull metastasis from thyroid follicular carcinoma with difficult diagnosis of the primary lesion - case report. Neurol Med Chir (Tokyo). 2005;45:205–8.
- Araki M, Nishimura S, Iwanari S, Sawada A, Matsumoto N, Honda K, et al. Mandibular metastases from follicular carcinoma of the thyroid gland: a case report. ORAL Radiol. 2008;24:85–9.
- Sandu N, Pöpperl G, Toubert M-E, Arasho B, Spiriev T, Orabi M, et al. Molecular imaging of potential bone metastasis from differentiated thyroid cancer: a case report. J Med Case Rep. 2011;5:522.
- Tahamtan M, Mokhtari M, Pakbaz S, Tahamtan M. Occult follicular thyroid carcinoma presenting as a frontal bone metastasis: a case report. Case Rep Med. 2012;2012:678935.
- Koppad SN, Kapoor VB. Follicular thyroid carcinoma presenting as massive skull metastasis: a rare case report and literature review. J Surg Tech Case Rep. 2012;4:112–4.
- Coban G, Yildirim E, Gemici K, Erinanc H. MRI findings of lumbosacral metastasis from occult follicular thyroid cancer: report of a case. Surg TODAY. 2014;44:553–7.
- 15. C L, K R, M V. Mandibular metastasis of thyroid carcinoma: a case report. J Clin Diagn Res JCDR. 2014;8:ZD15–16.
- De Pasquale L, Rabbiosi D, Bardazzi A, Autelitano L, Moro GP, Ghilardi G. Multidisciplinary approach to follicular thyroid carcinoma with giant mandibular and multiple sites metastases Case report. Ann Ital Chir. 2014;85:601–5.
- Zhang W, Liu D, Feng C, Zhou C, Zhan C, Que R, et al. Management of differentiated thyroid carcinoma with bone metastasis: a case report and review of the Chinese literature. J Zhejiang Univ Sci B. 2014;15:1081–7.
- Mizoshiri N, Shirai T, Terauchi R, Tsuchida S, Mori Y, Saito M, et al. Metastasis of differentiated thyroid cancer in the subchondral bone of the femoral head: a case report. BMC Musculoskelet Disord. 2015;16:286.

- Bansal A, Kaur M, Narula V. Cutaneous and bone metastasis of follicular thyroid carcinoma: a case report. Tumori. 2016;102 Suppl. 2.
- Baião JM, Guimarães A, Moreira N, Correia JG, Rosenvinge CU, Gonçalves D, et al. Acute paraparesis as presentation of an occult follicular thyroid carcinoma: a case report. Int J Surg Case Rep. 2017;41:498–501.
- Akgedik R, Karakahya M, Akgedik S, Gunay S, Kurt AB. Pathological rib fracture as the first and only sign of occult follicular thyroid carcinoma: a rare case report. TURK GOGUS KALP DAMAR CERRAHISI, Derg-Turk. J Thorac Cardiovasc Surg. 2017;25:298–300.
- 22. Karimifar M. A case of functional metastatic follicular thyroid carcinoma that presented with hip fracture and hypercalcemia. Adv Biomed Res. 2018;7:92.
- 23. Liu Y, Liu X, Chen X, Zhou L, Gao X, Yu H. Follicular thyroid carcinoma presenting with multiple skull metastases on CT and MRI: a case report and literature review. Radiol Case Rep. 2021;16:3260–5.
- 24. Omar B, Yassir H, Youssef O, Sami R, Larbi AR, Mohamed R, et al. A rare case of follicular thyroid carcinoma metastasis to the sacral region: a case report with literature review. Int J Surg Case Rep. 2022;94:107001.
- 25. Yang CM. Metastasis of follicular thyroid carcinoma to Skull Base: a Case Report. Cureus. 2022;14:e28571.
- Chen Y-K, Chen Y-C, Lin W-X, Zheng J-H, Liu Y-Y, Zou J, et al. Follicular carcinoma of the thyroid with a single metastatic lesion in the lumbar spine: a case report. World J Clin Cases. 2022;10:9493–501.

- Fataftah J, Tayyem R, Al-Dwairy S, Al Manasra AR, Alawneh K, Al-Omari M. Knee Pain and Limping as presenting symptoms of metastatic thyroid Cancer. Am J Case Rep. 2022;23:e938510.
- Greco T, Fulchignoni C, Cianni L, Maccauro G, Perisano C. Surgical management of tibial metastases: a systematic review. Acta Bio-Medica Atenei Parm. 2022;92:e2021552.
- 29. Perisano C, Greco T, Fulchignoni C, Maccauro G. The IlluminOss® System: a solution in elderly patients with upper limbs bone metastases. Eur Rev Med Pharmacol Sci. 2022;26(1 Suppl):119–26.
- Wallner LP, Banerjee M, Reyes-Gastelum D, Hamilton AS, Ward KC, Lubitz C, et al. Multilevel factors associated with more intensive use of radioactive iodine for low-risk thyroid cancer. J Clin Endocrinol Metab. 2021;106:e2402–12.
- 31. Yang W, Cho W, Das S, Conboy P. Follicular thyroid carcinoma presenting with pathological fracture of the humerus at initial diagnosis. J Surg Case Rep. 2017;2017:rjx002.

Publisher's Note

Springer Nature remains neutral with regard to jurisdictional claims in published maps and institutional affiliations.